

Elbow

Case Discussion

Utku KANDEMIR, MD

Professor

Dept of Orthopaedic Surgery
University of California, San Francisco



Case #2

41 yo fall from 3 stories



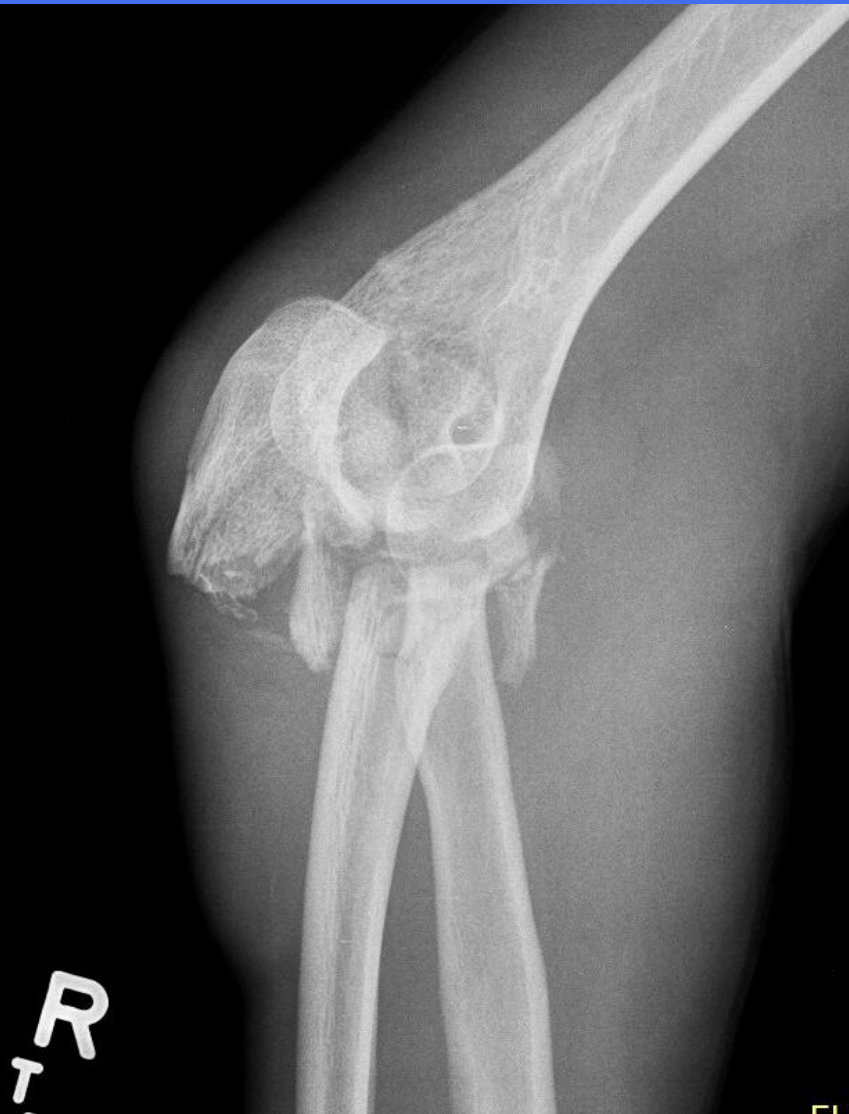

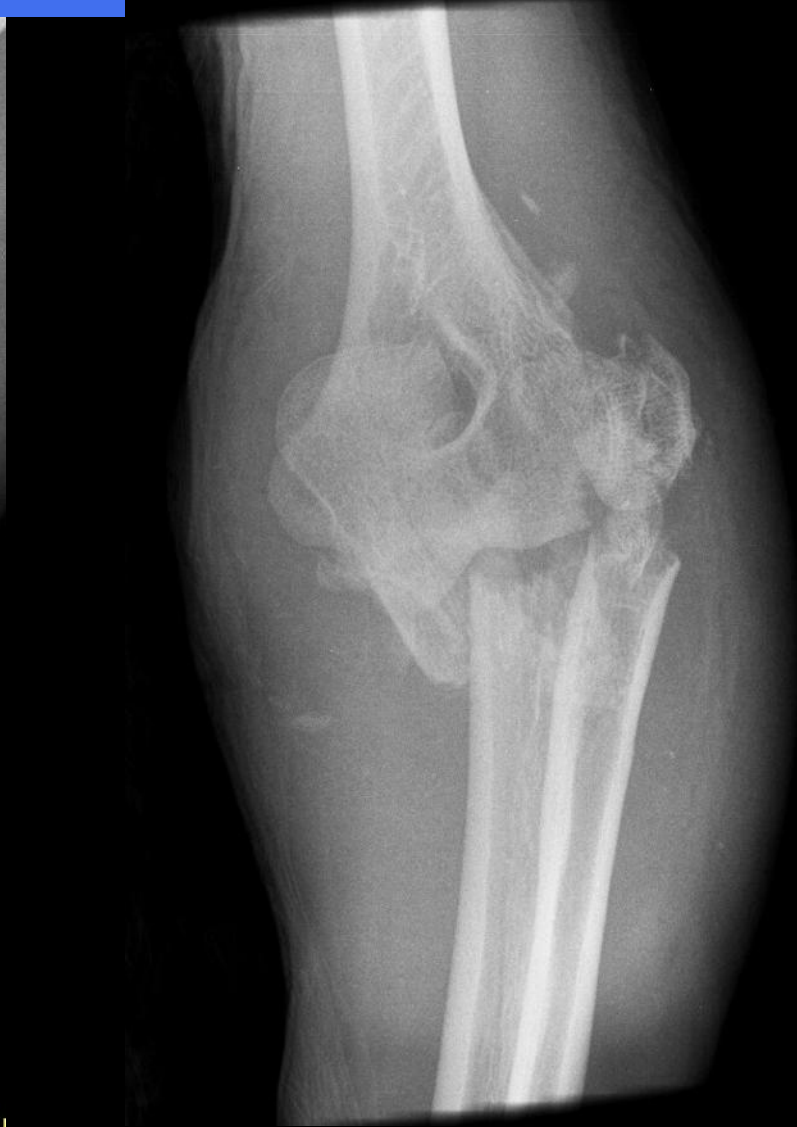

41 yo



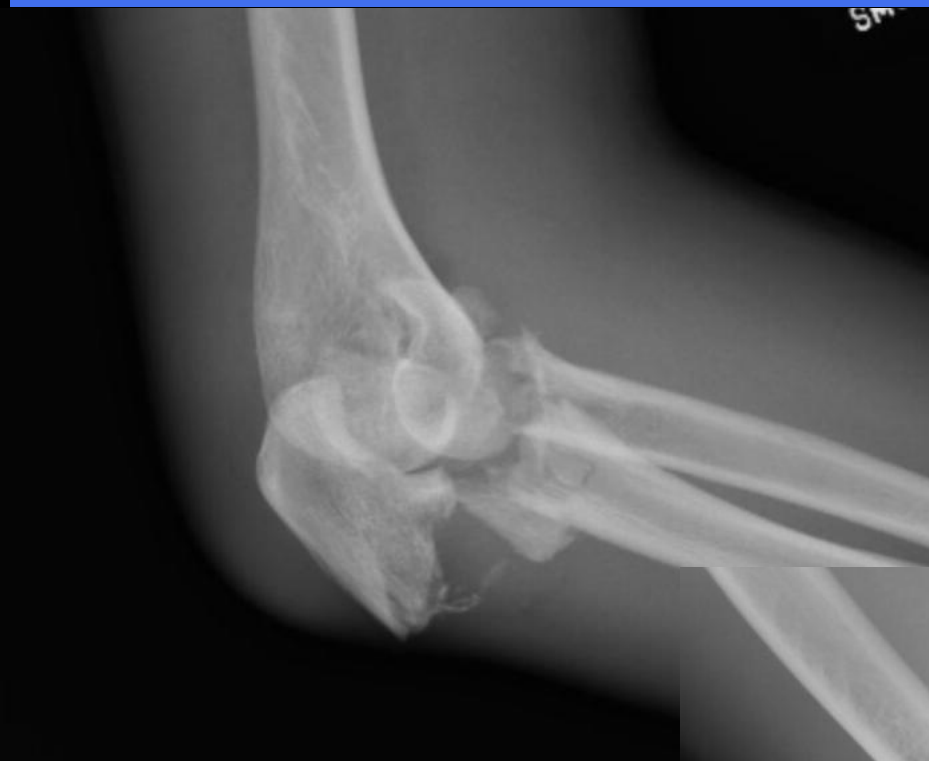

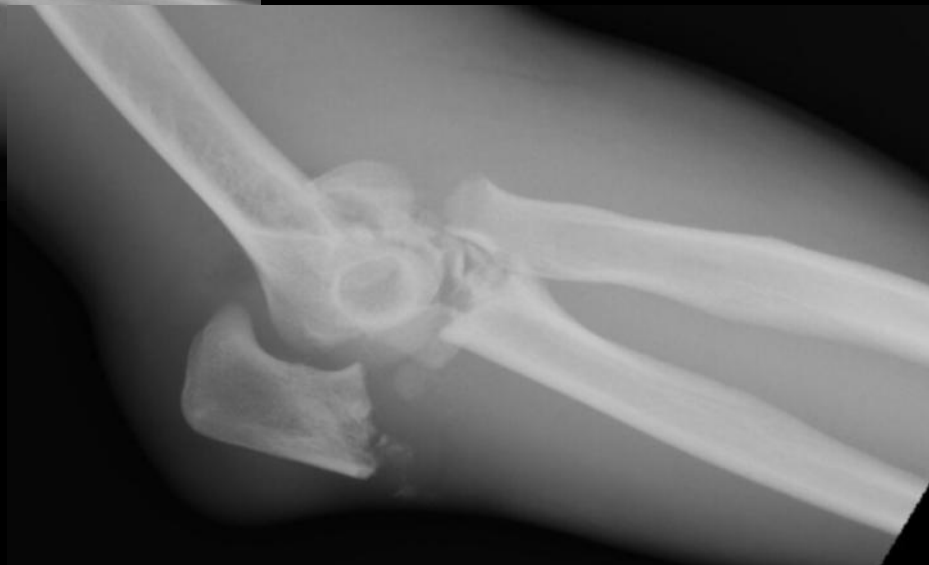

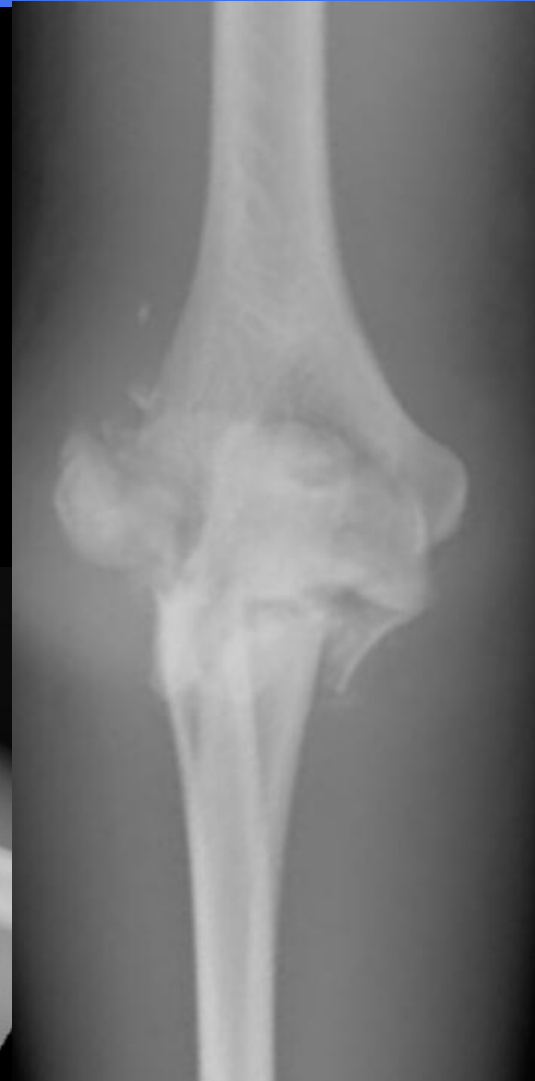

41 yo

KANDEMIIR
ELBOW FRACTURE

5

29

50



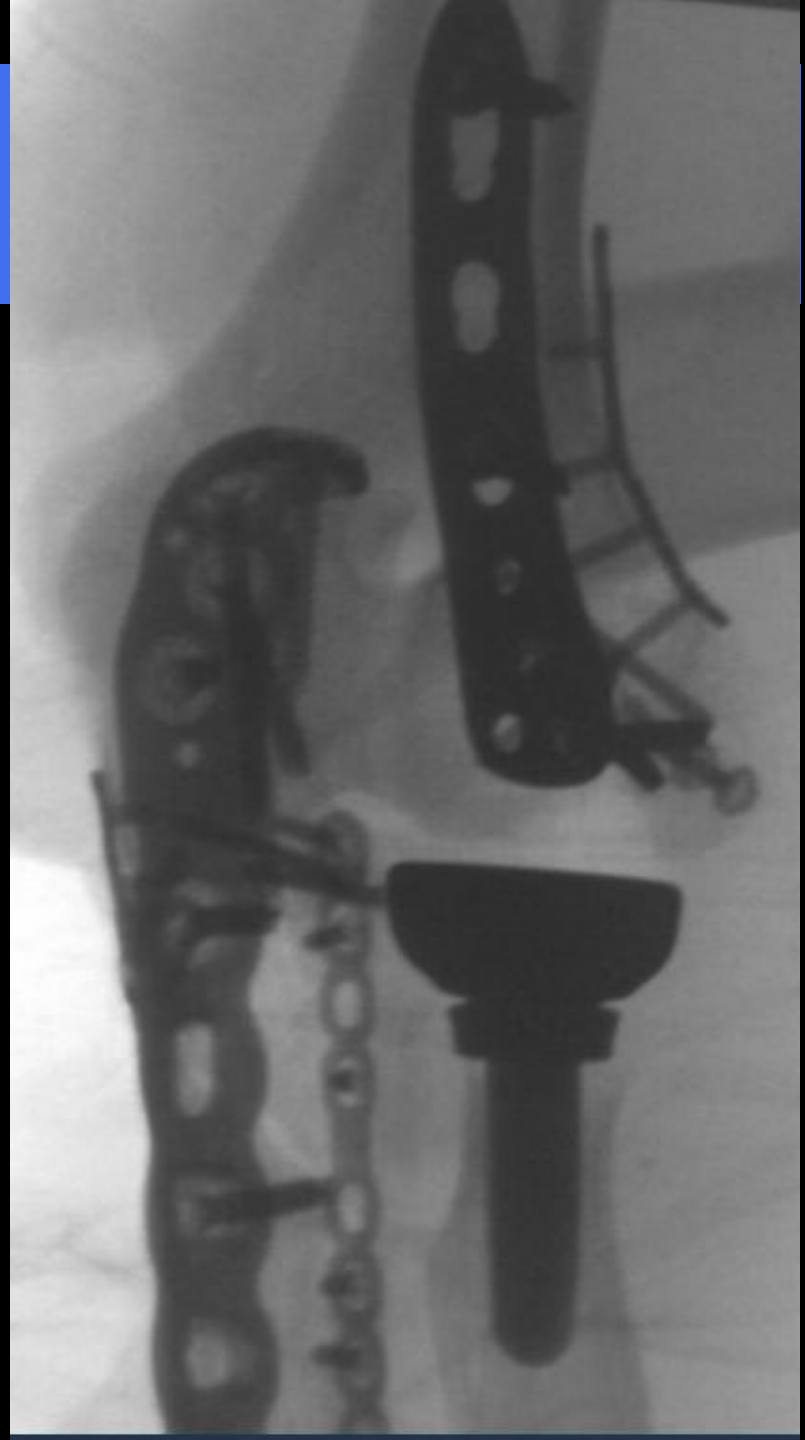

41 yo



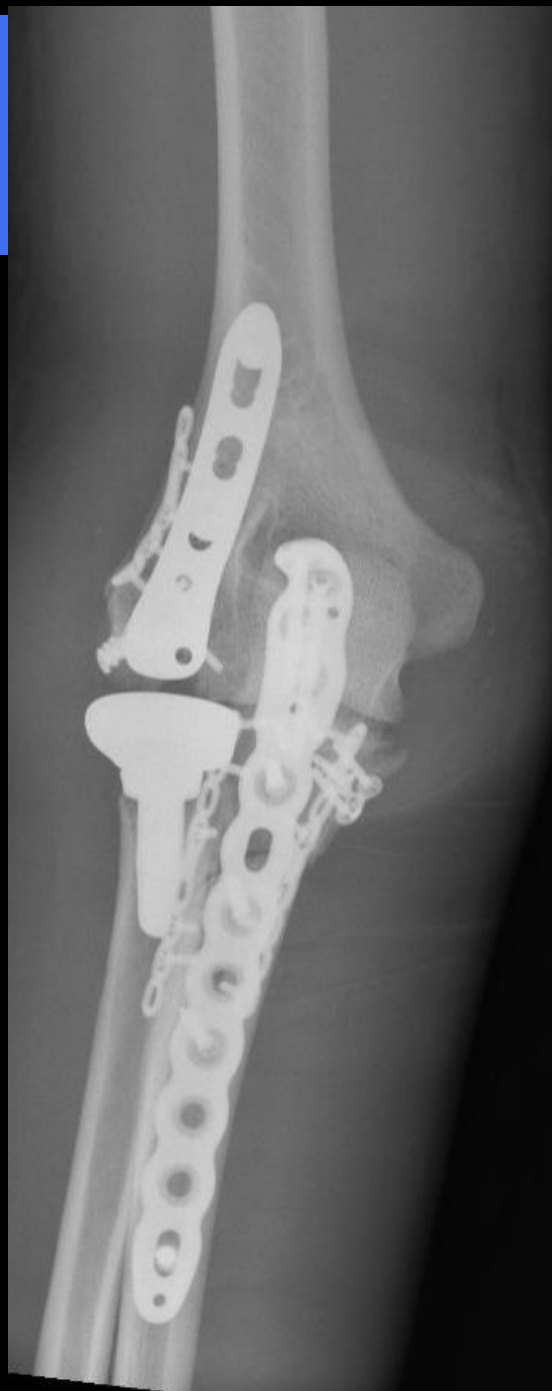

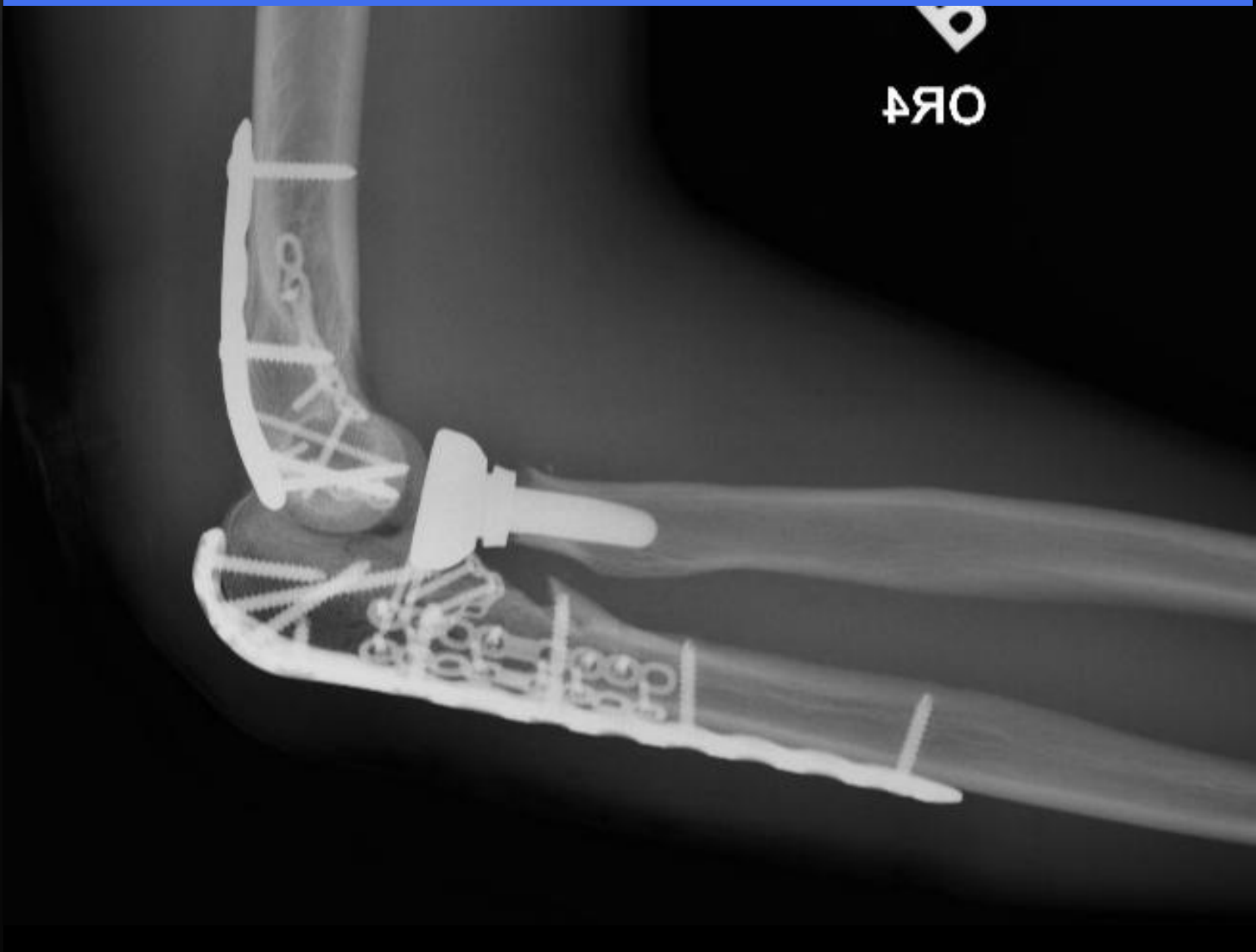

Case #4

68 yo

- GLF
- Fell onto R elbow
- Prior ORIF DRFx (8 yrs)



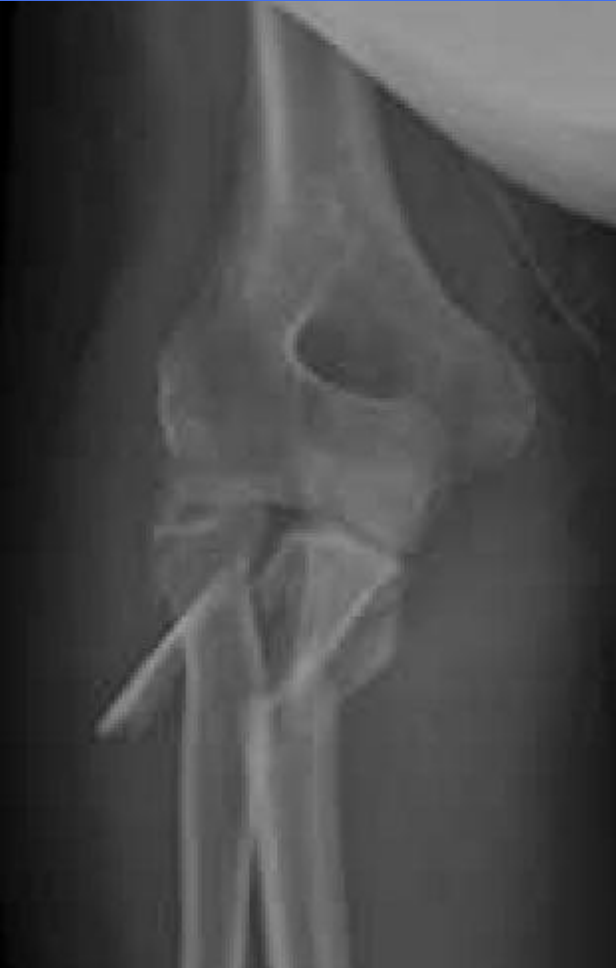

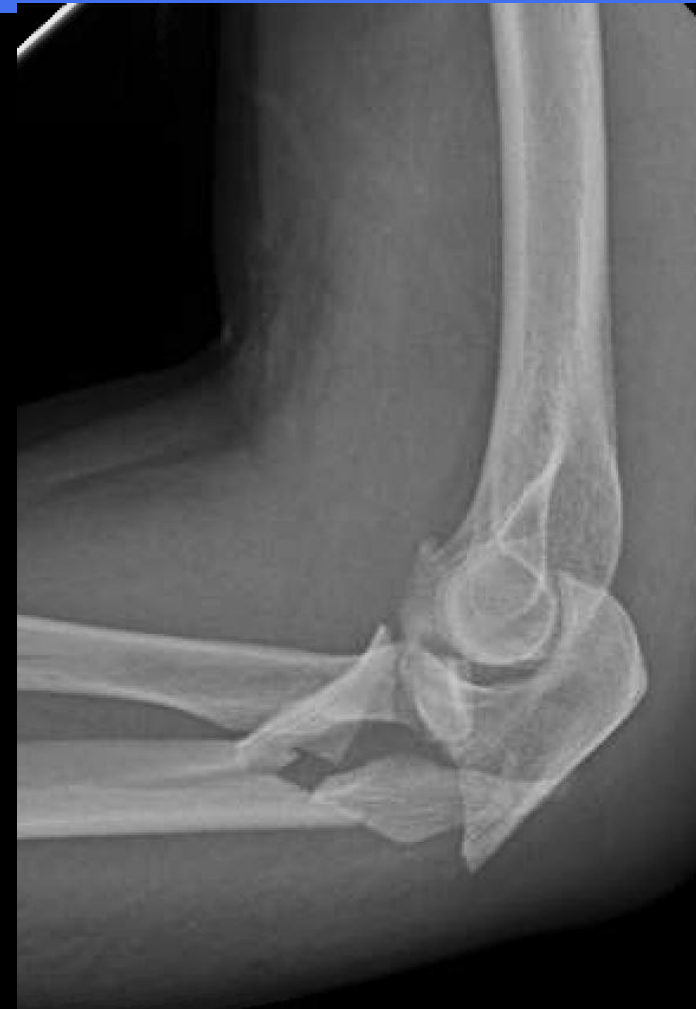

68 yo

□ Diagnosis?



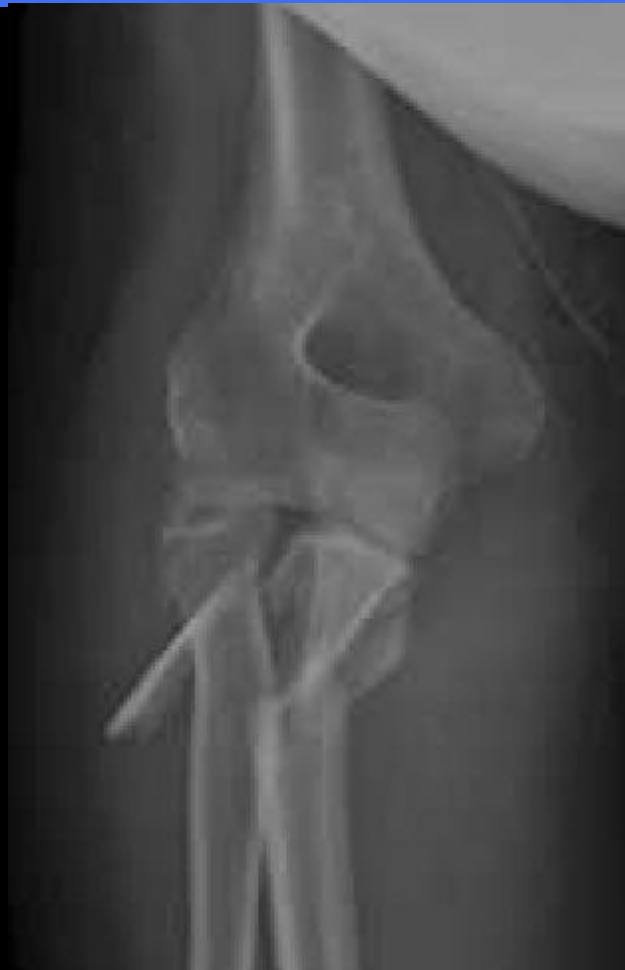

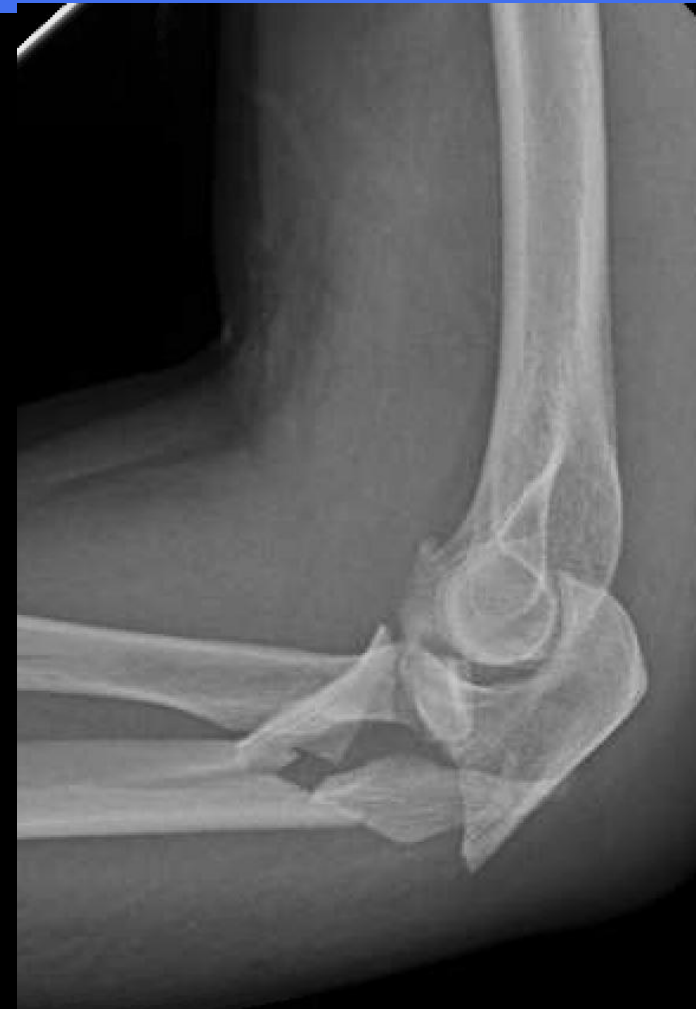

68 yo



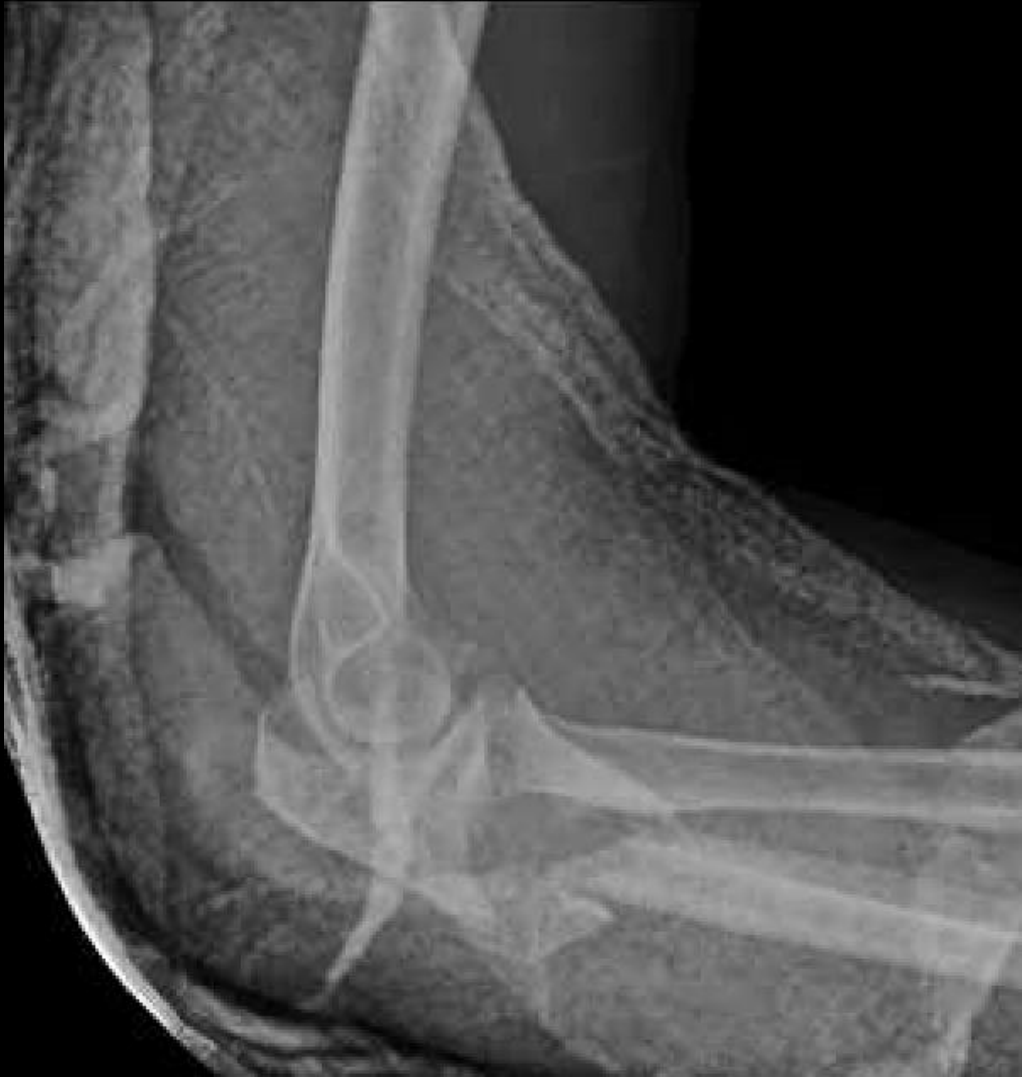

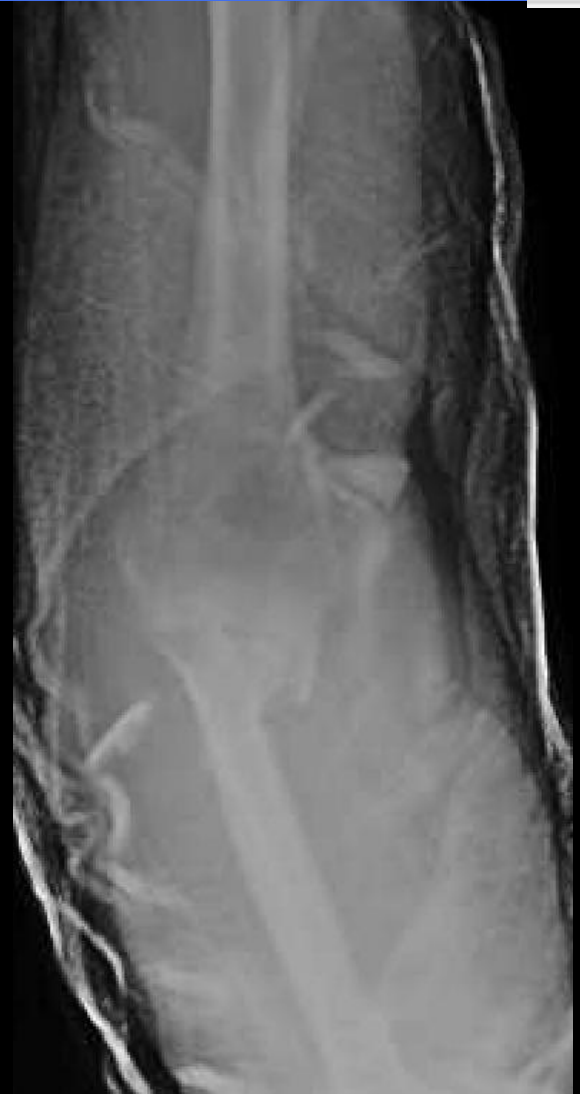

68 yo



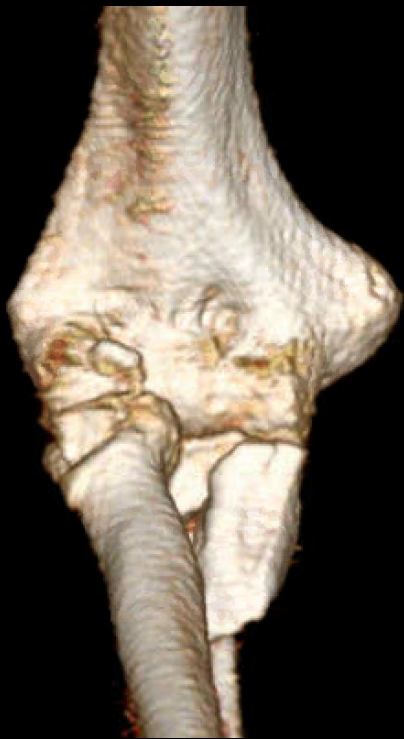

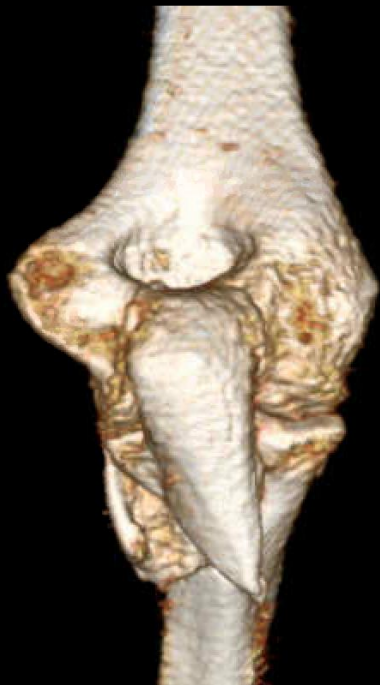

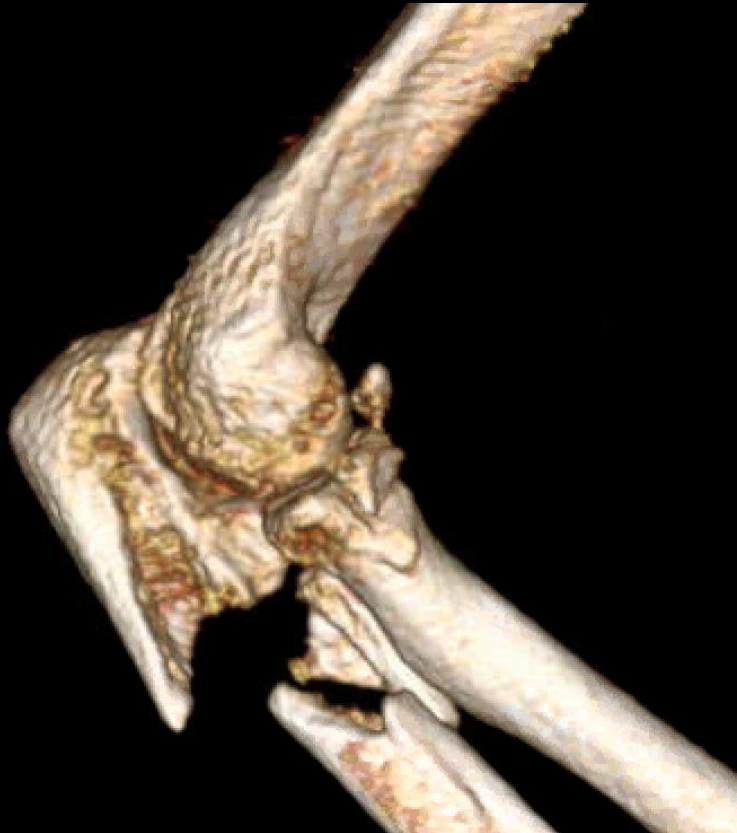

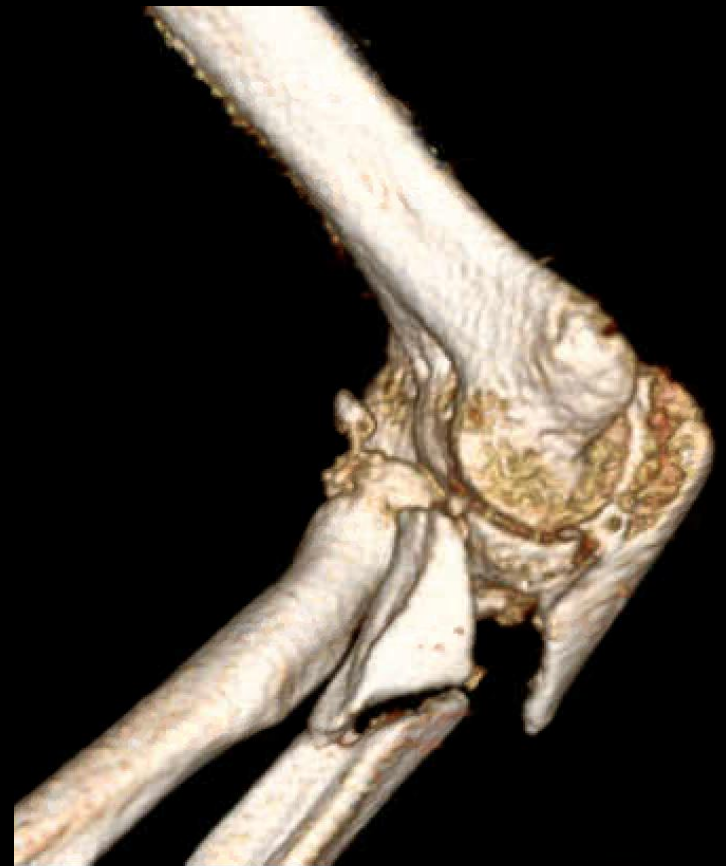

68 yo



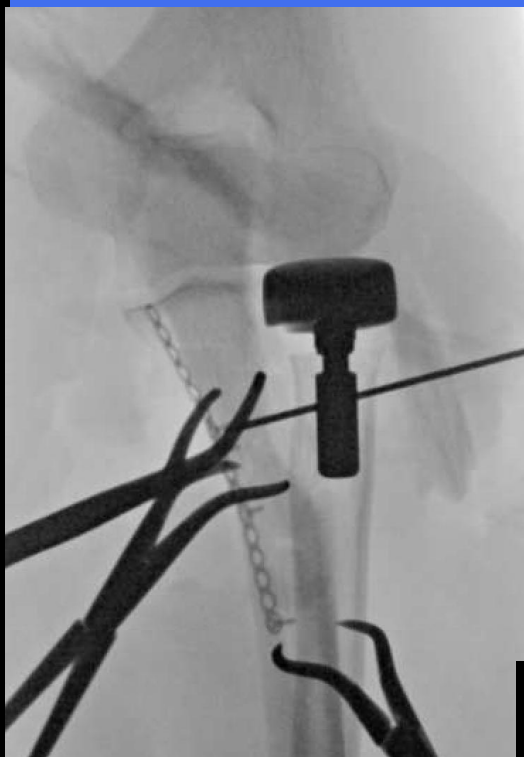

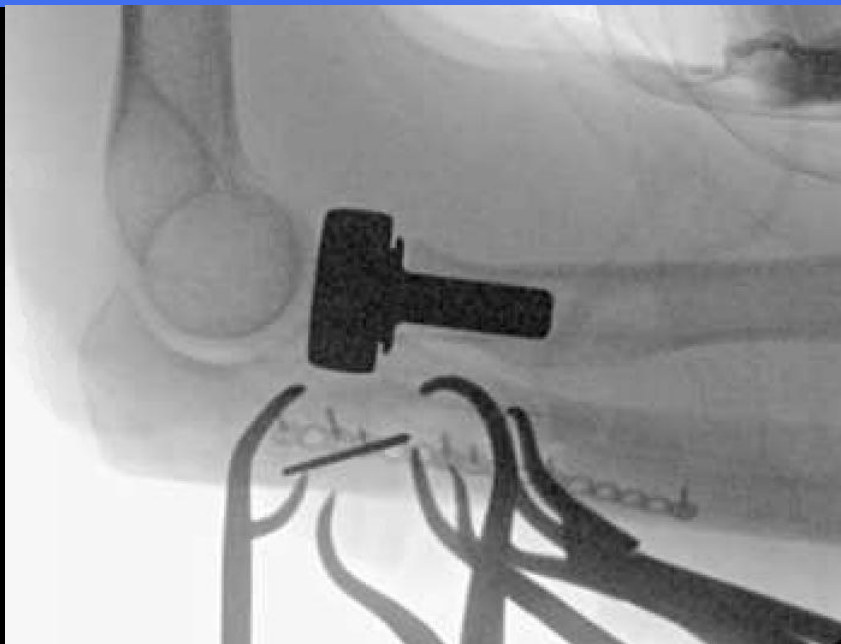

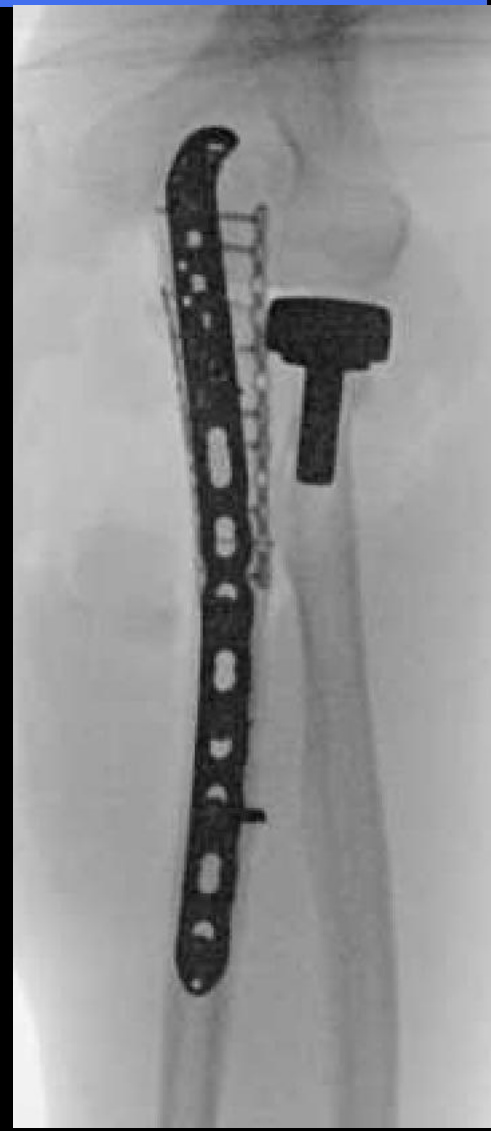

68 yo

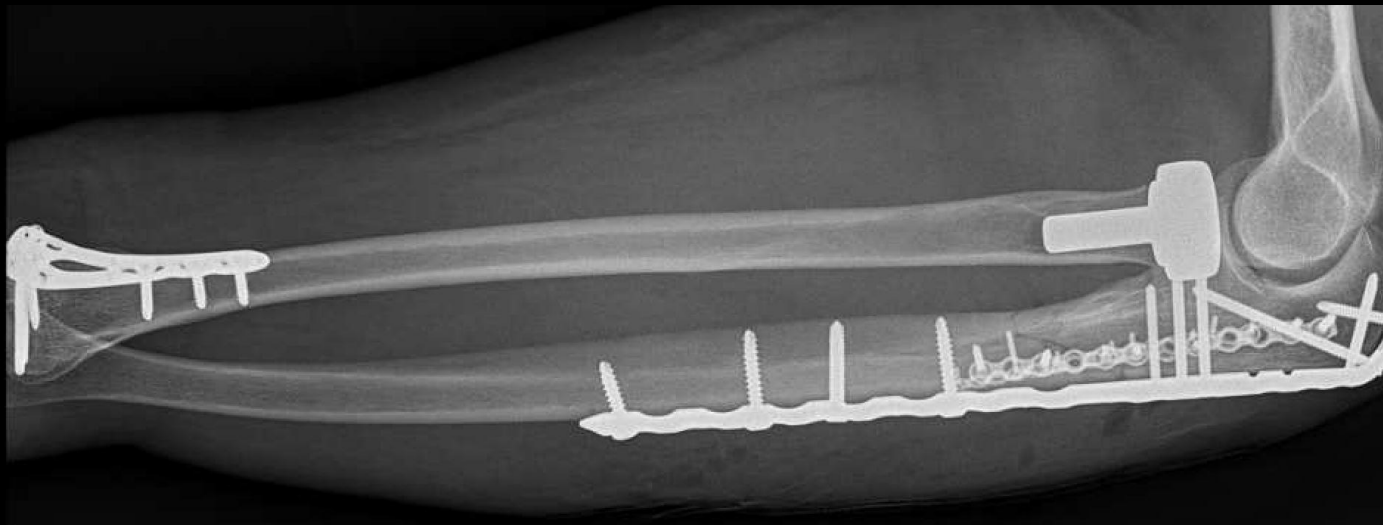

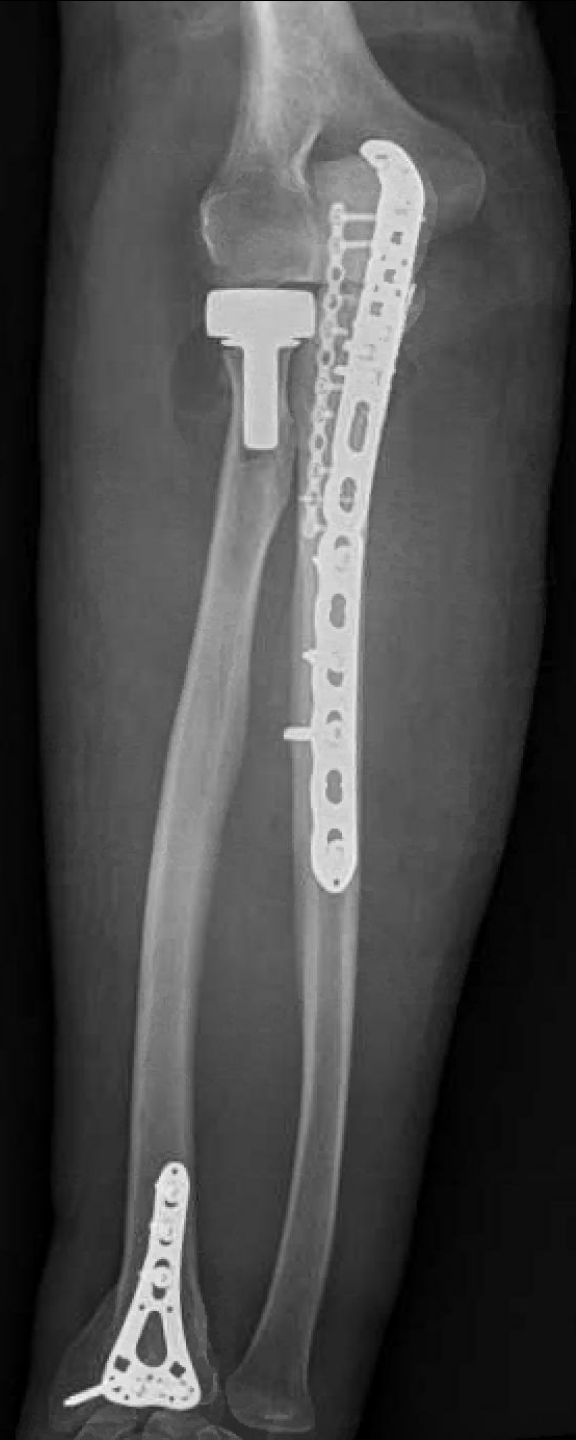

Case

65F s/p fall with left elbow pain



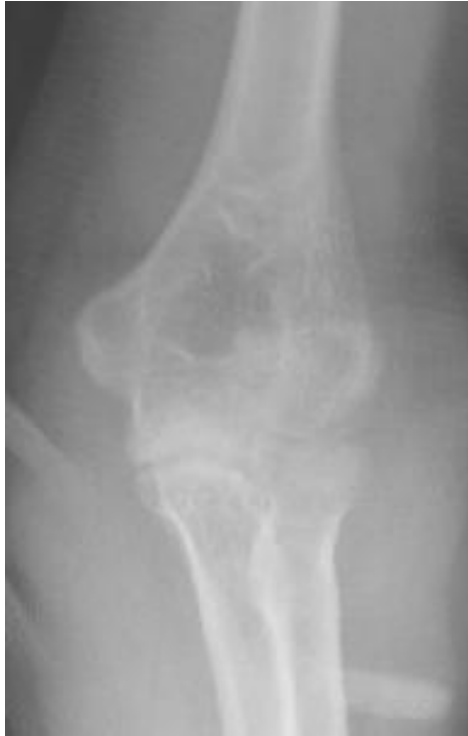

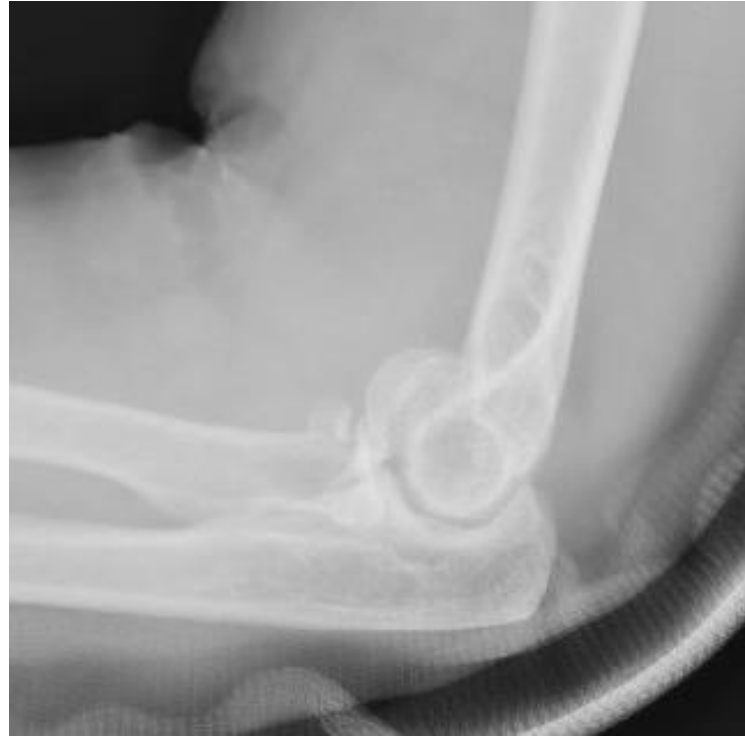

CT scan



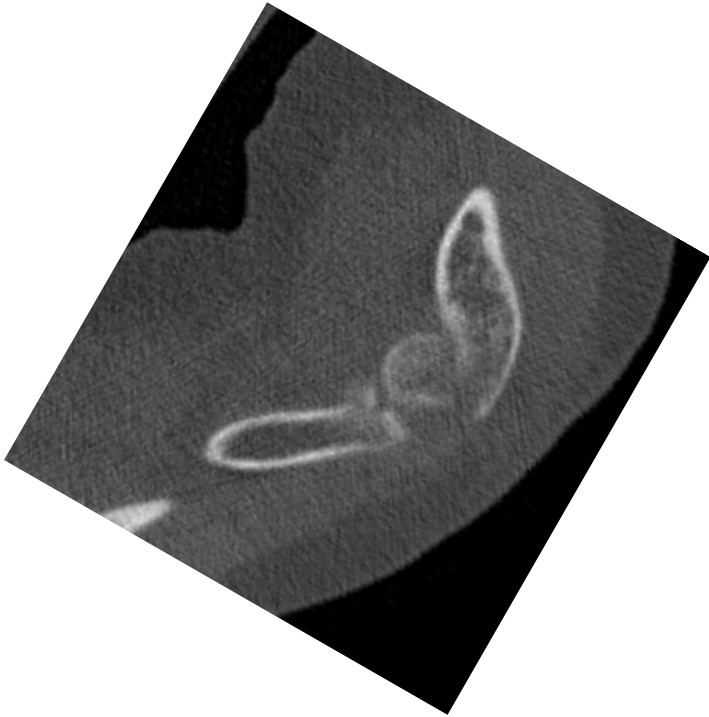

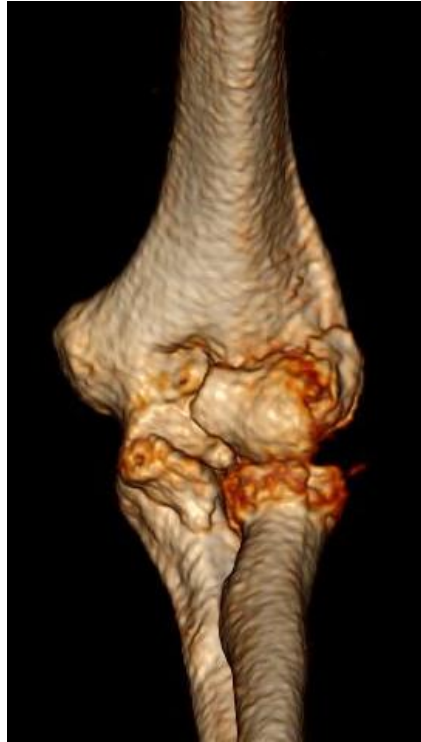

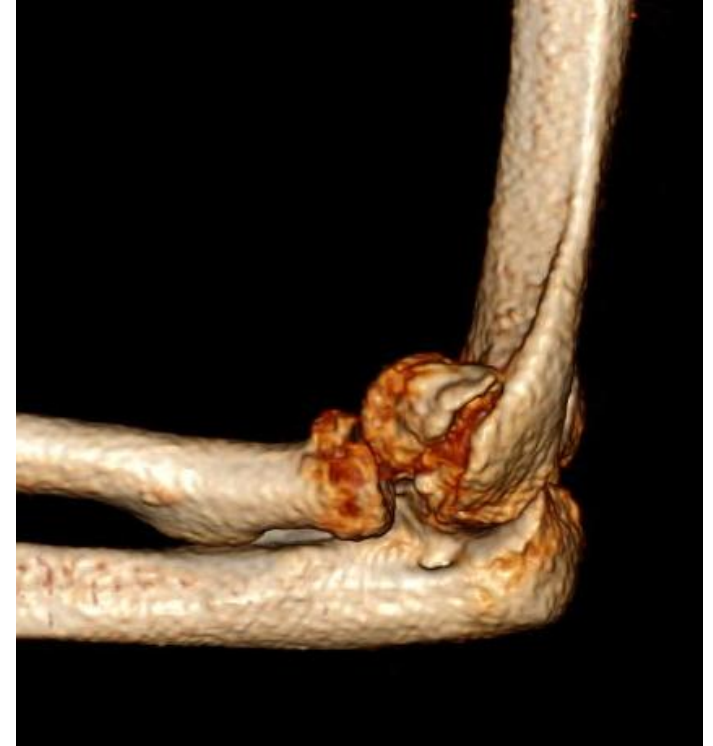

Fluoros

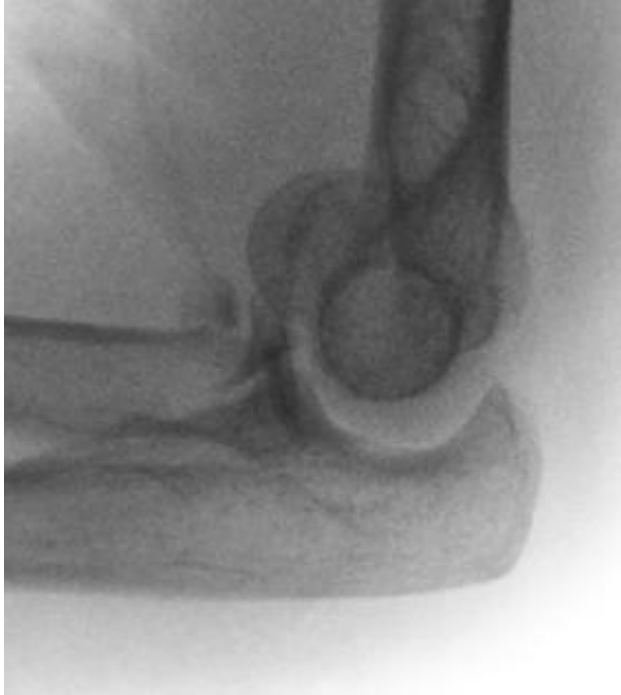

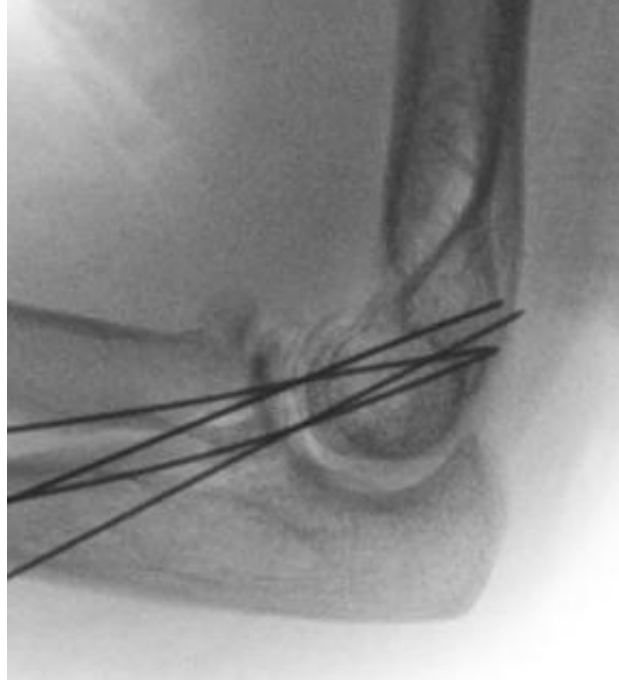

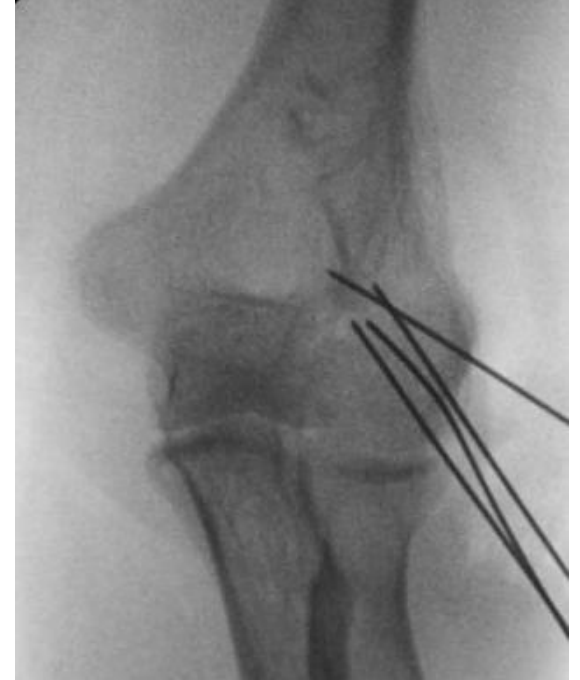

Fluoros



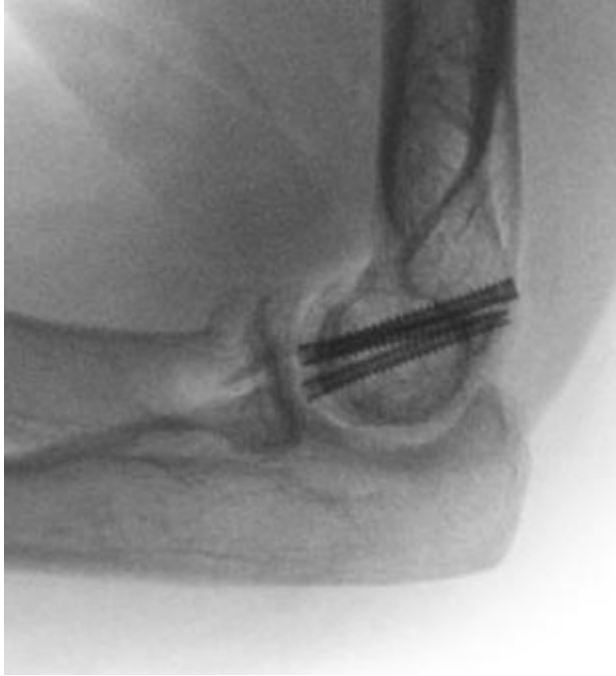

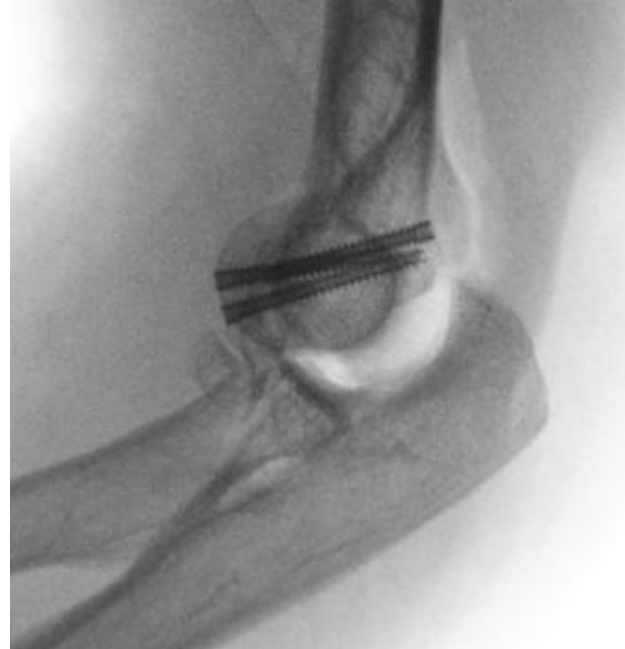

Now what.....?

Fixed remaining fractures

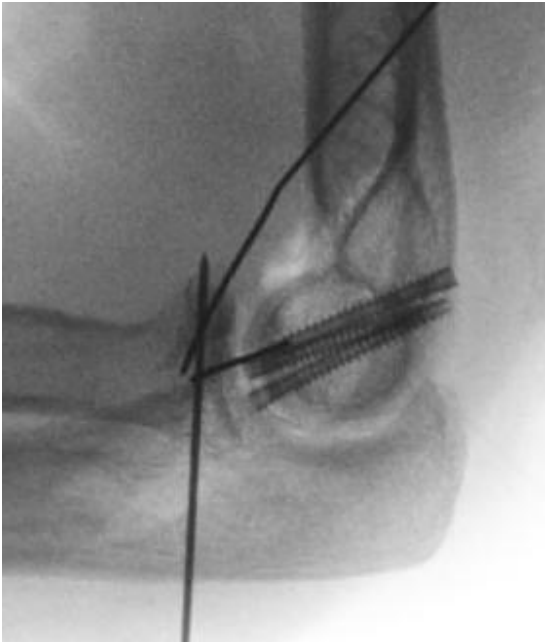

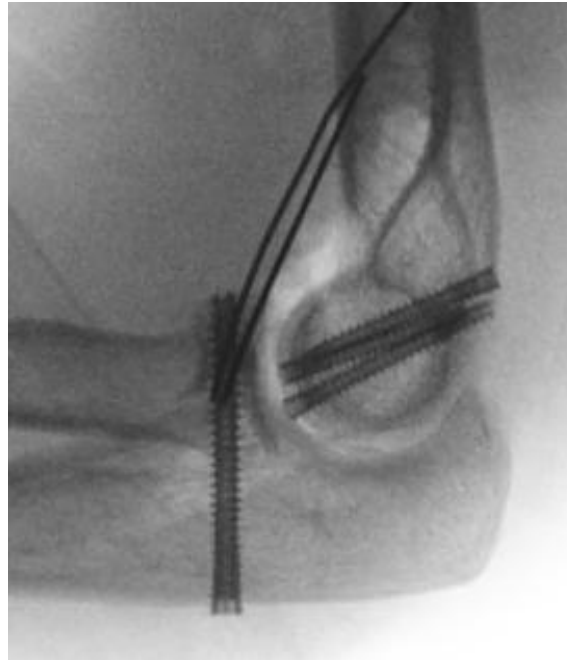

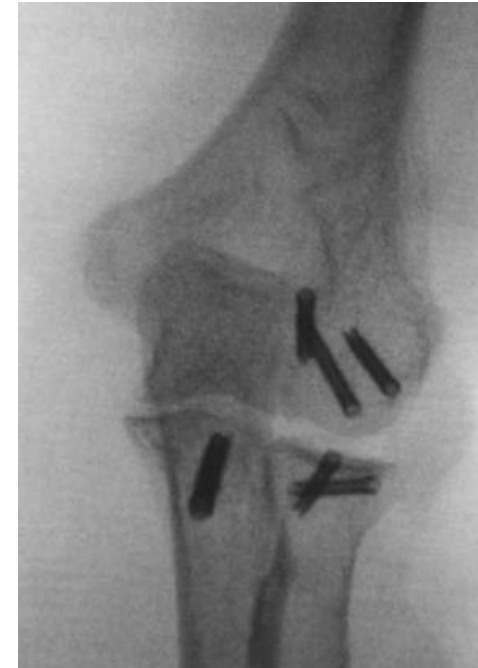

Repeat stress before LUCL repair

Better...



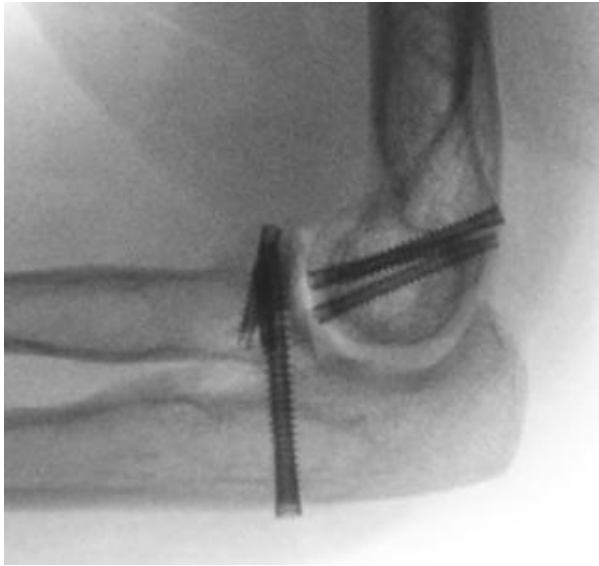

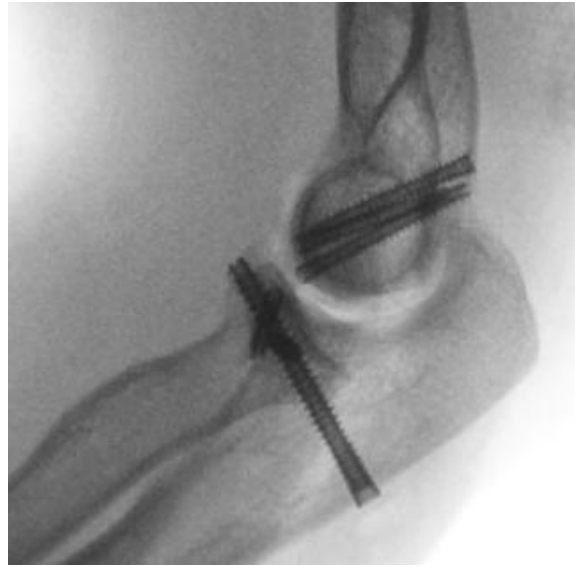

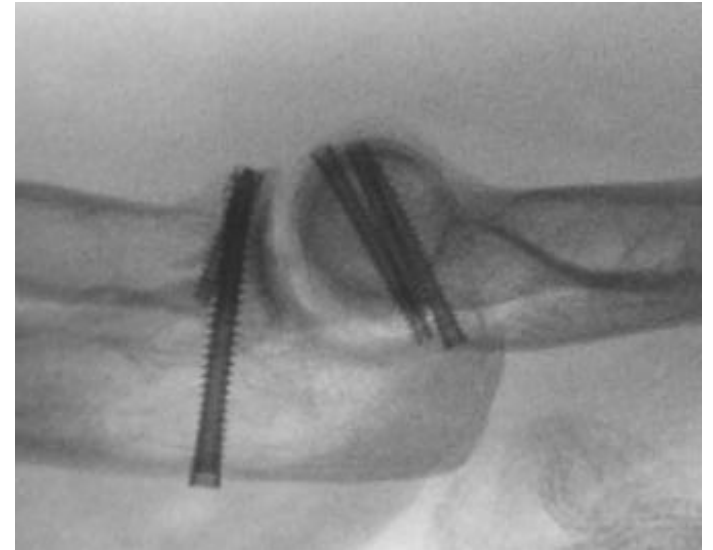

LUCL imbrication



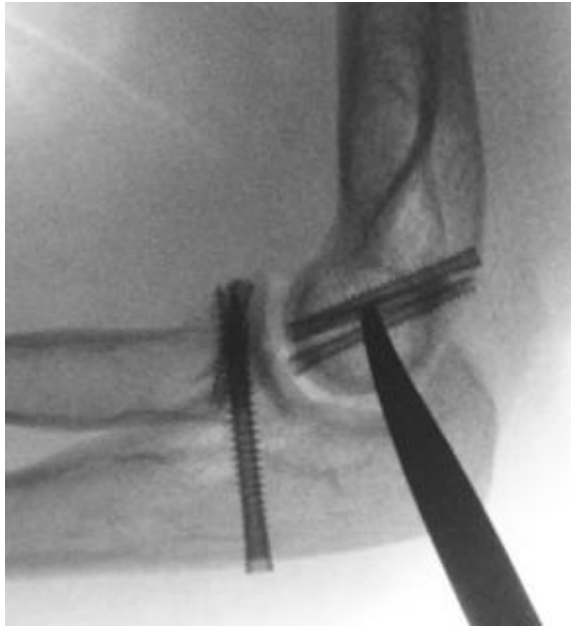

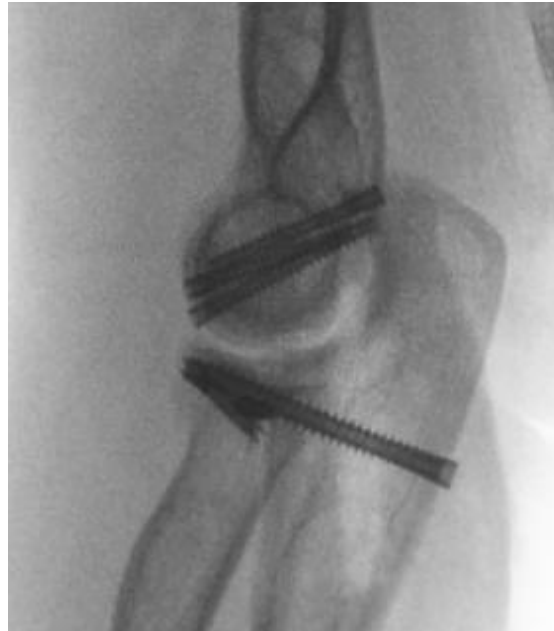

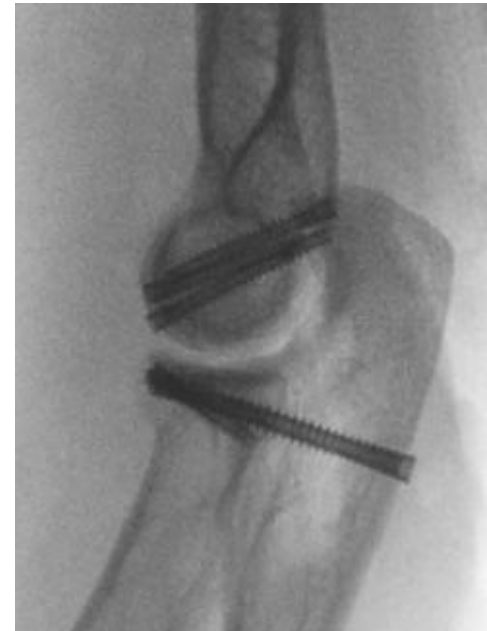

3 months postop

- No pain
- Elbow ROM
 - 25-130 ext-flex
 - full sup/pro

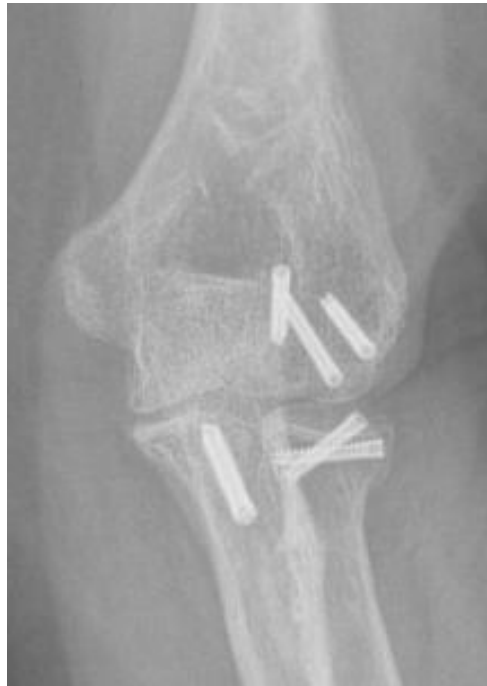

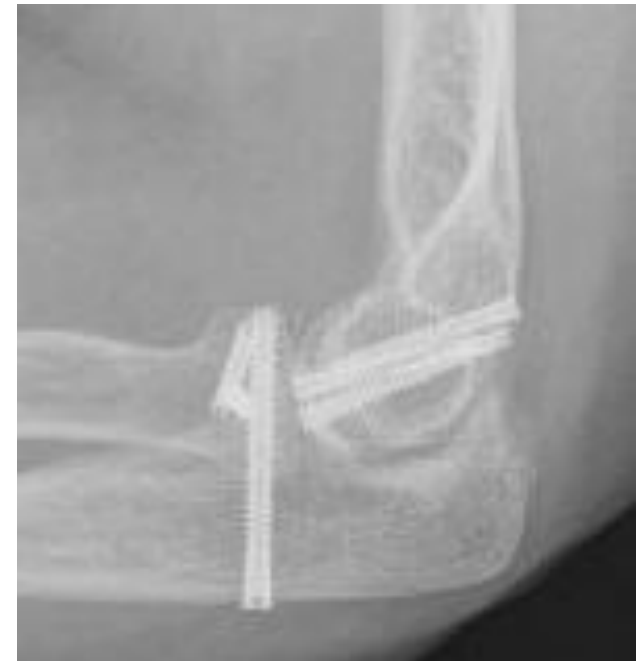

case

27M RHD s/p 7ft fall with left elbow pain



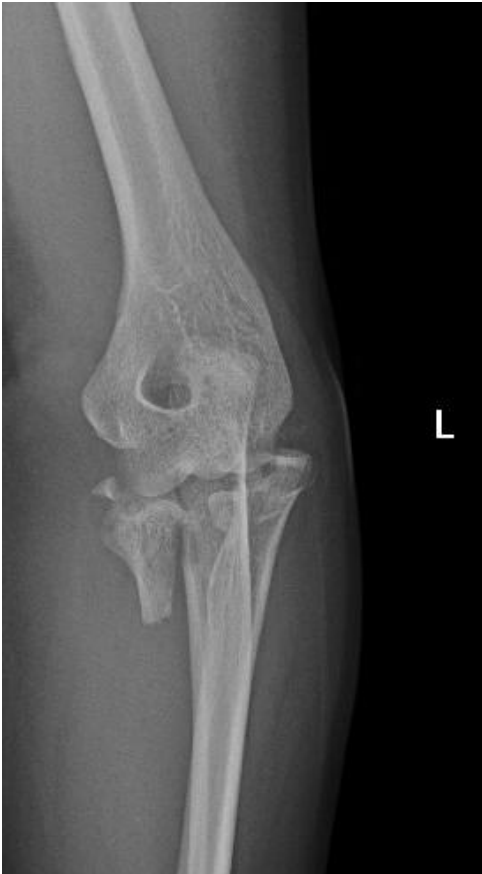

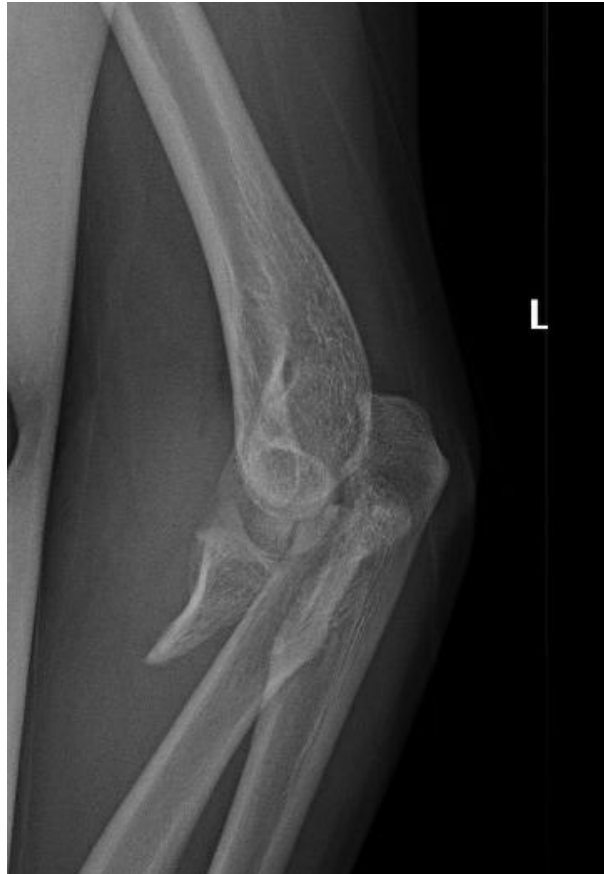

CT scan



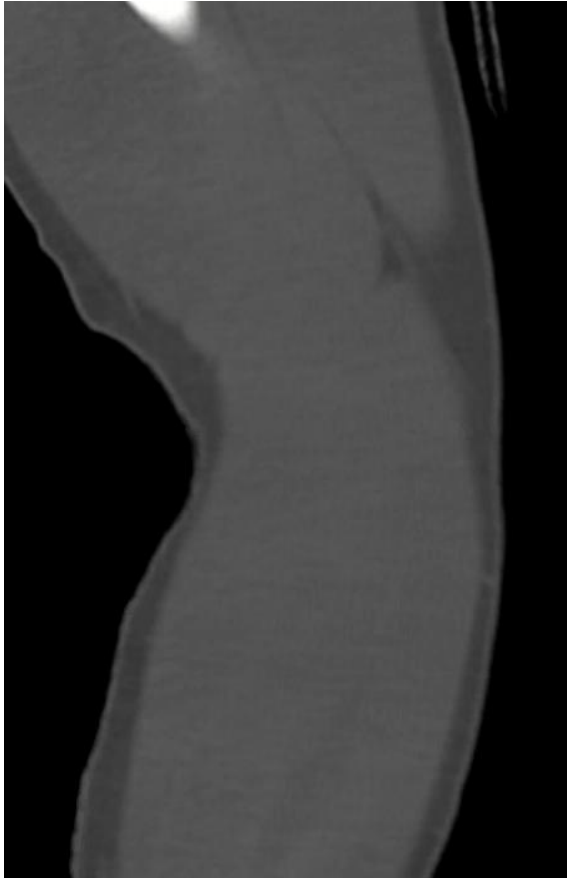

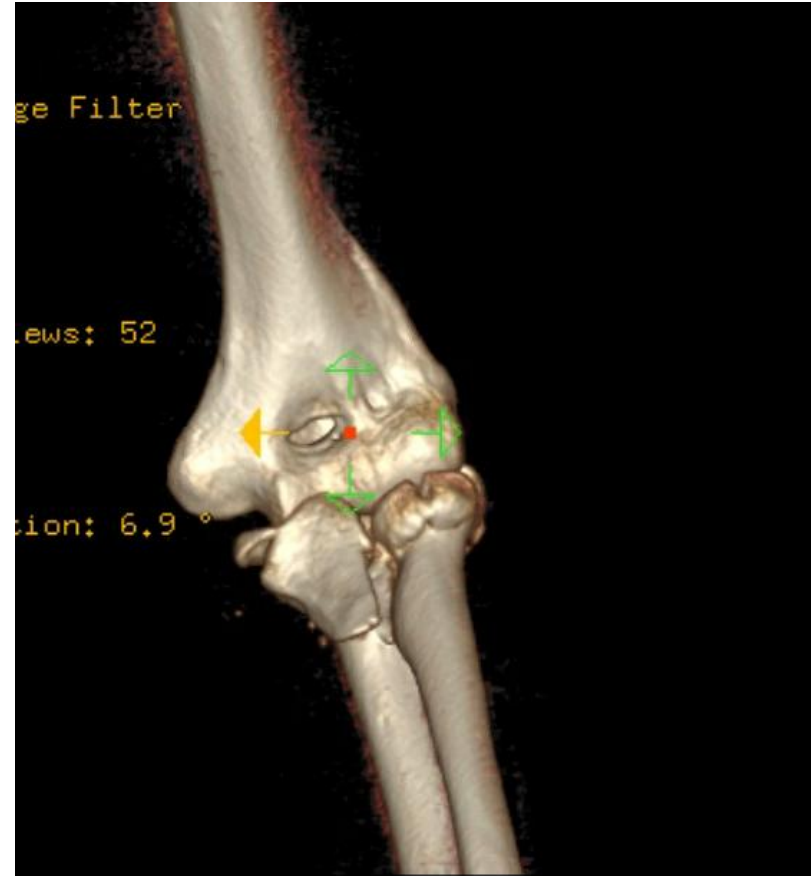

Plan?

- Approach
- Order
- Radial head
 - ORIF vs Arthroplasty
- Coronoid

Intraop Fluoro



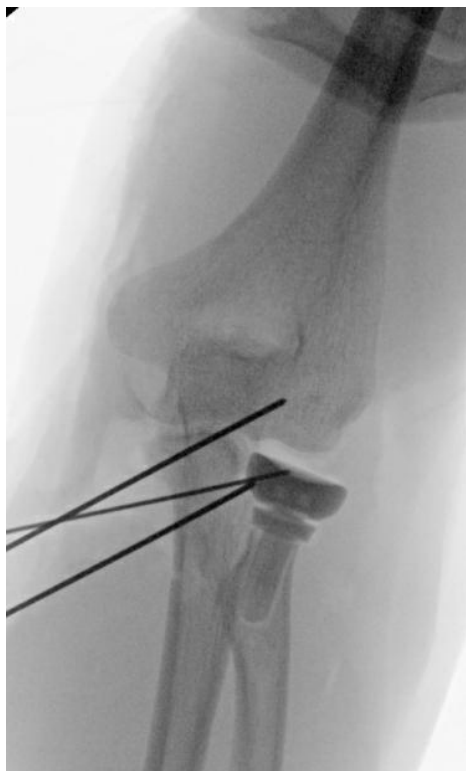

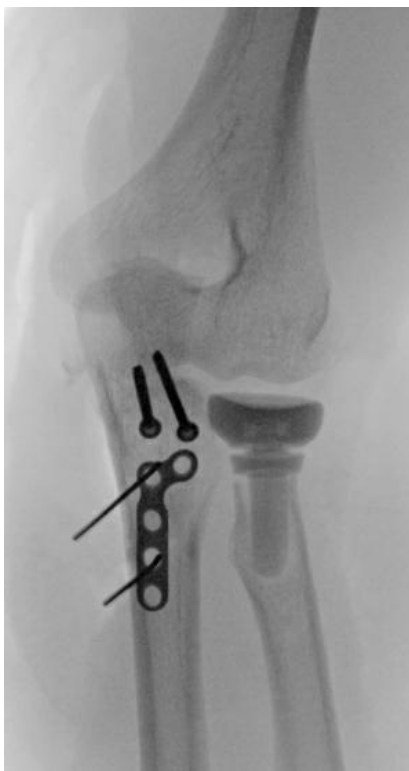

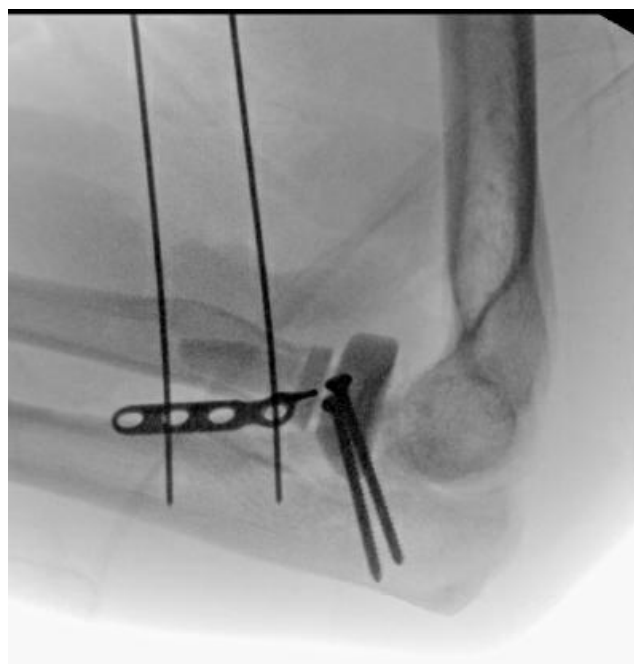

Final X-rays



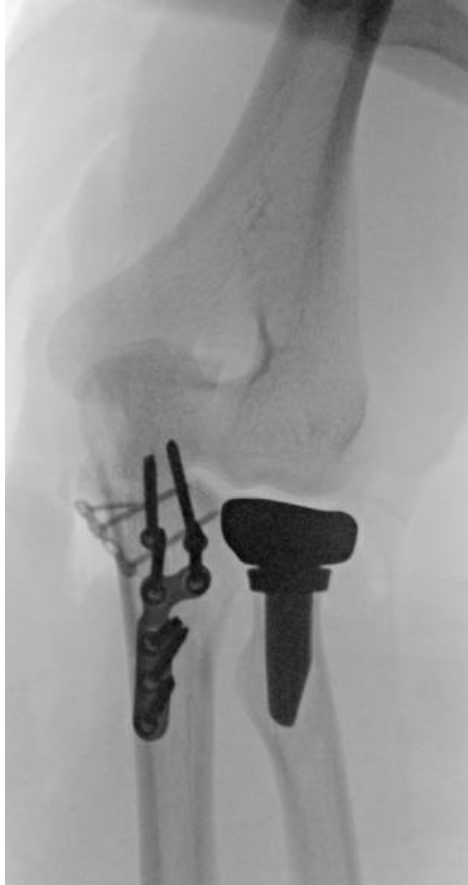

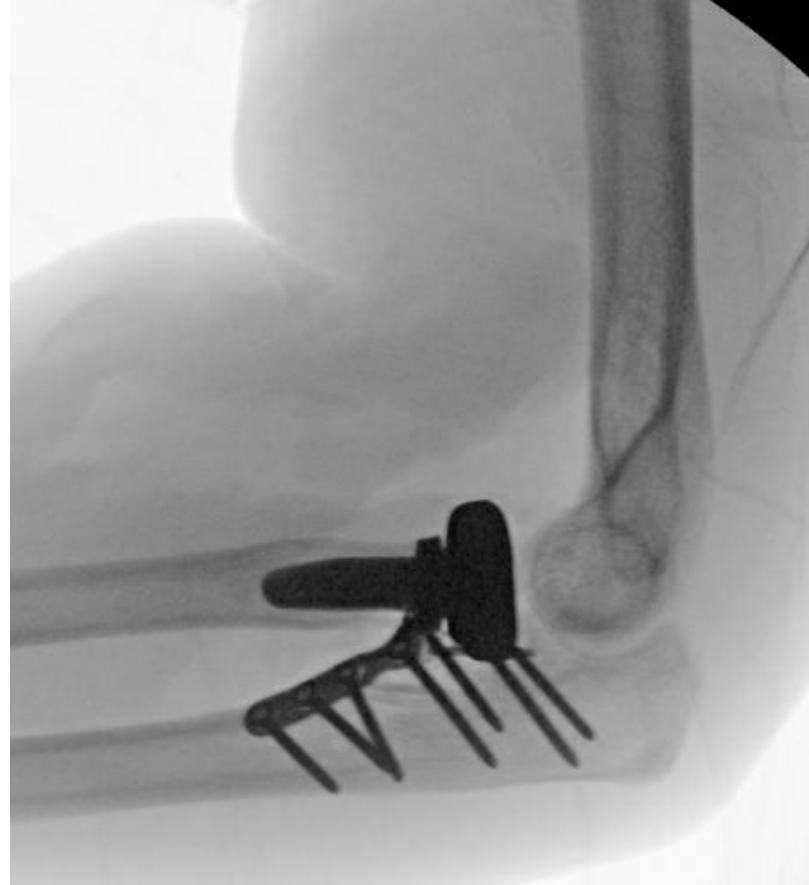

THANK YOU



Utku.Kandemir@ucsf.edu

