

Clavicle cases

Dr. Niloofar Dehghan

62 M, fall off motorcycle

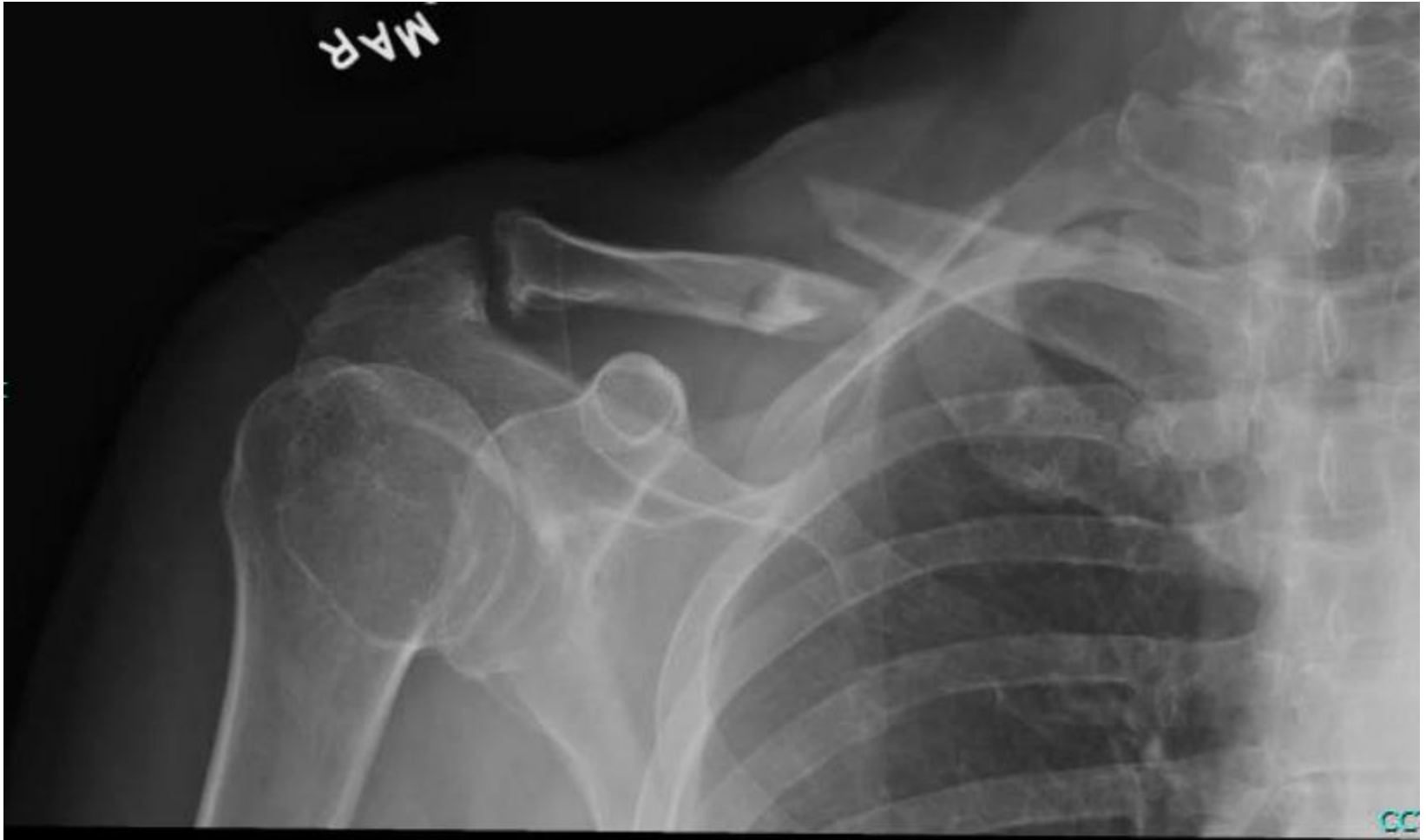

2 years later



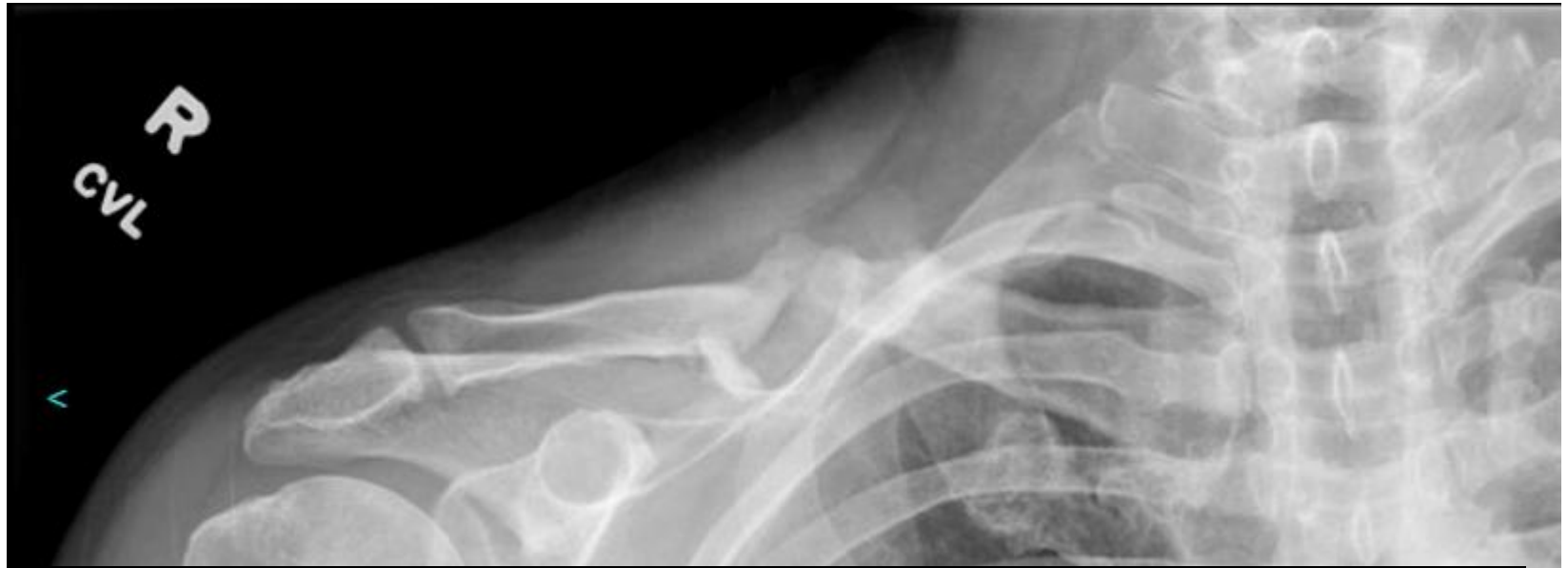

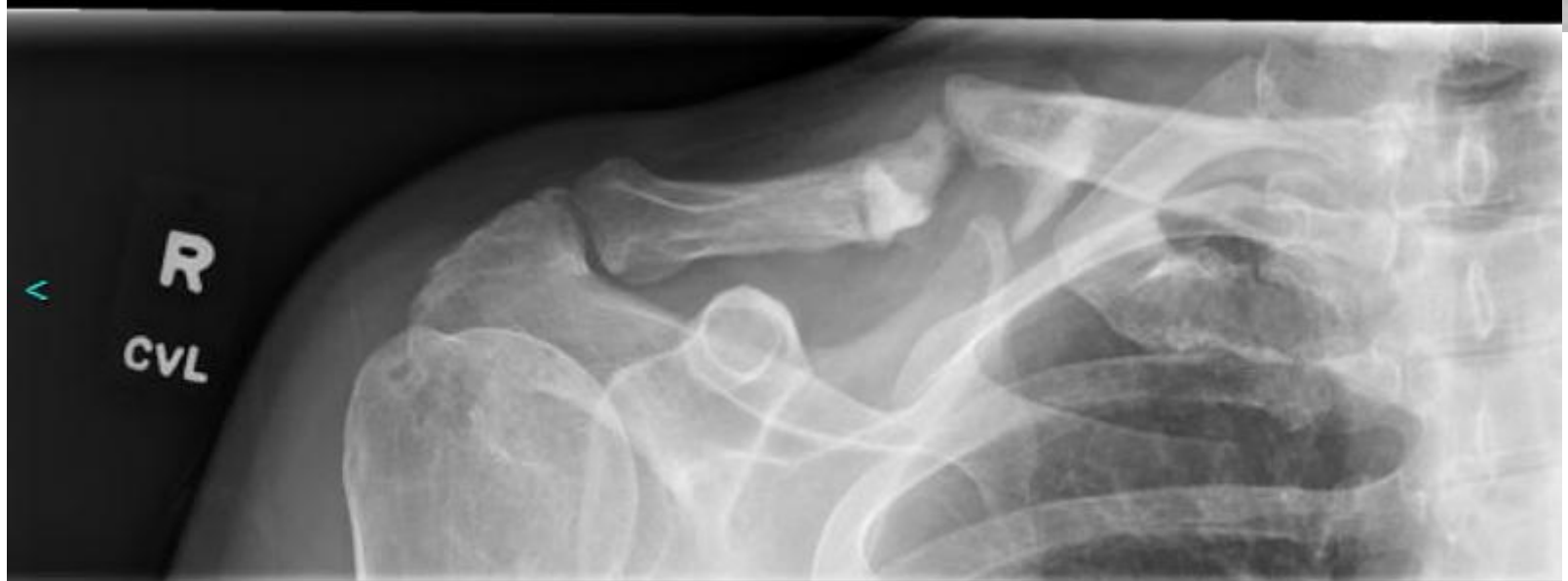

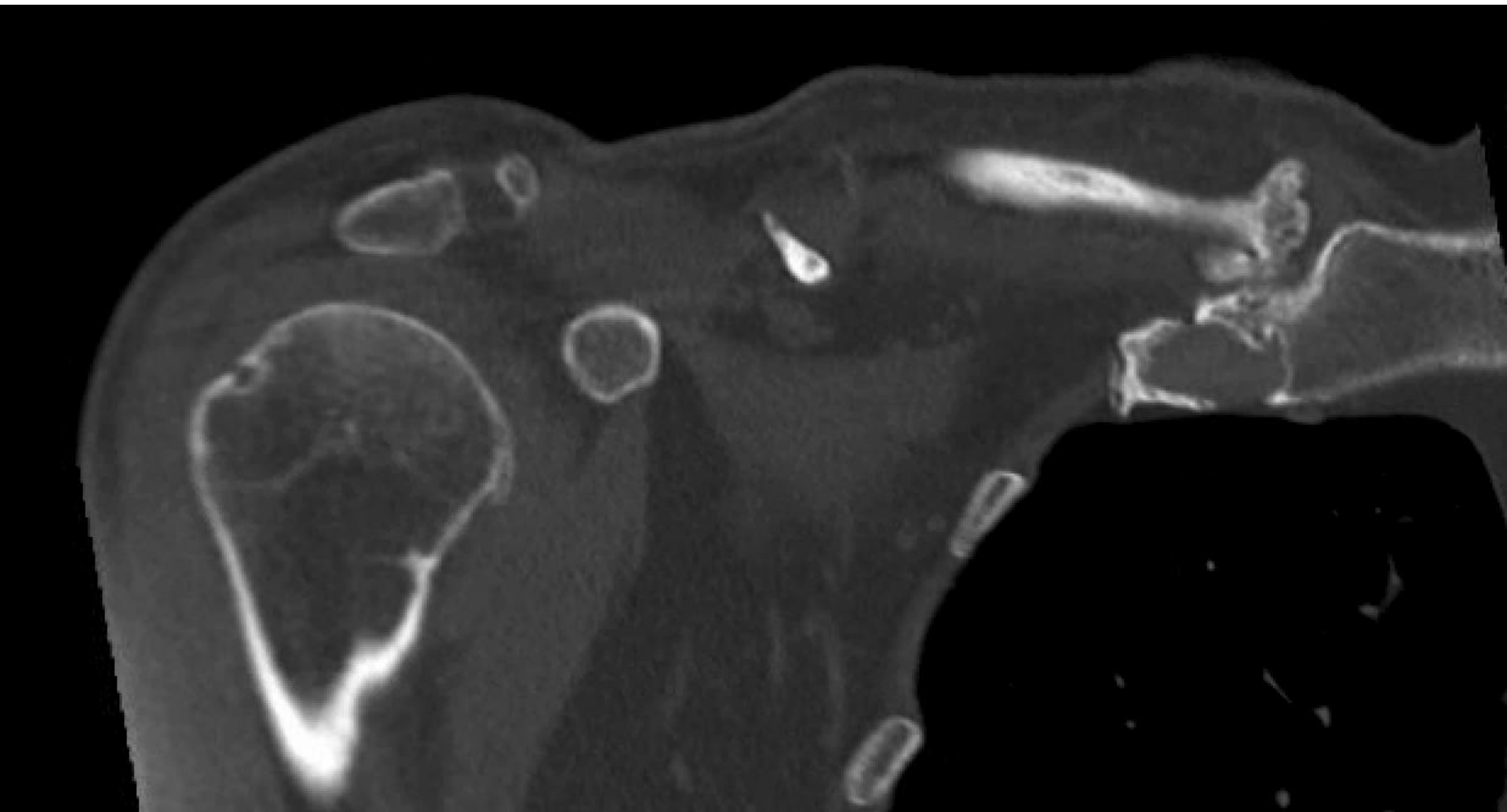

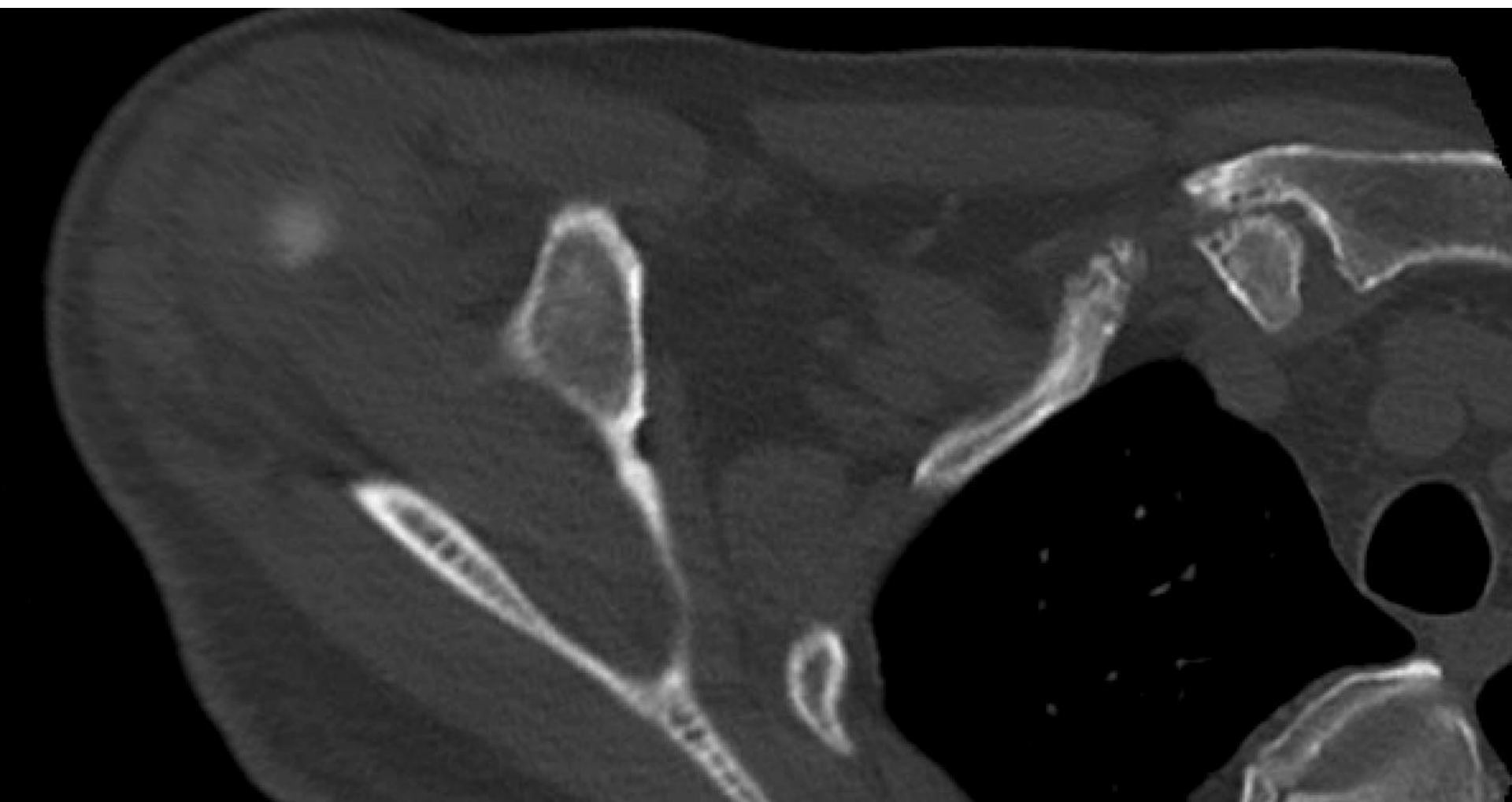

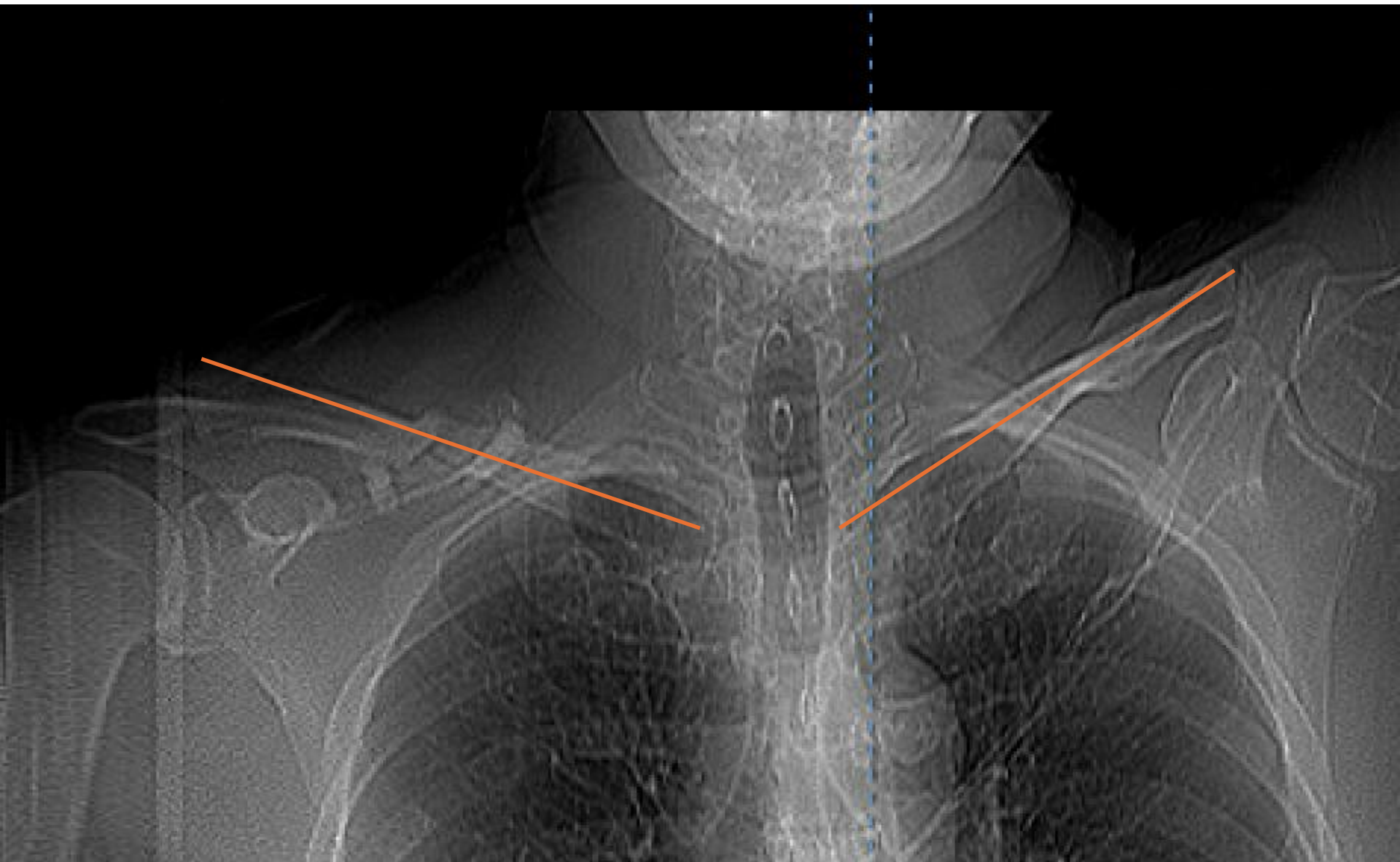

PRE OP RN
OR RN
SURGEON
ANESTHESIA

NAME
TIME

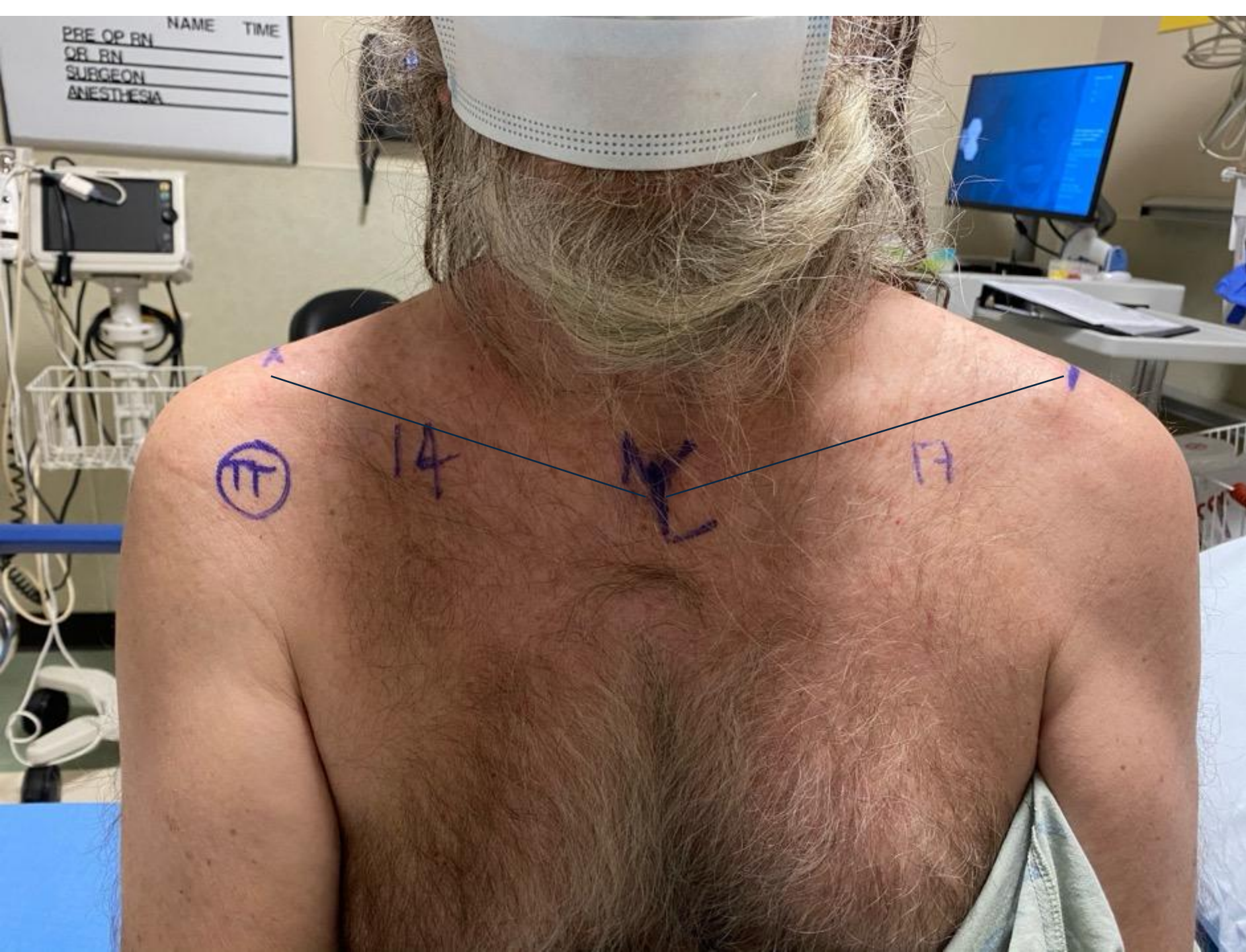

3cm short

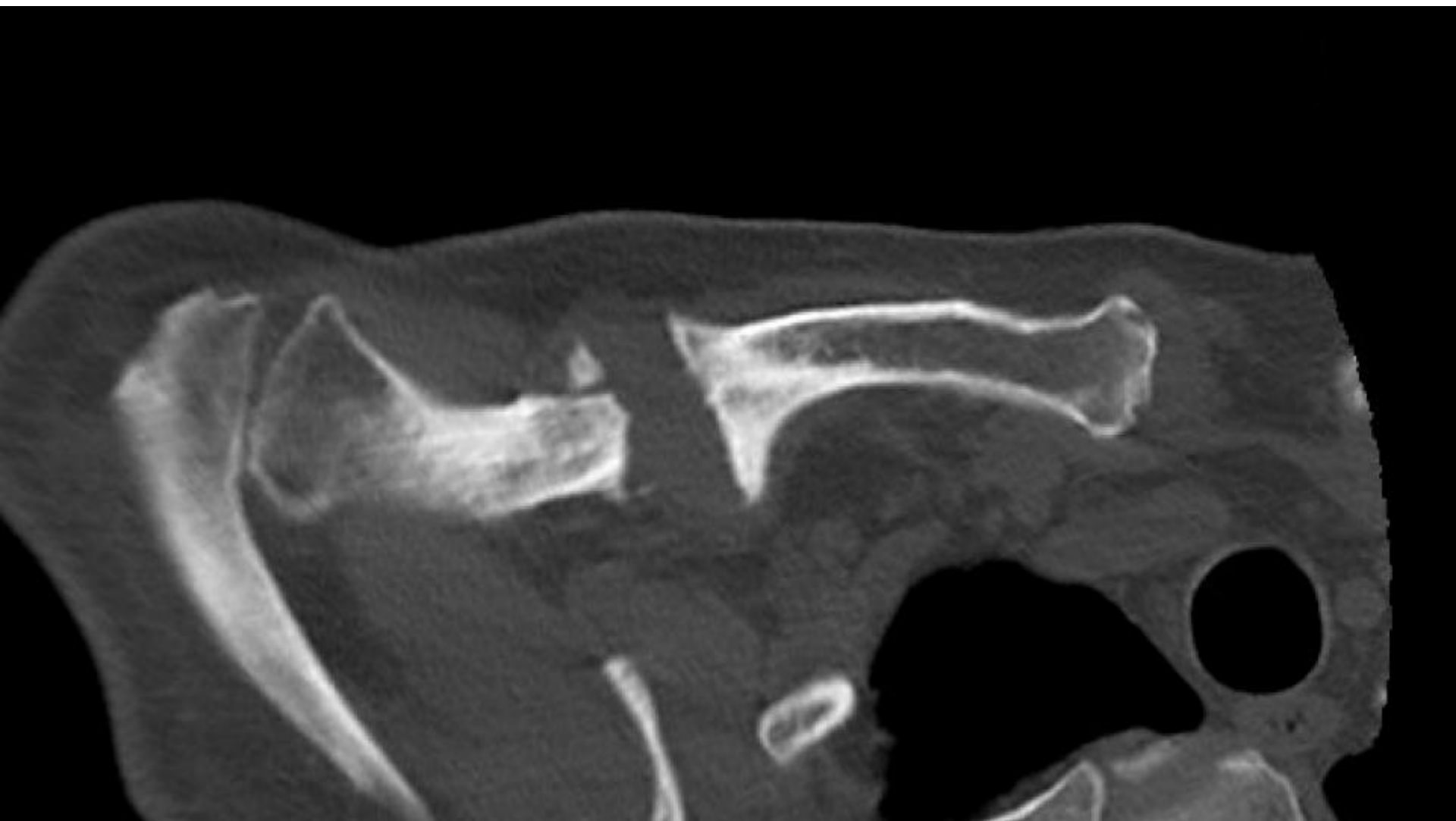

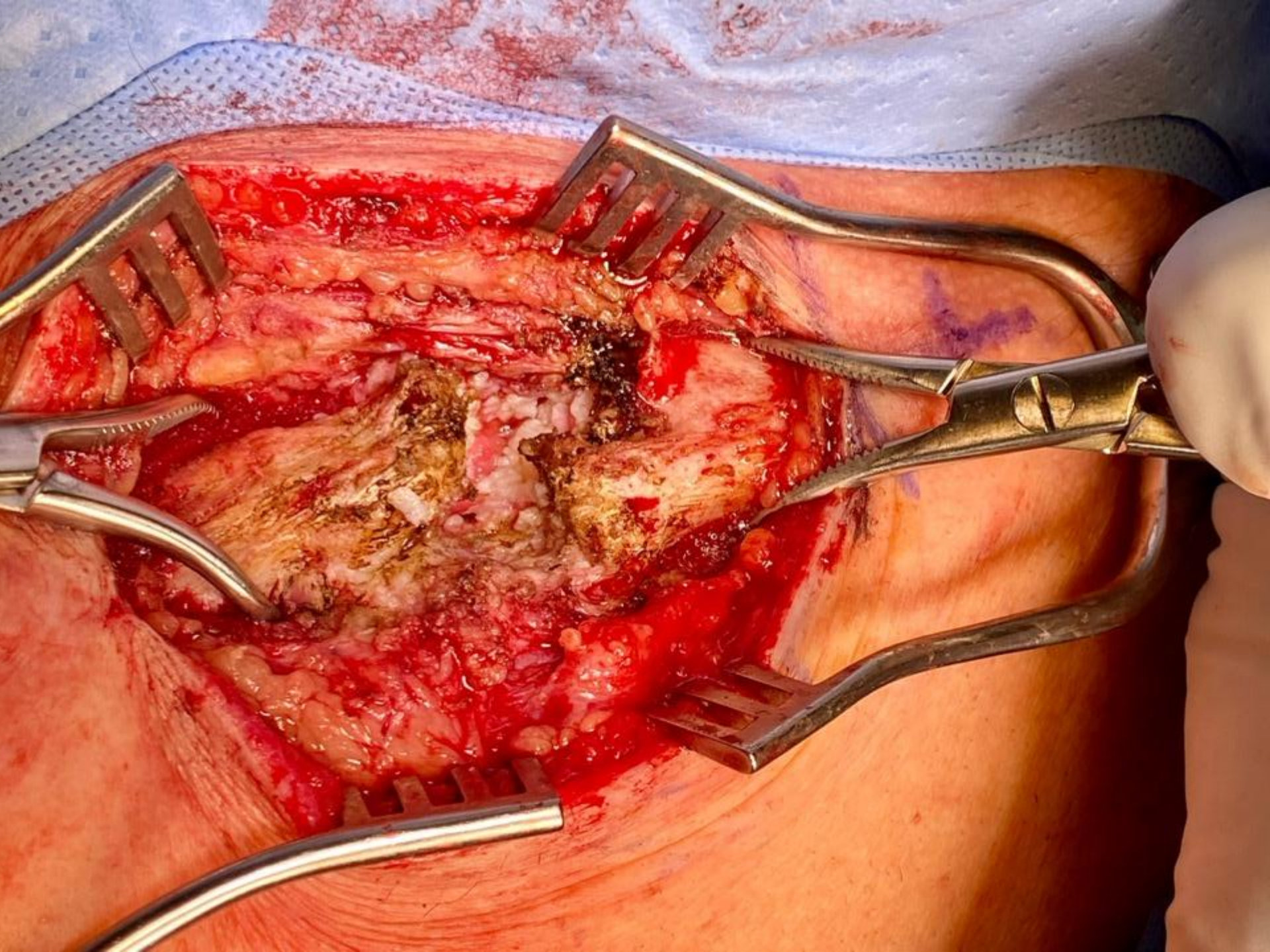

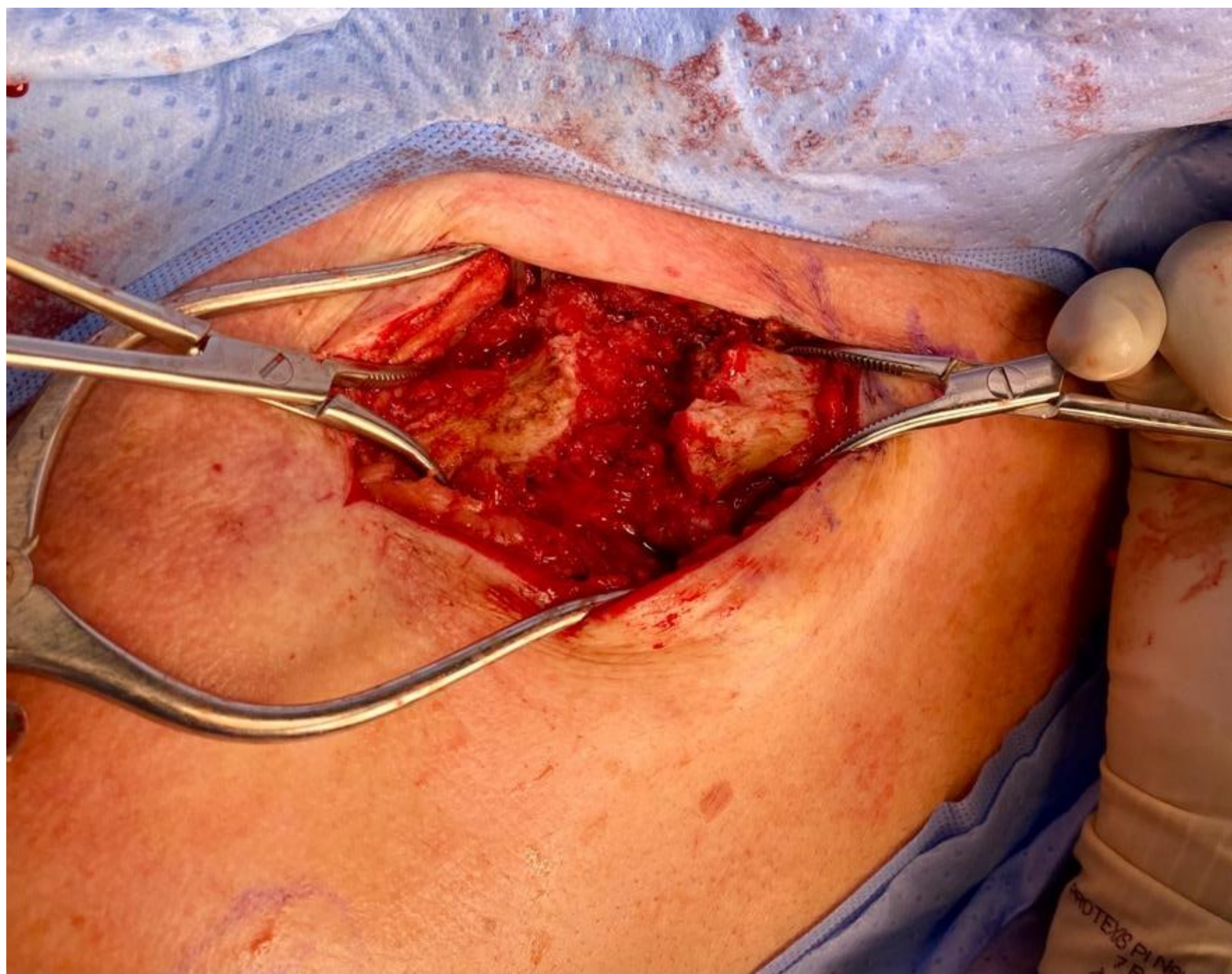

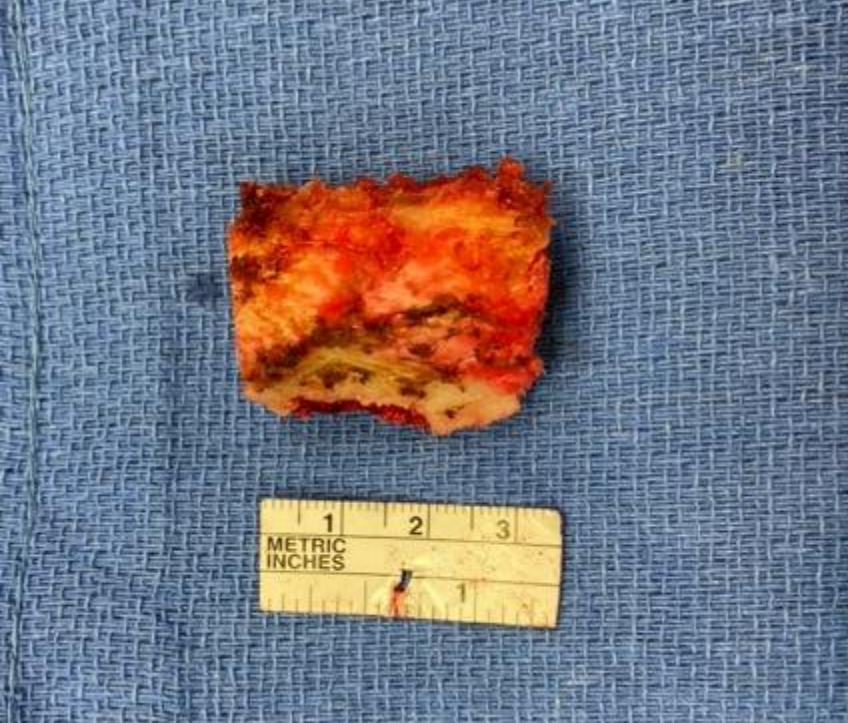

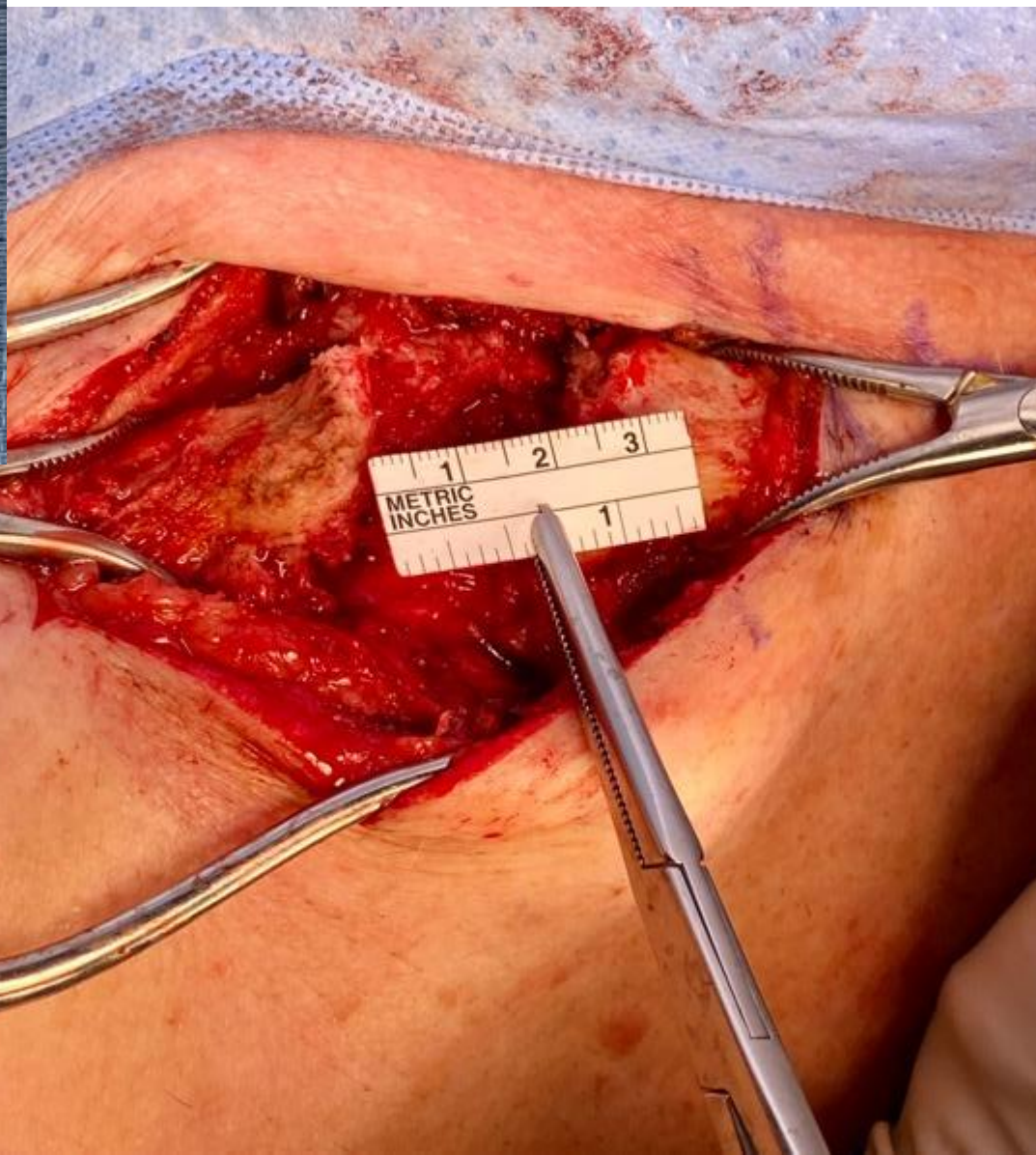

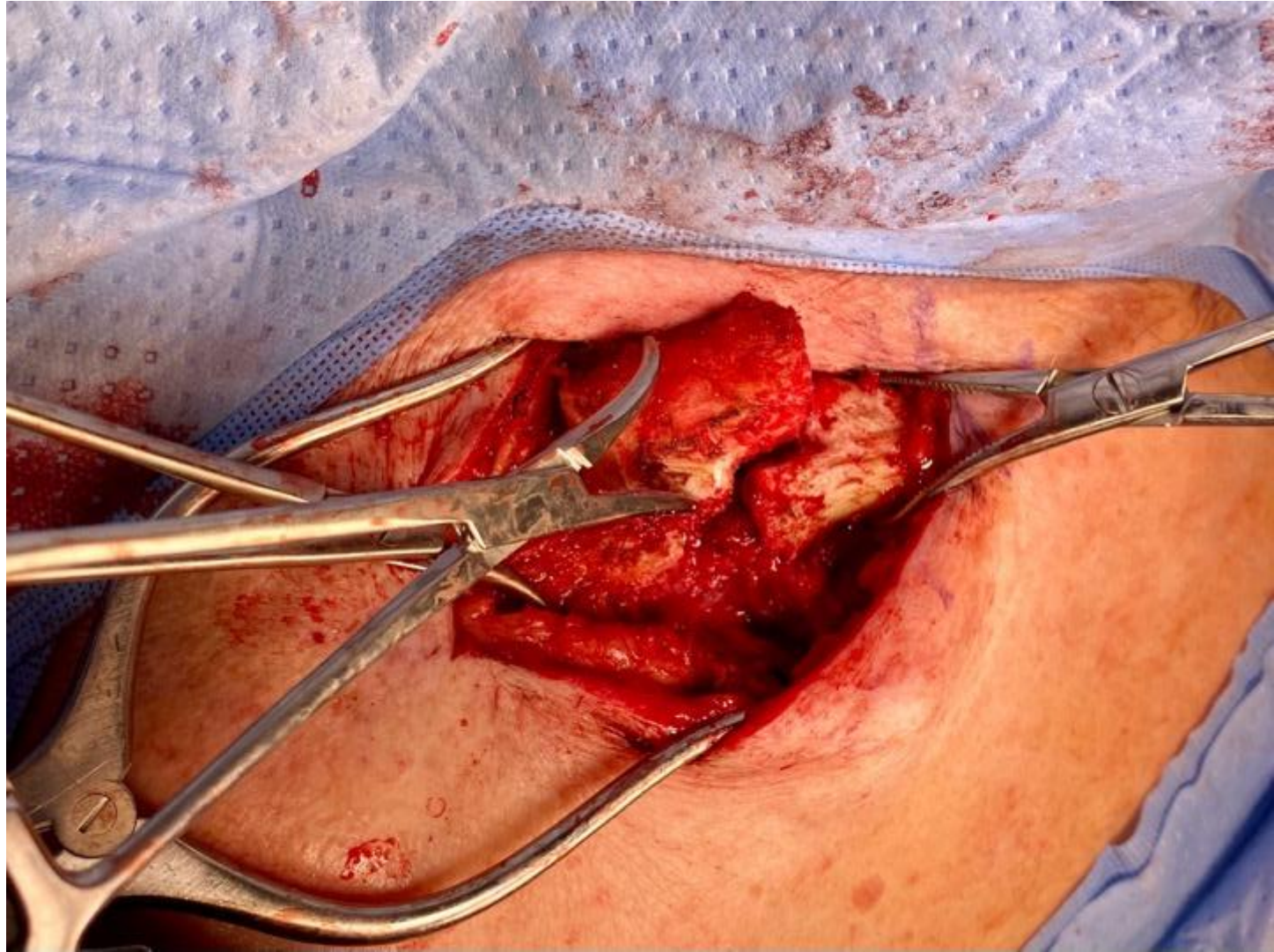

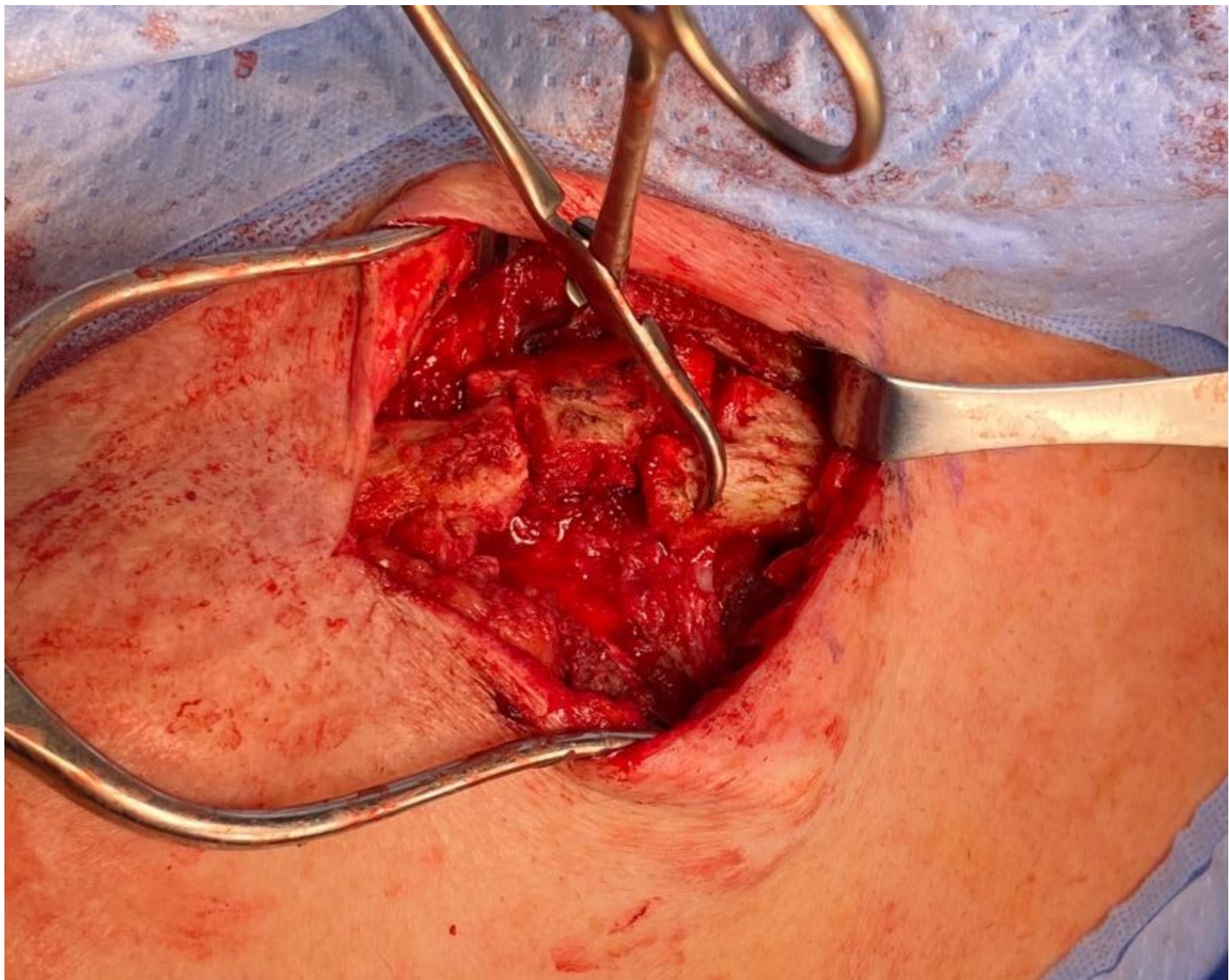

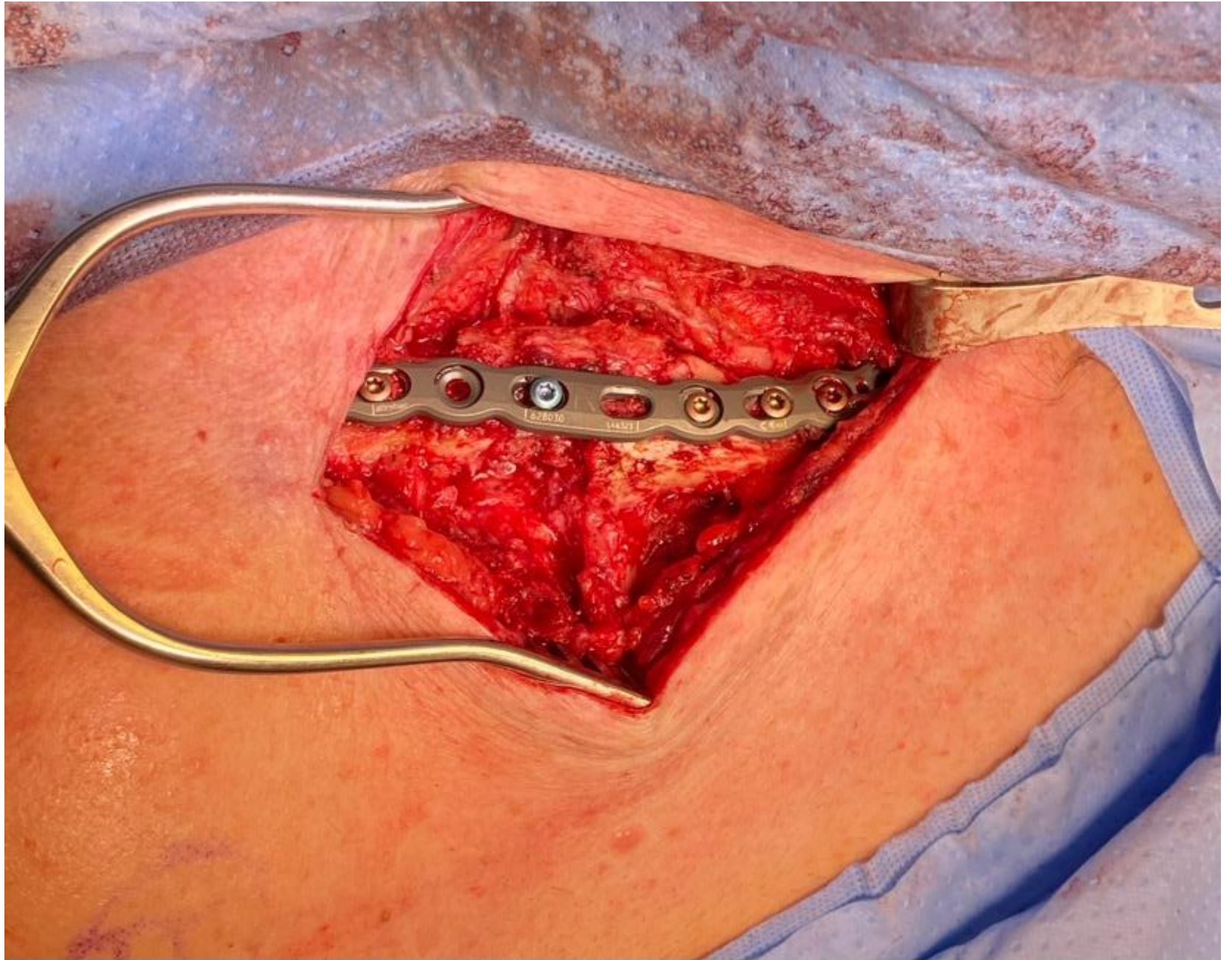

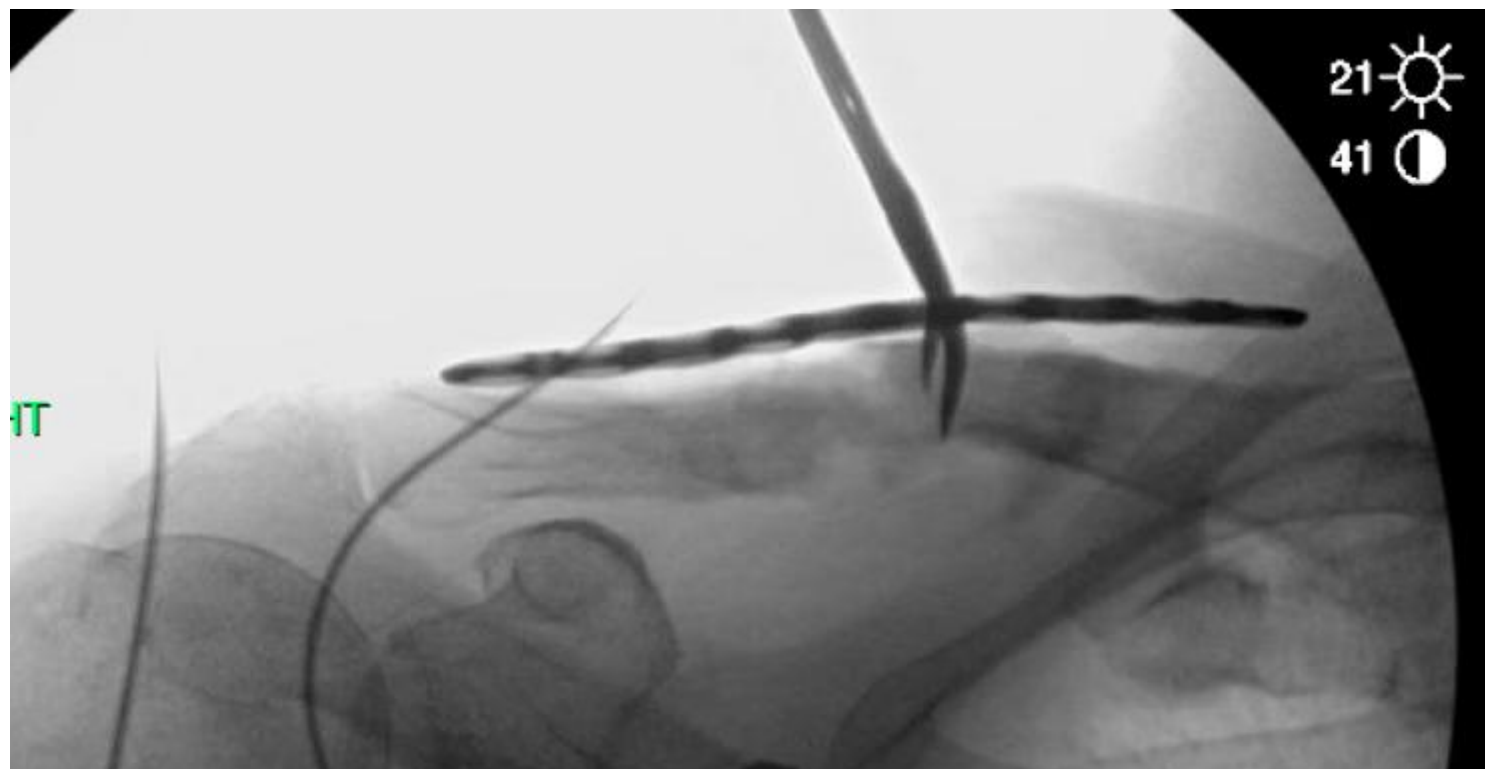

15 DEGREES

ORTH



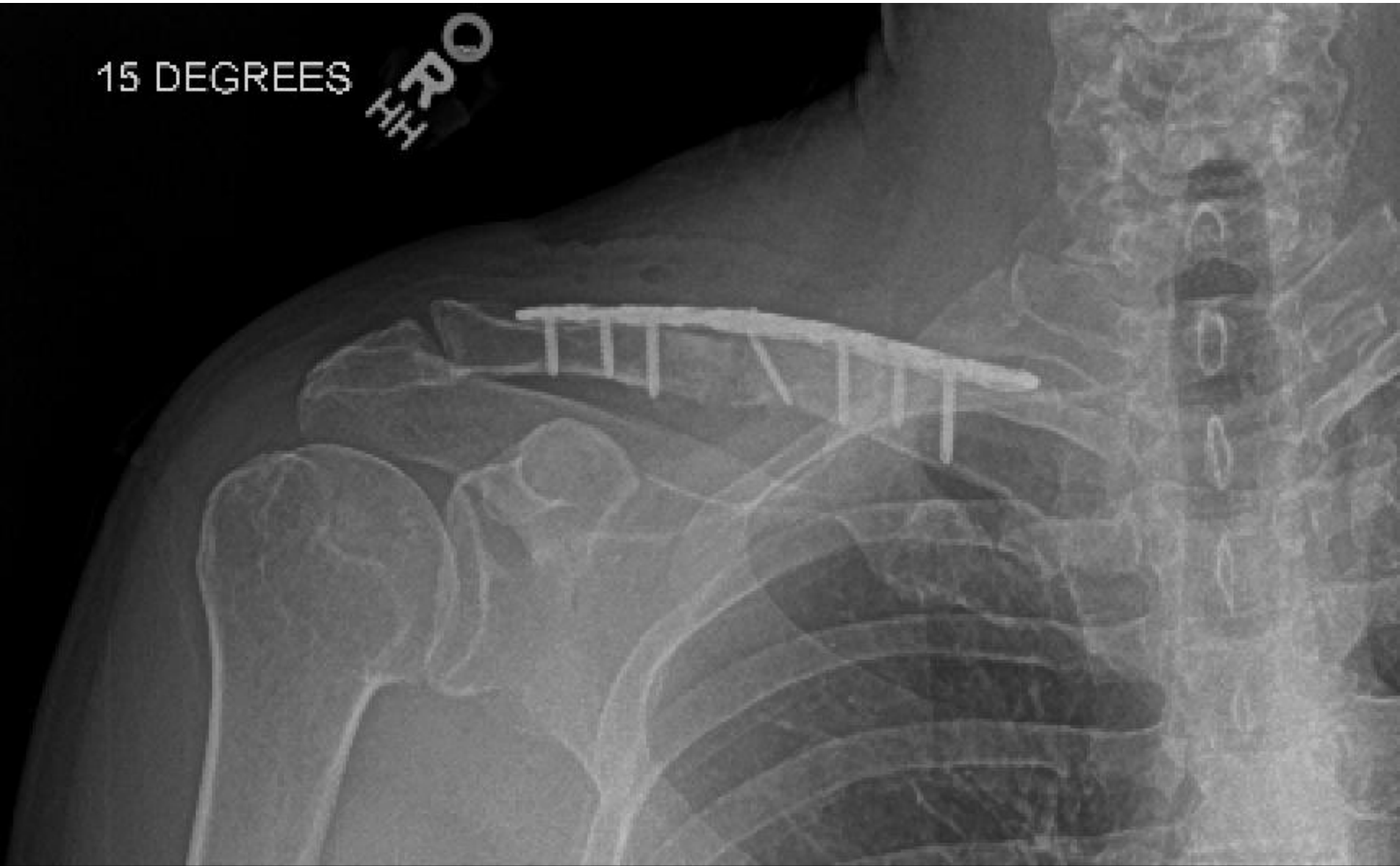

6 months post-op







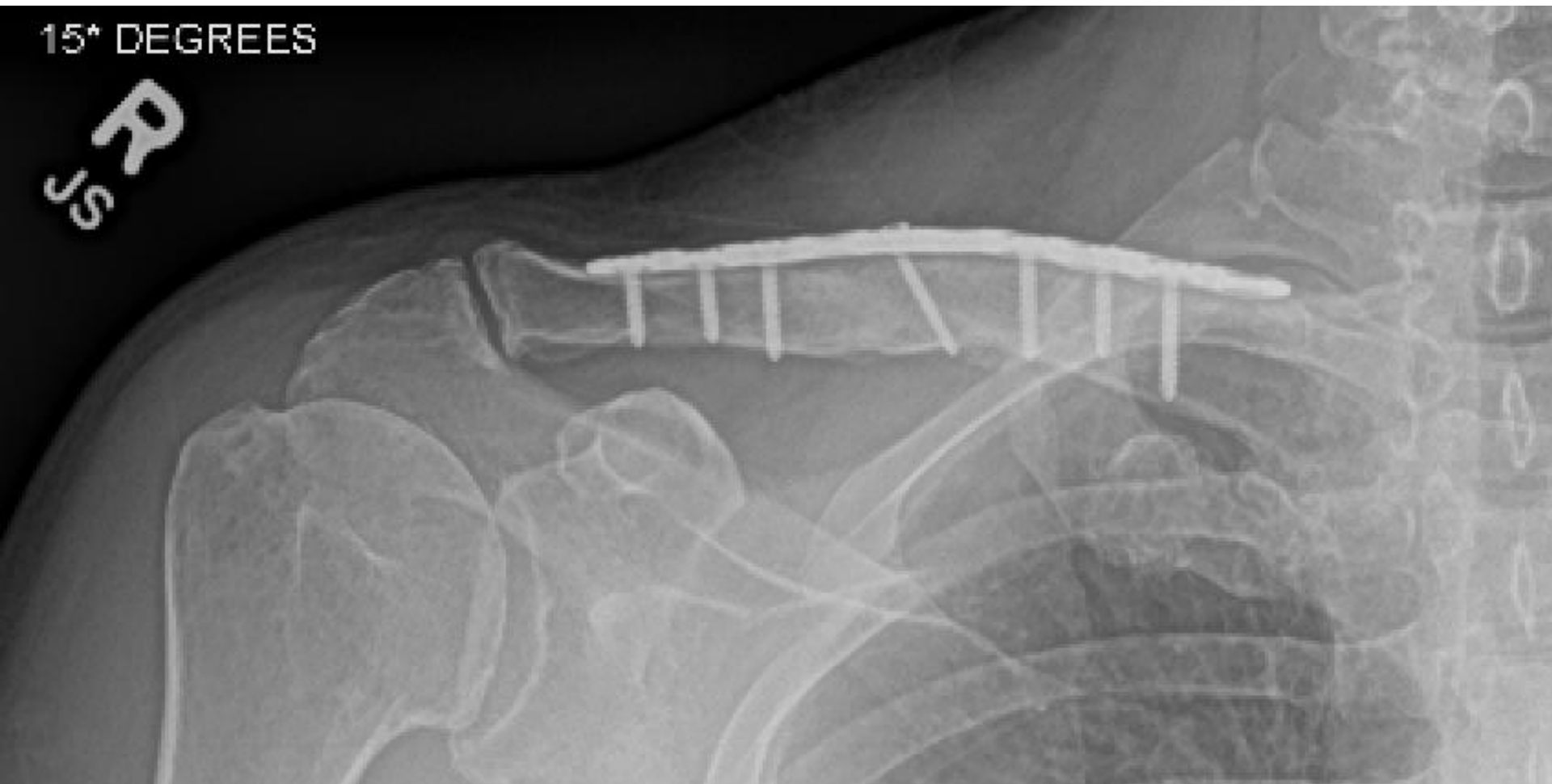

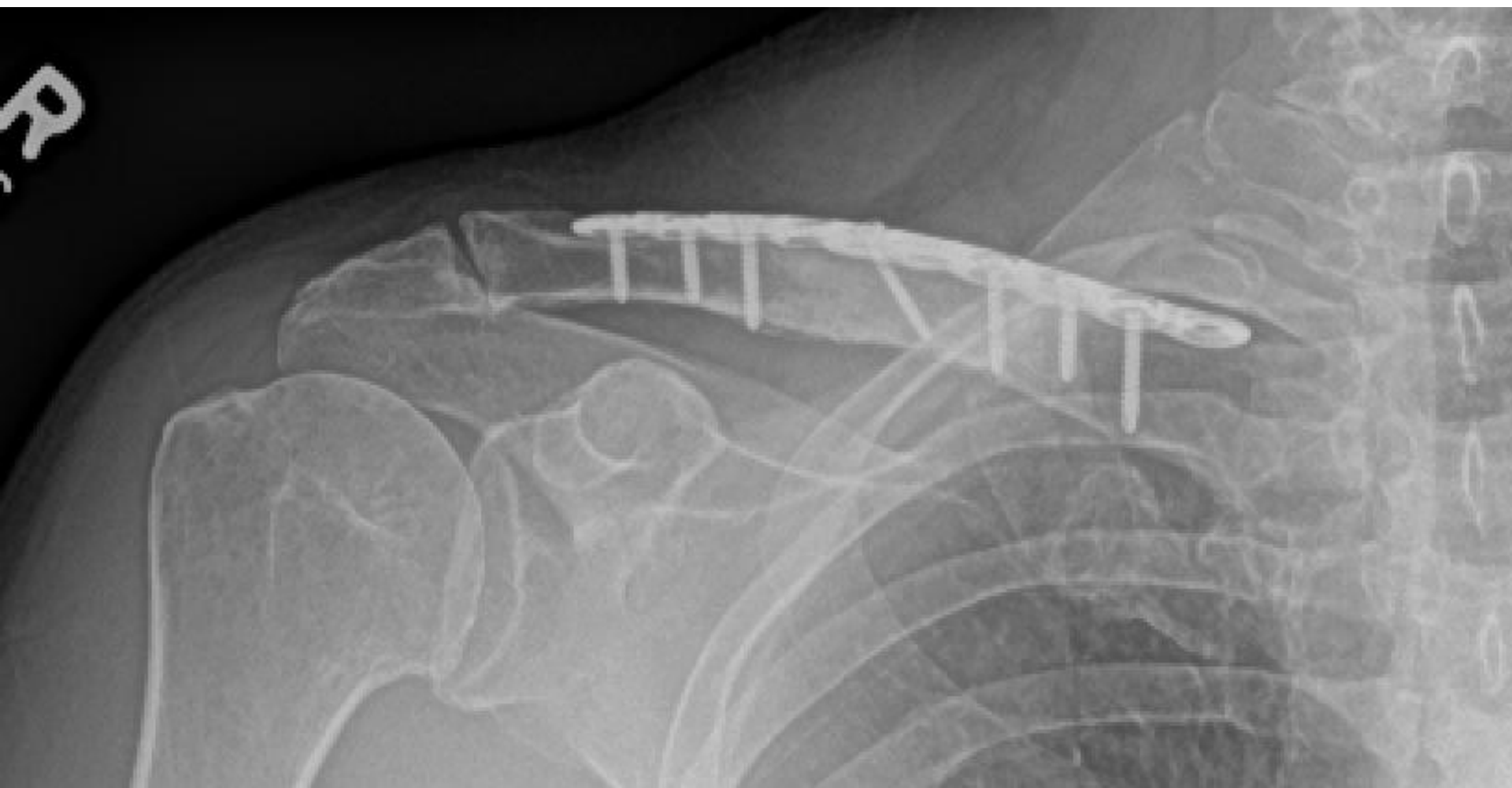

Case 2

14 year old Football player

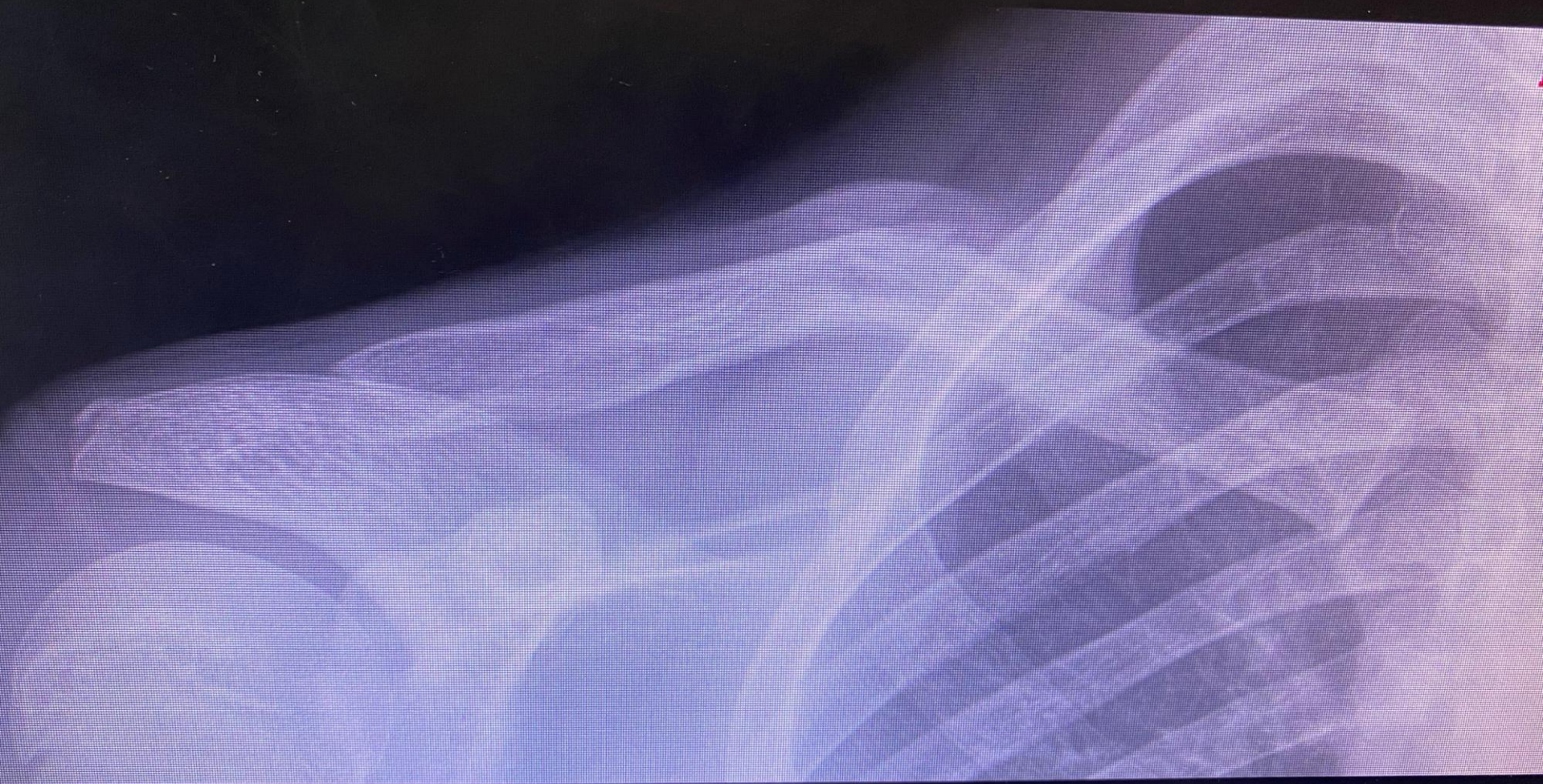

15* DEGREES

46°



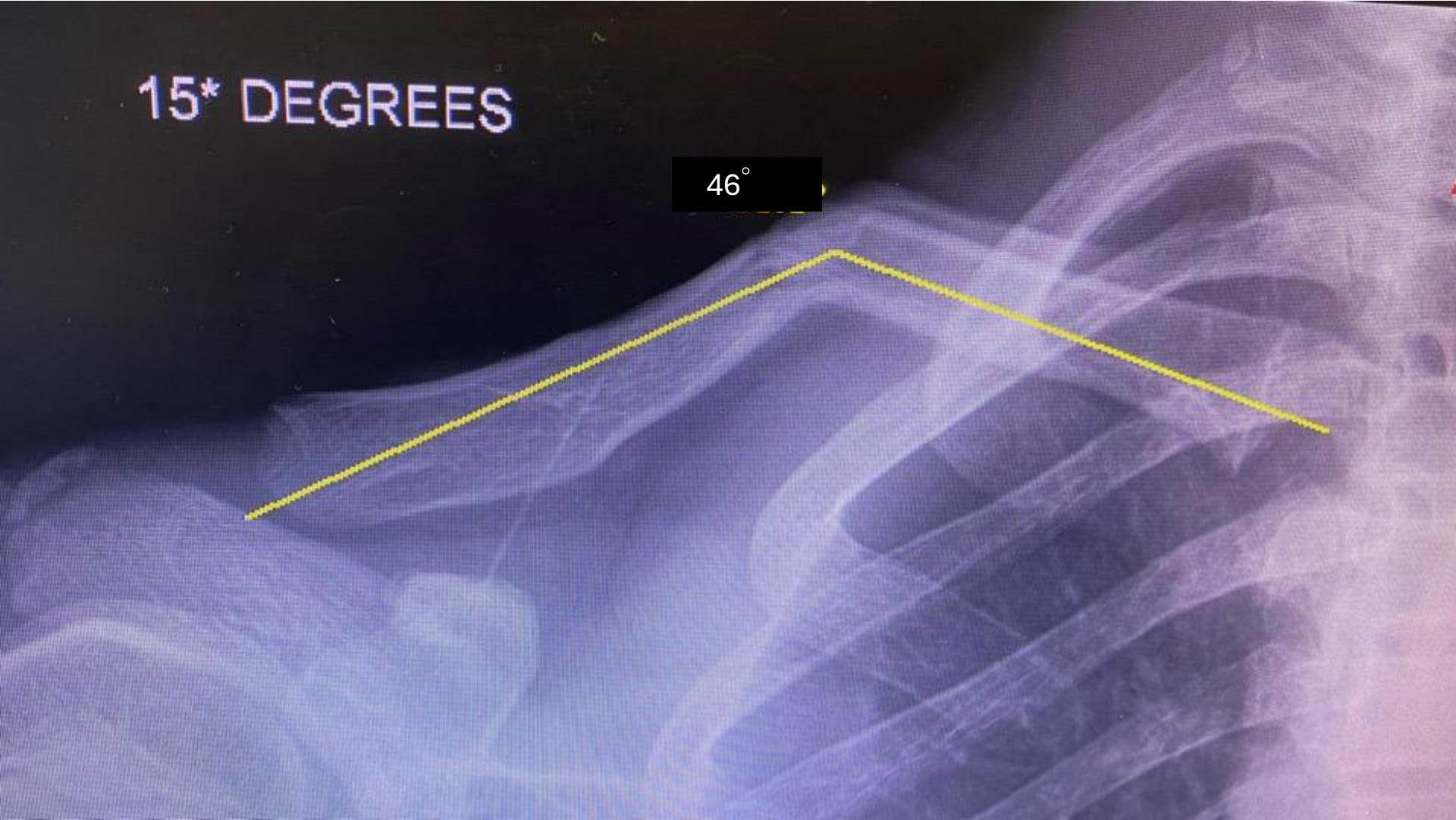

2 months later







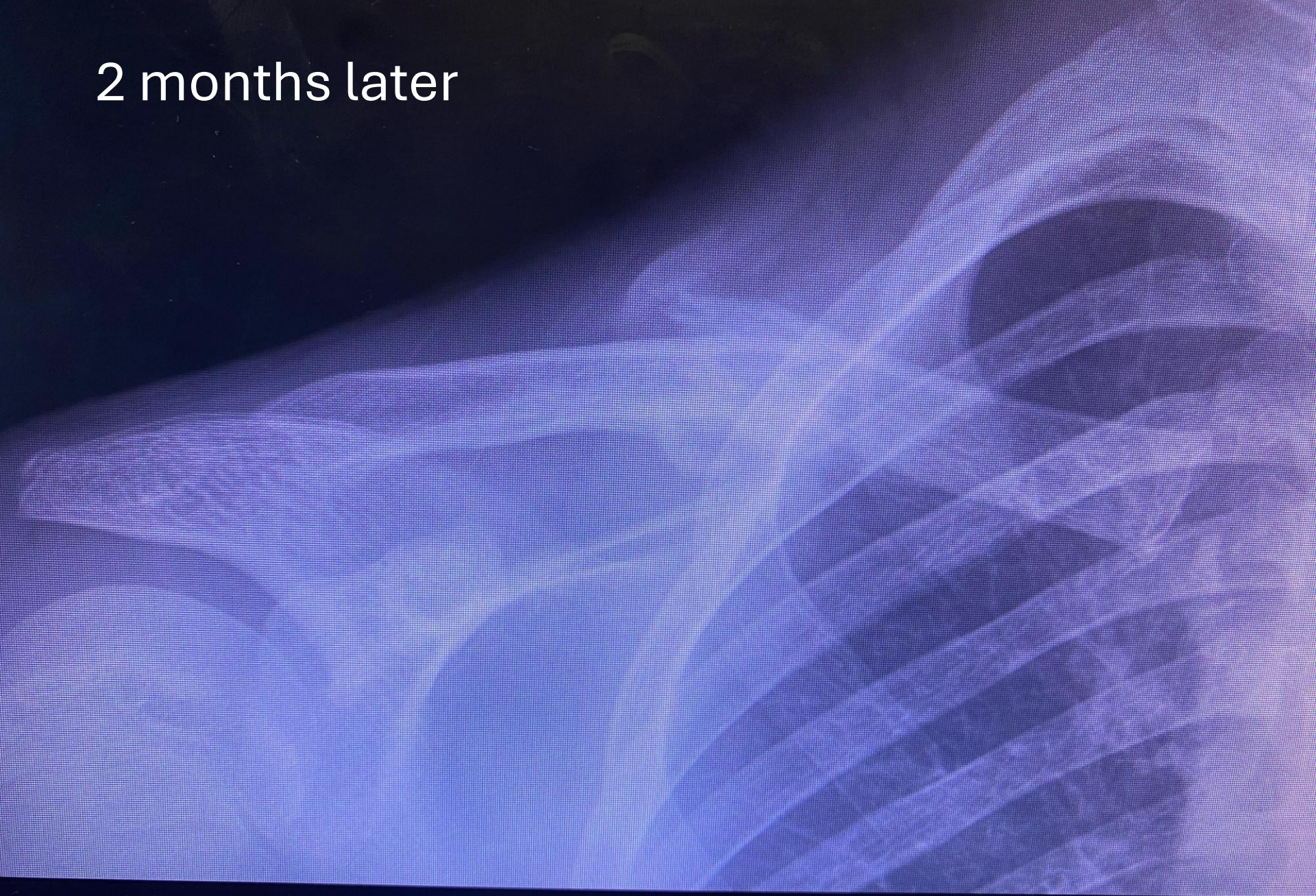

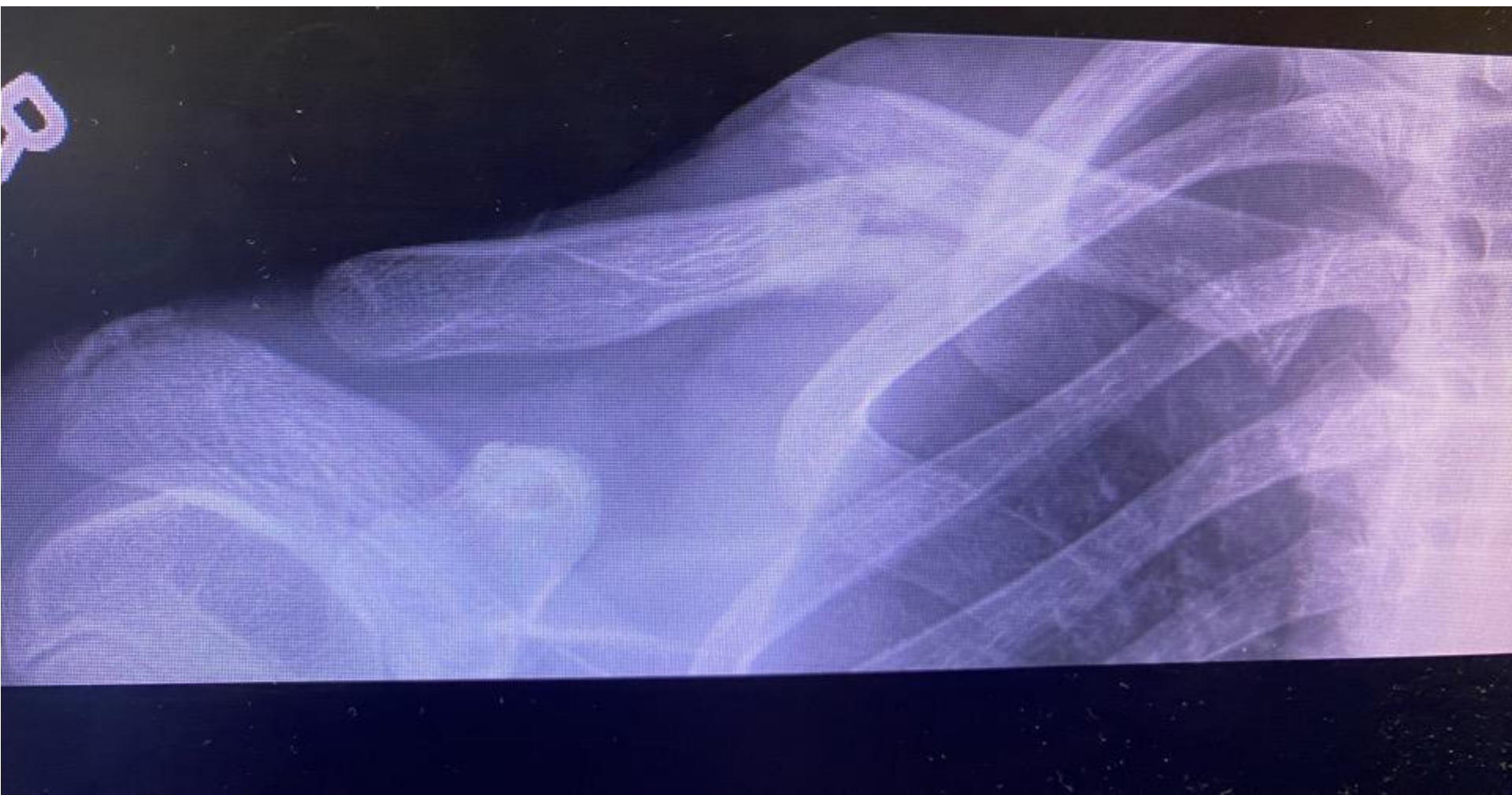

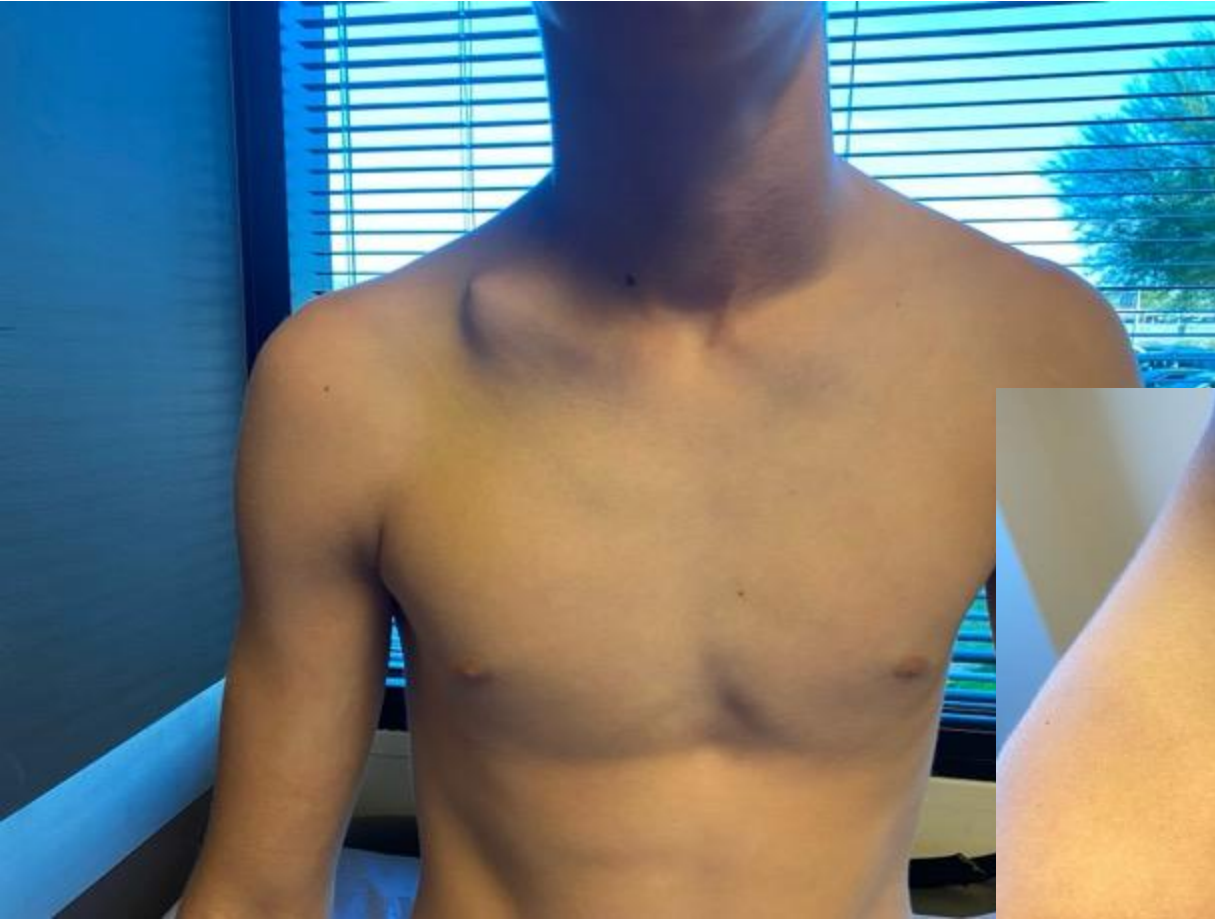

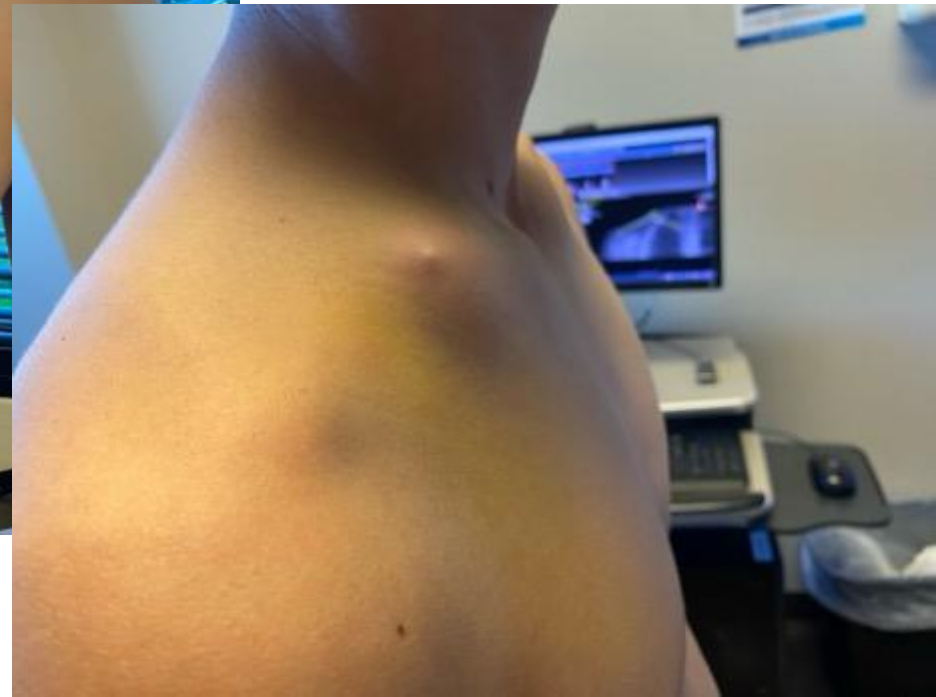

2 months post-op

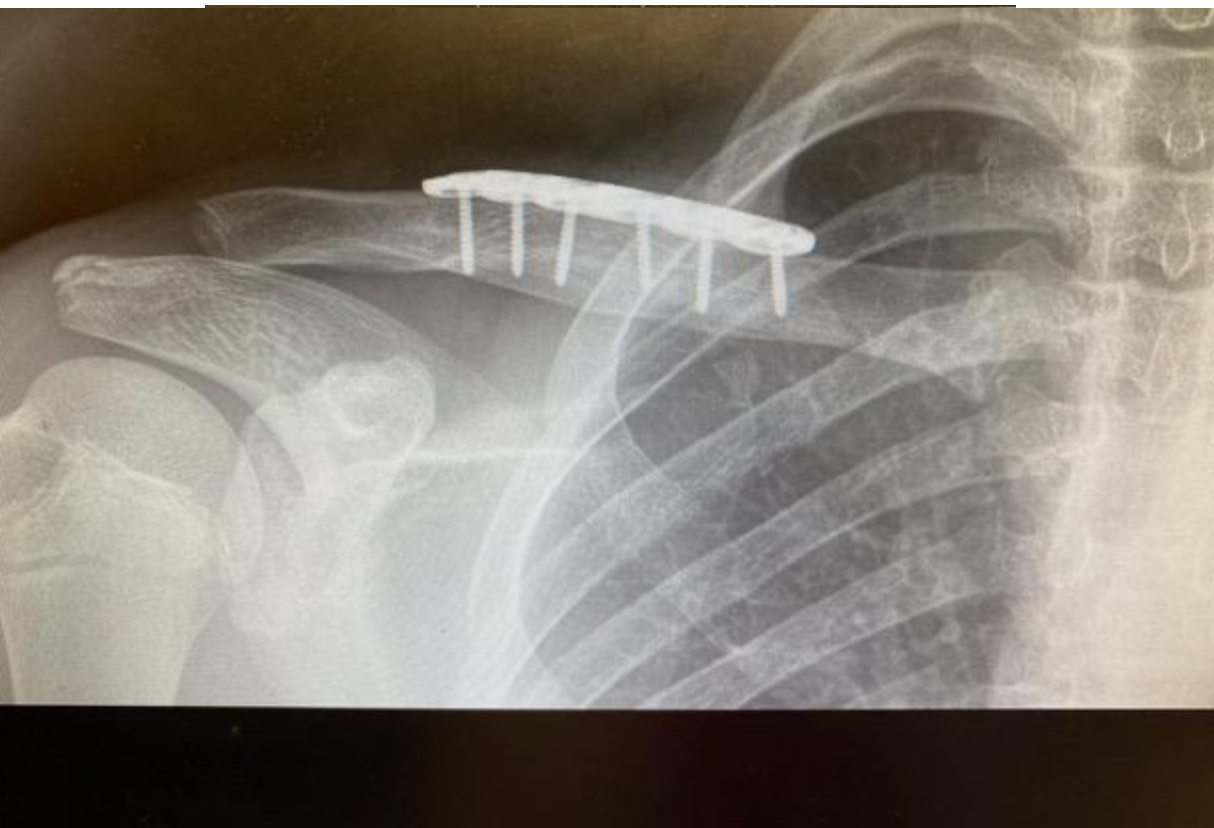

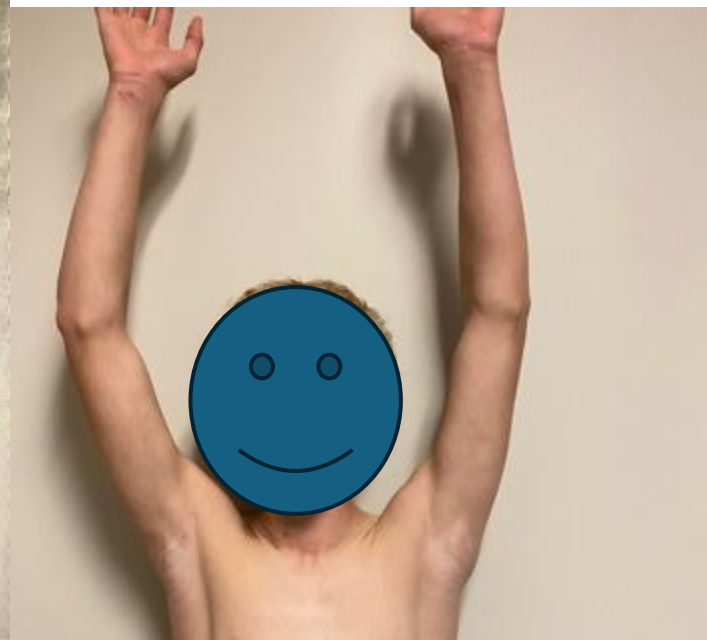

- CD
- 15M



8

UPRIGHT



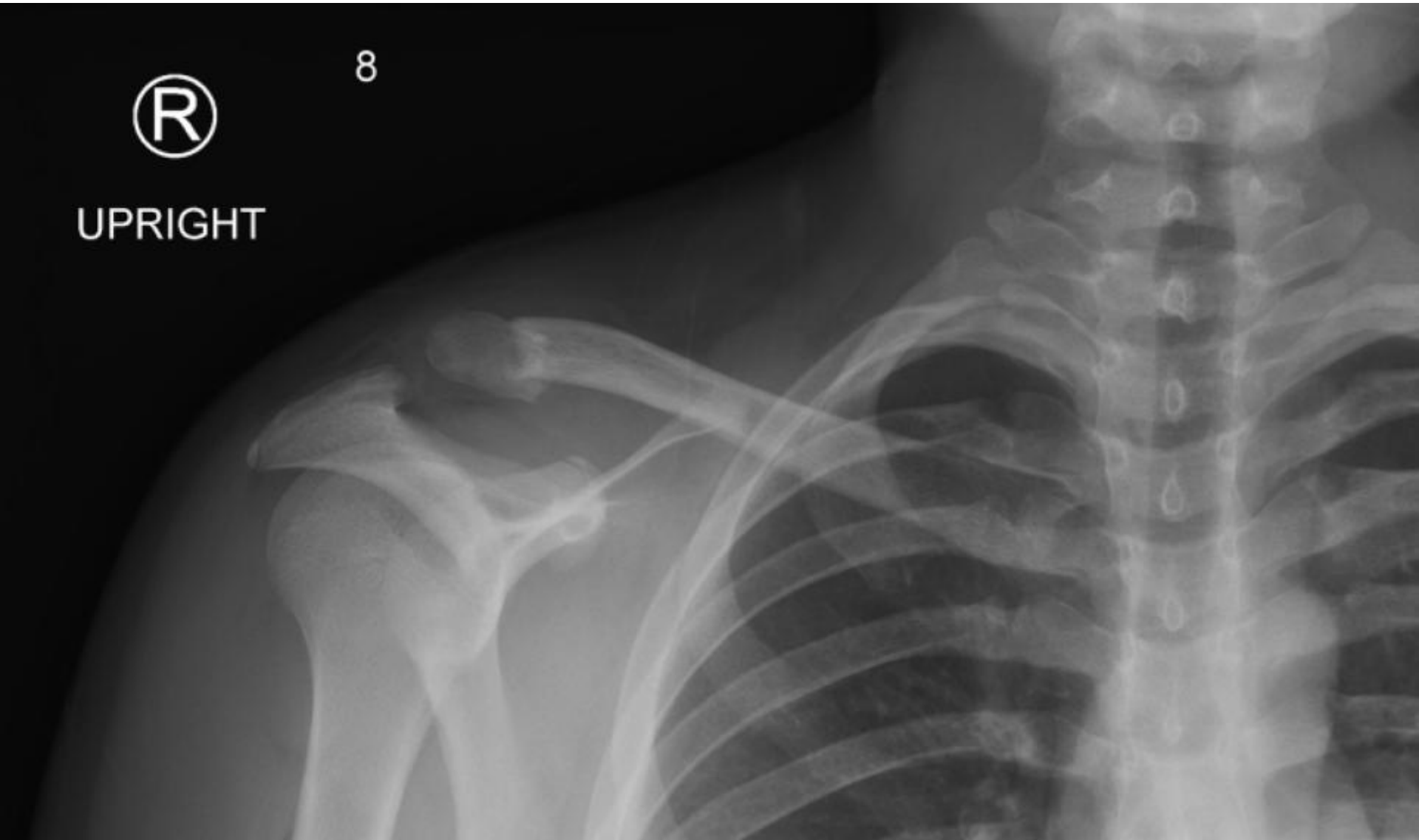

8

®
R



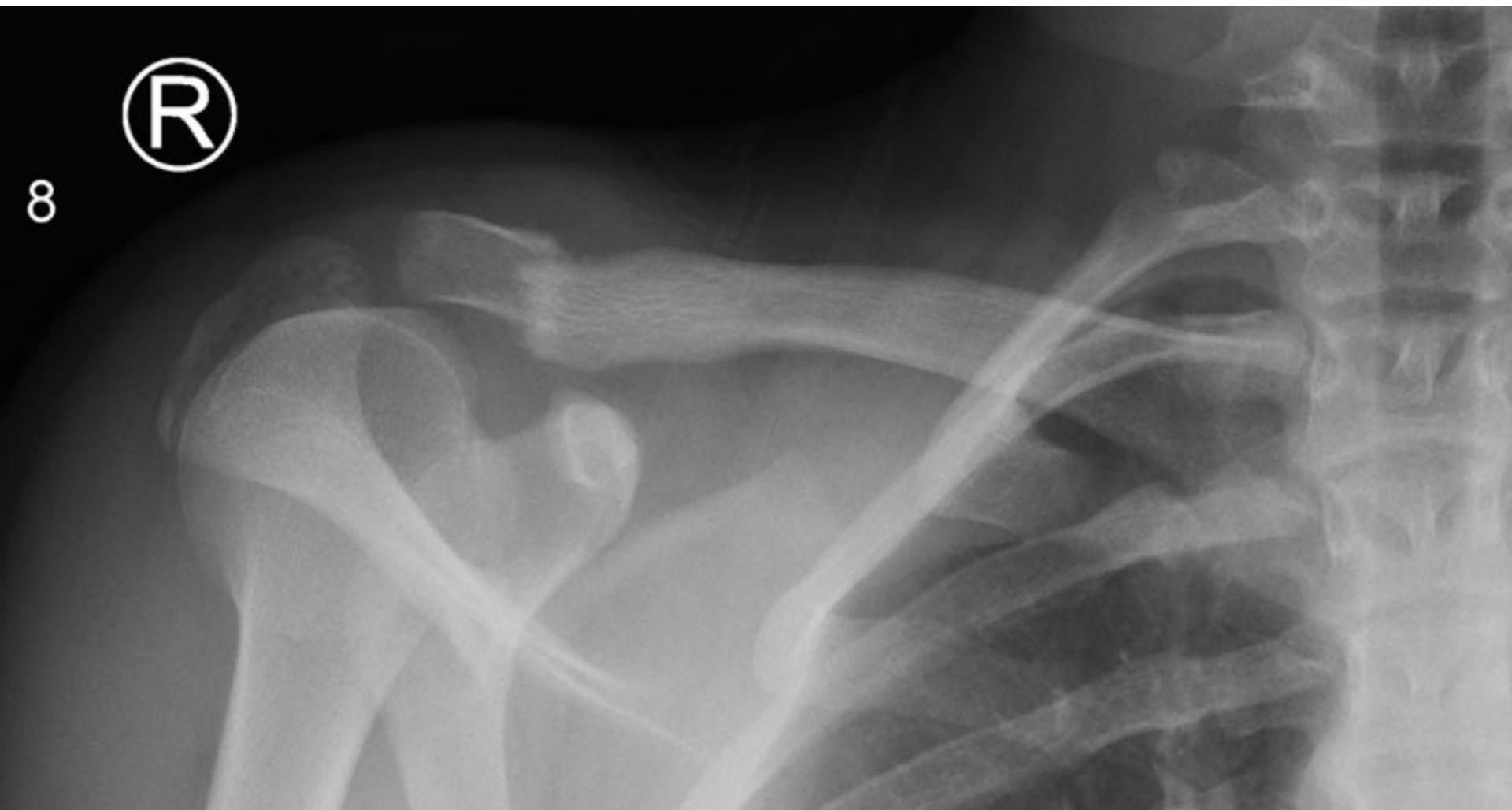

24

®



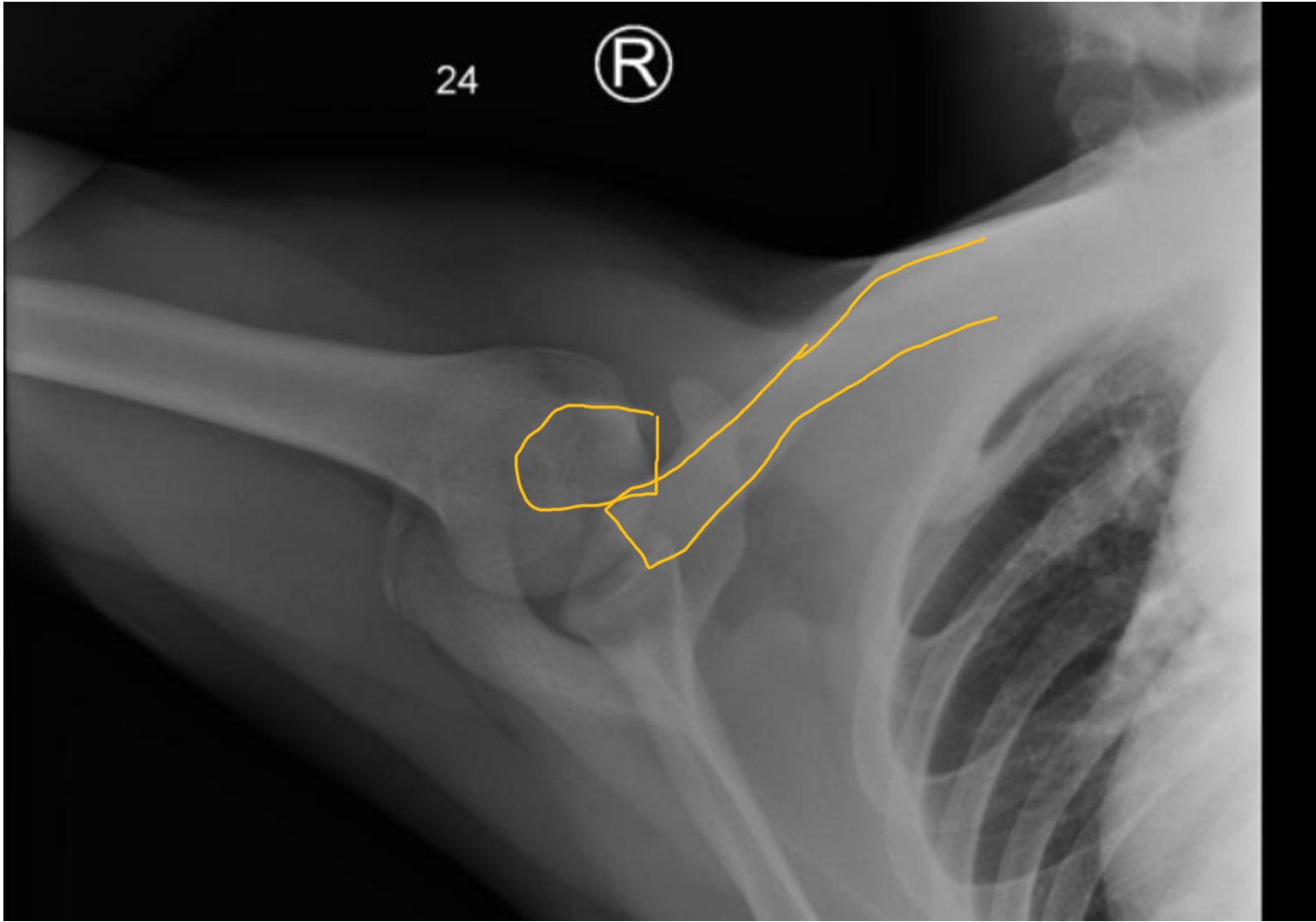

M

37



72 kVp

0.71 mA

RIGHT



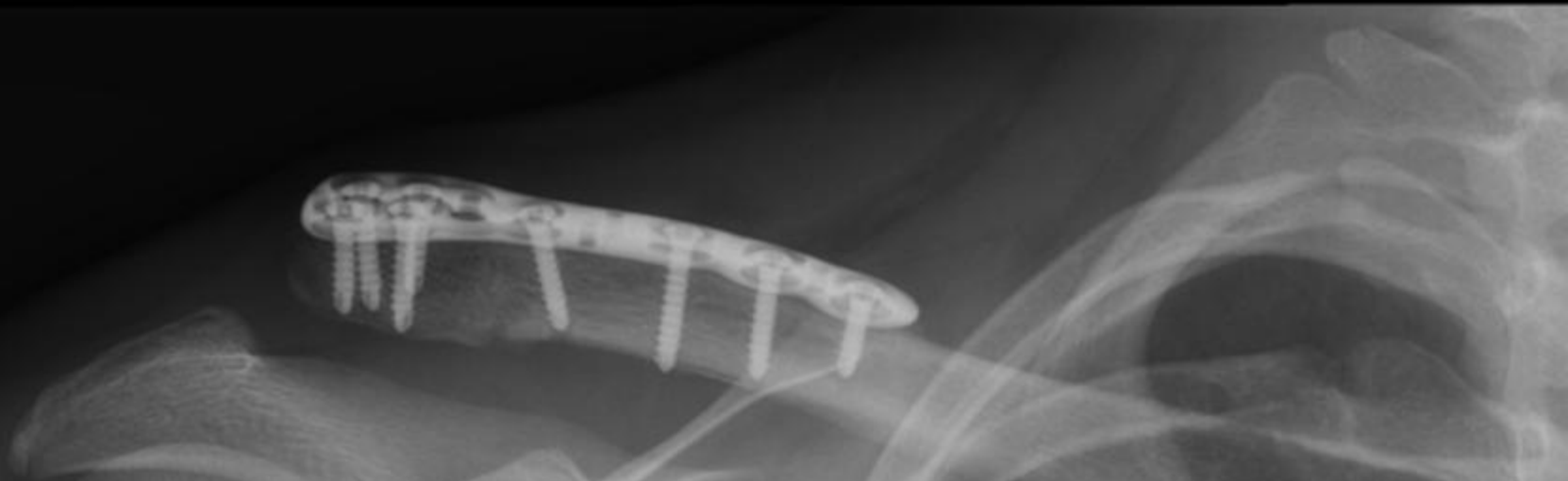

HT



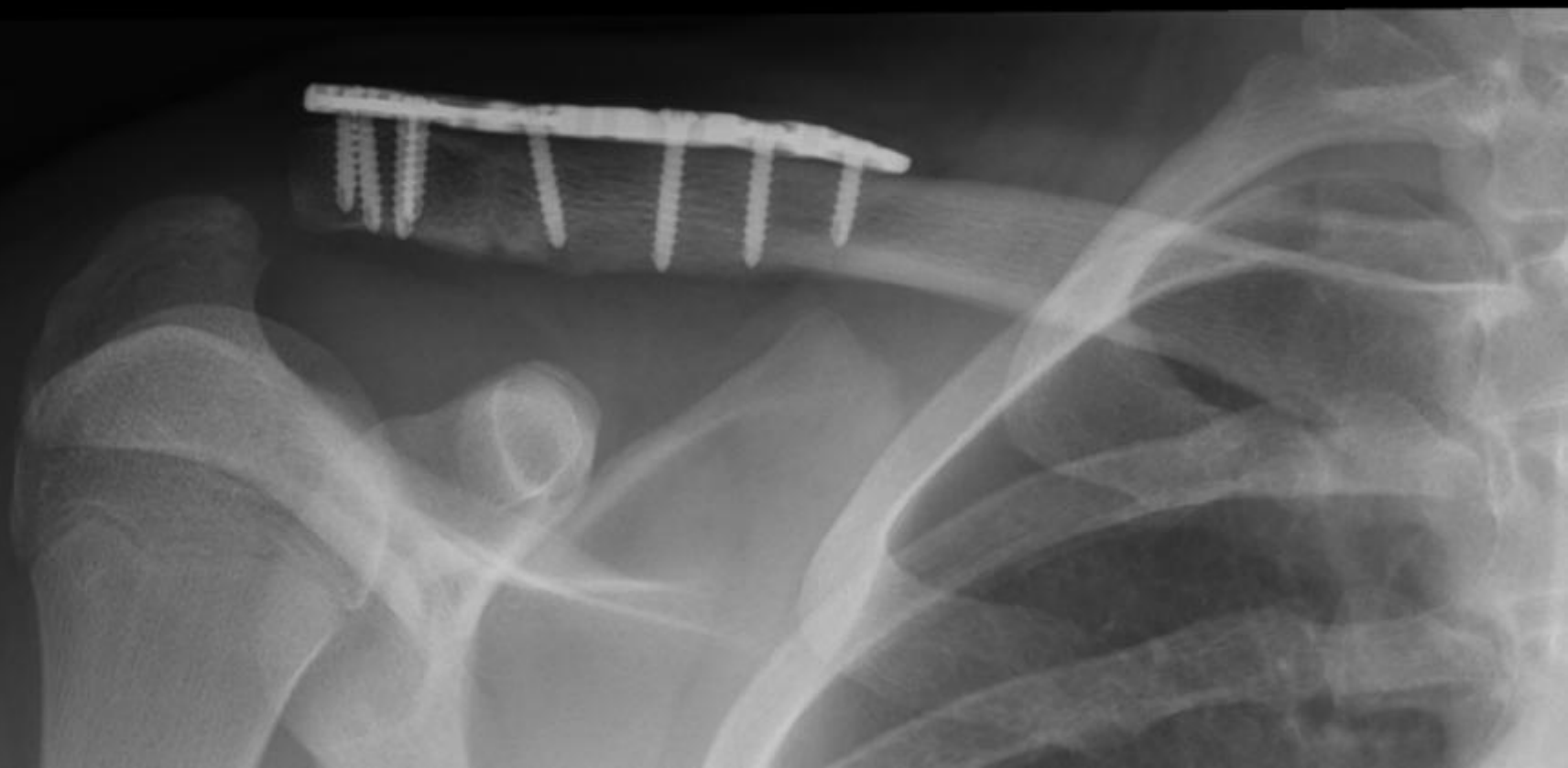

- 20's male
- MVC
- Poly trauma



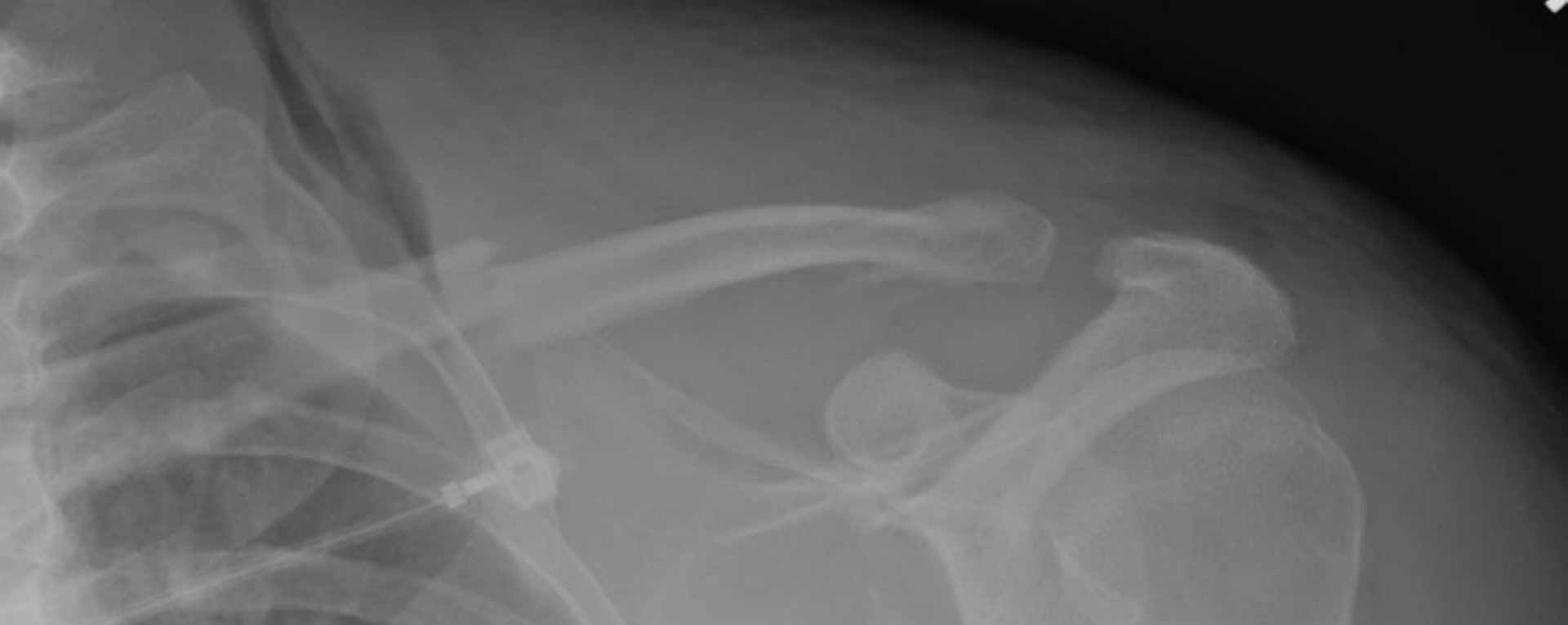

PORTABLE

145

UPRIGHT



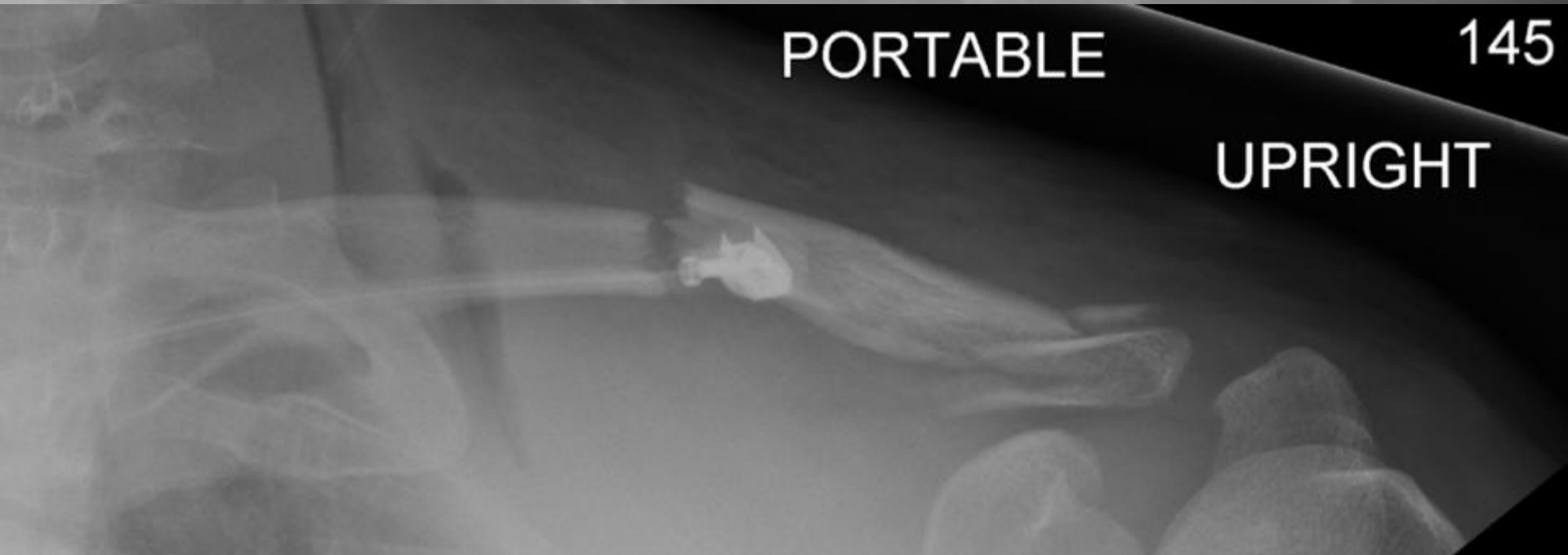

PORTABLE
UPRIGHT



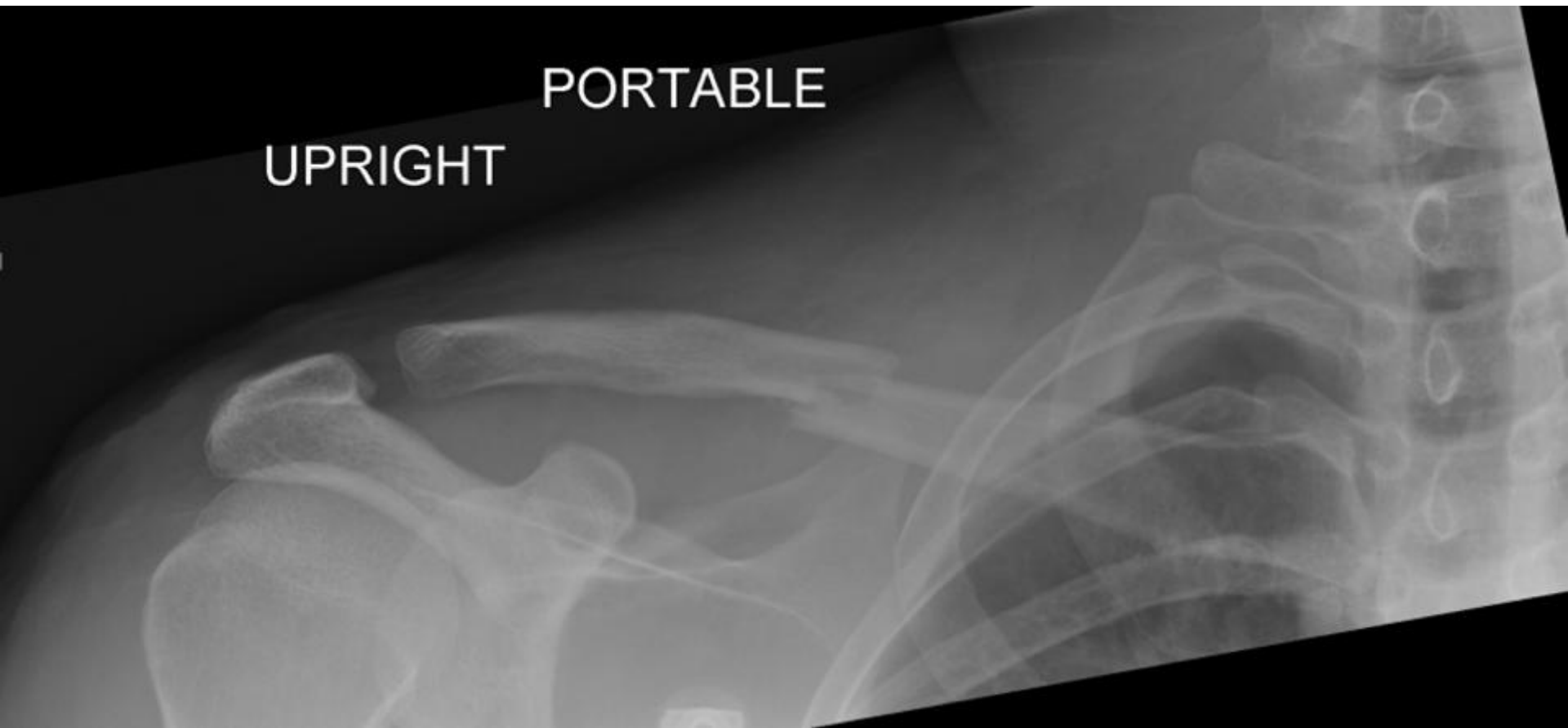

- What would you do for the left side?
 - How would you fix the distal clavicle?
 - How would you fix the midshaft clavicle?
 - One implant or two?
- What about the right? Fix or non-op?







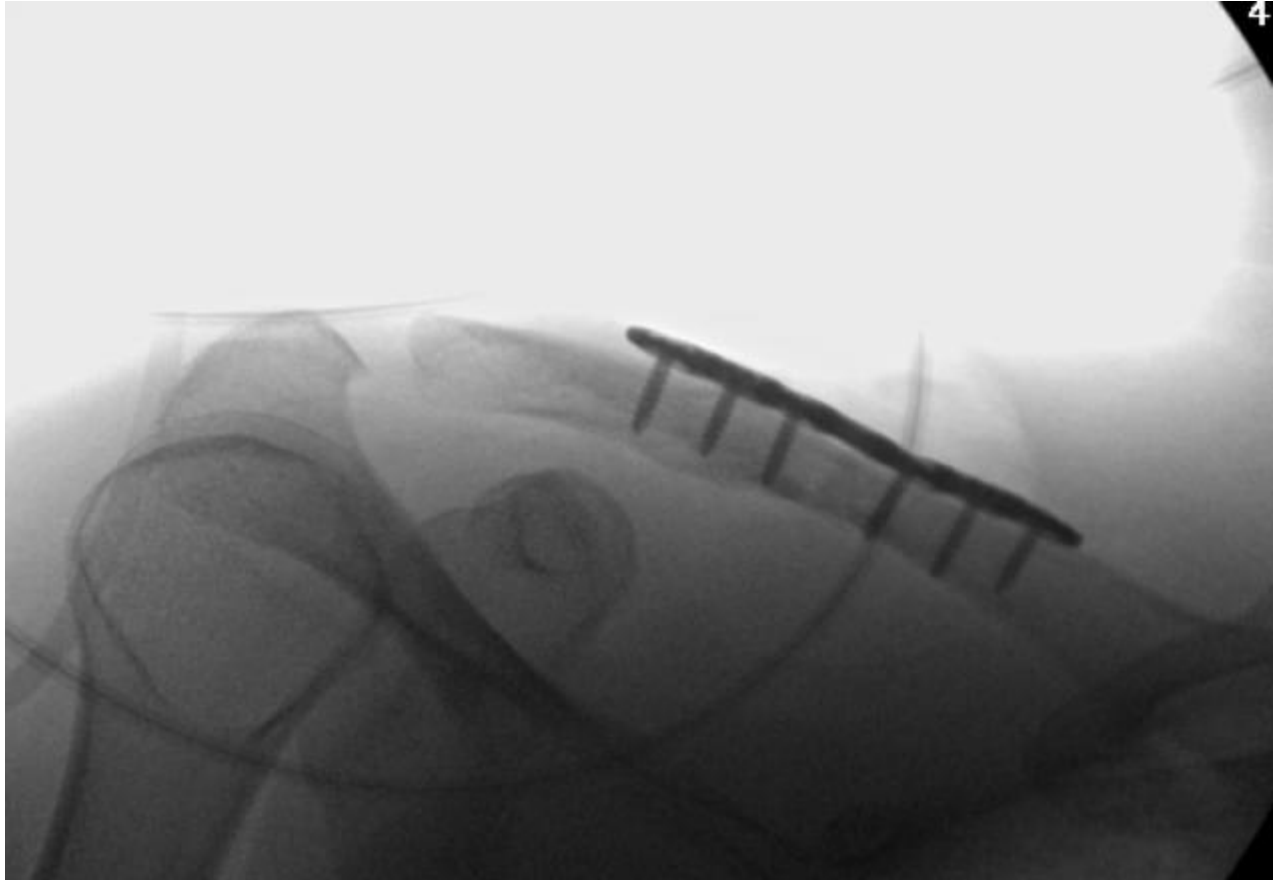

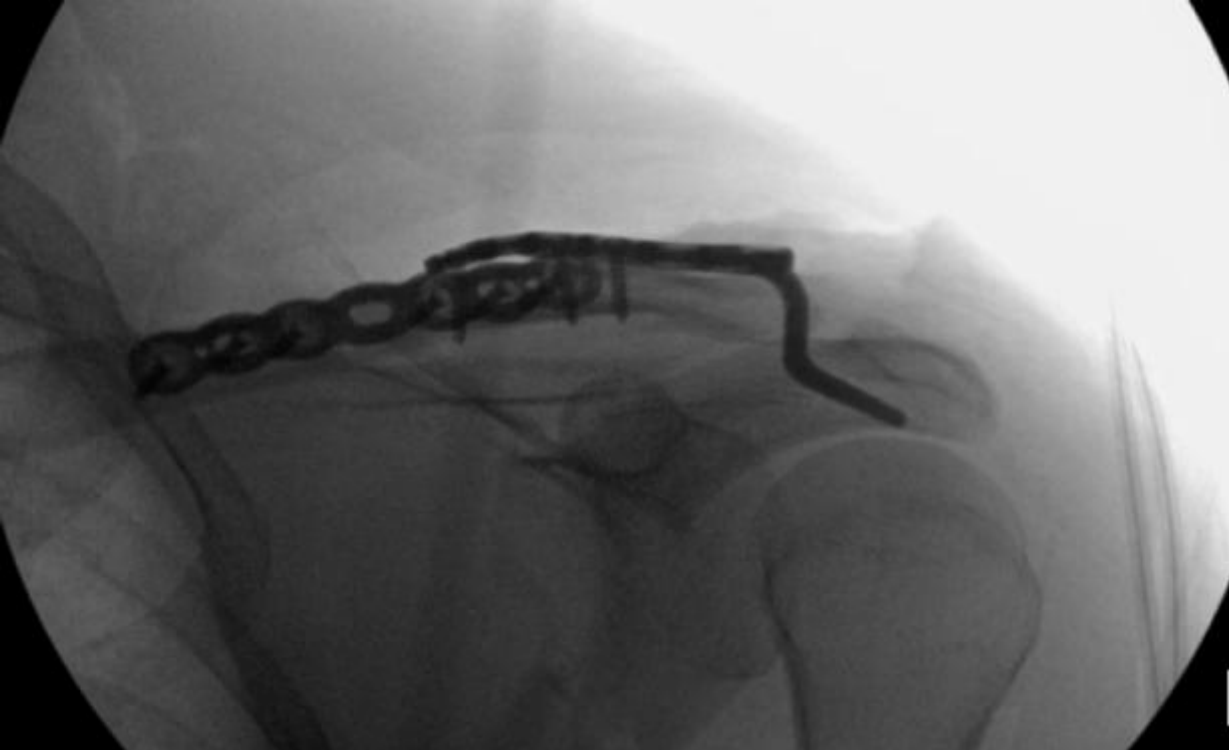

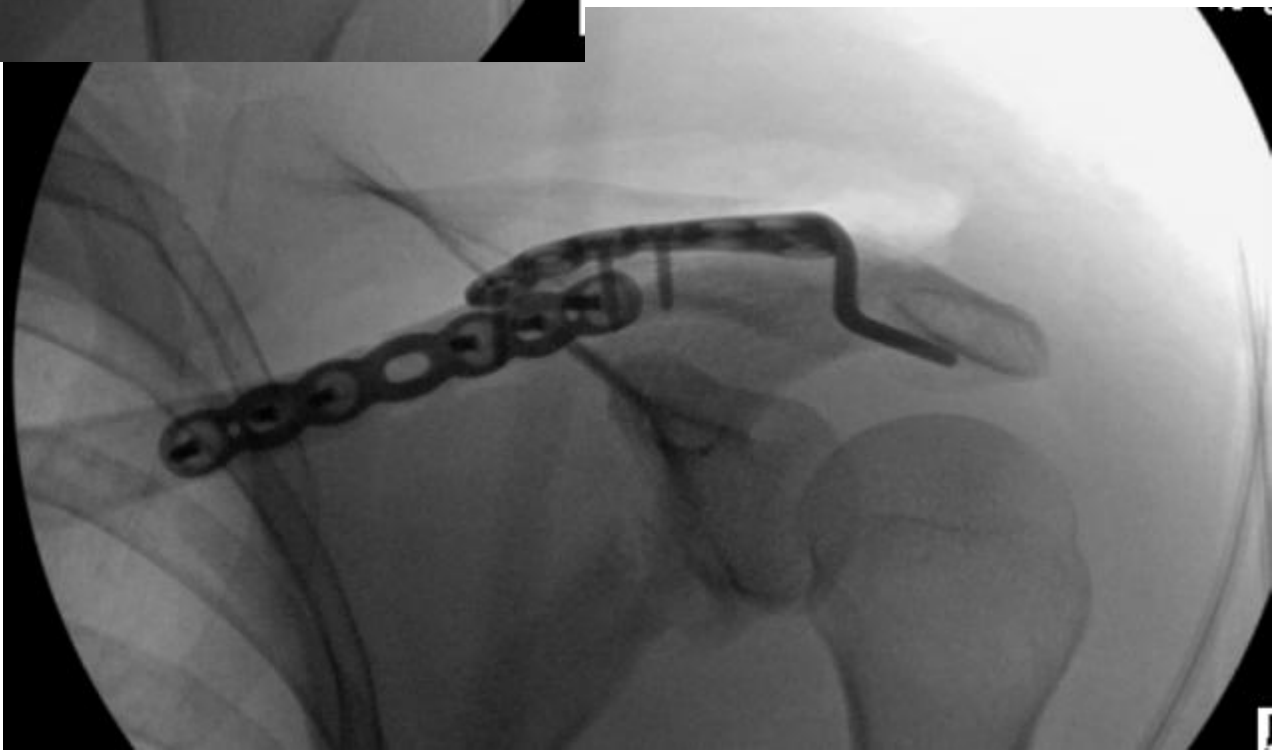

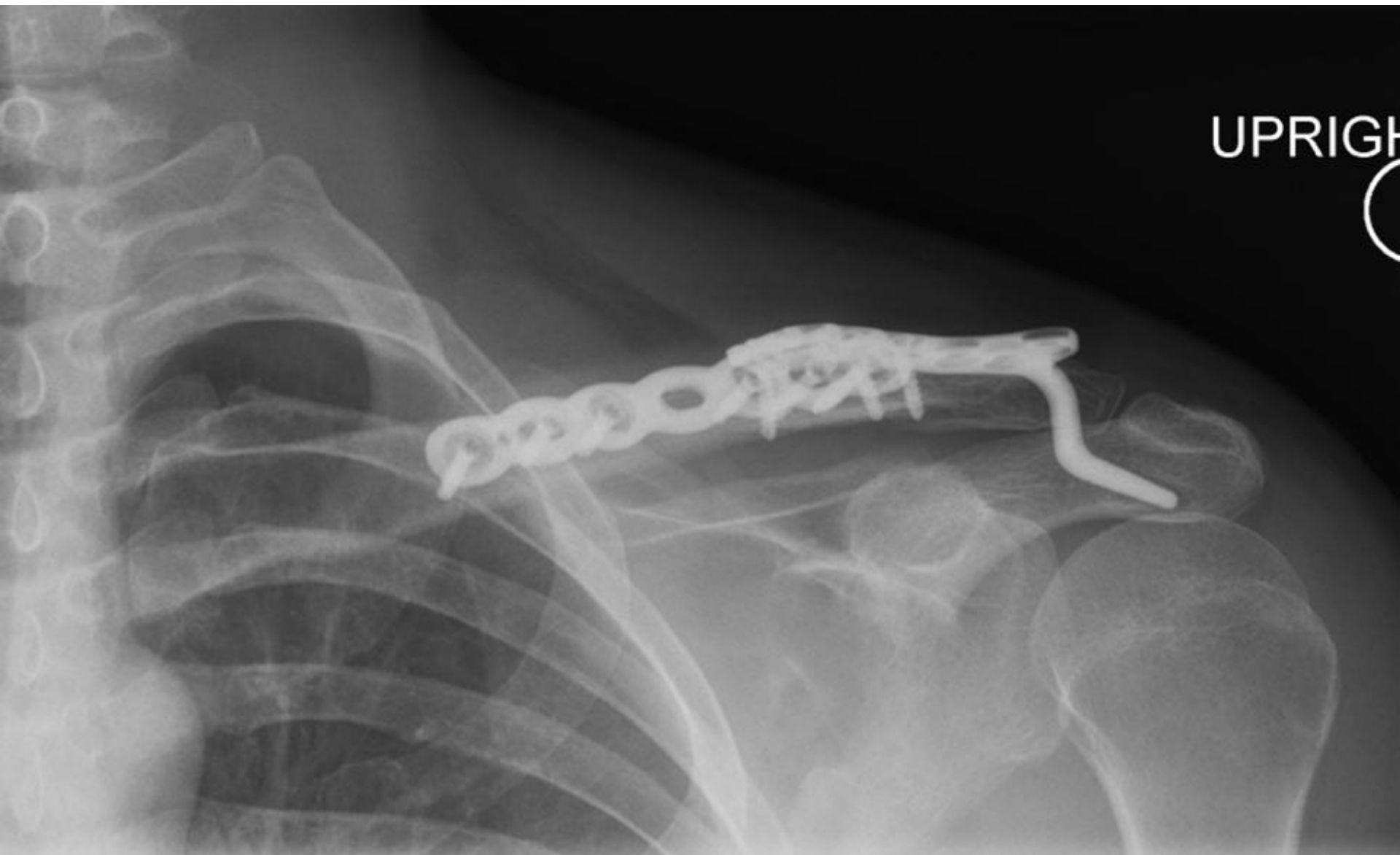

UPRIGHT

