

Approaches for Forefoot Fractures-Dislocations

David Shearer, MD, MPH

Associate Professor

Department of Orthopaedic Surgery

University of California, San Francisco

Disclosures

- None

Case: 19yo M skateboarding, multiple displaced metatarsal neck fractures



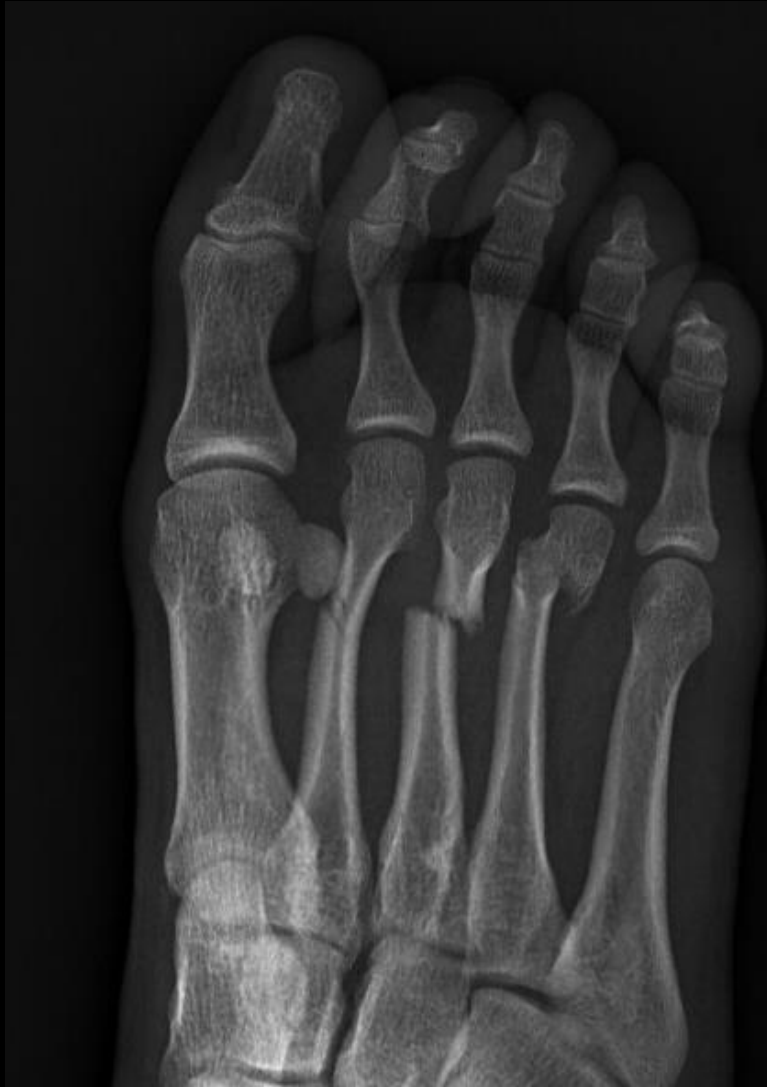

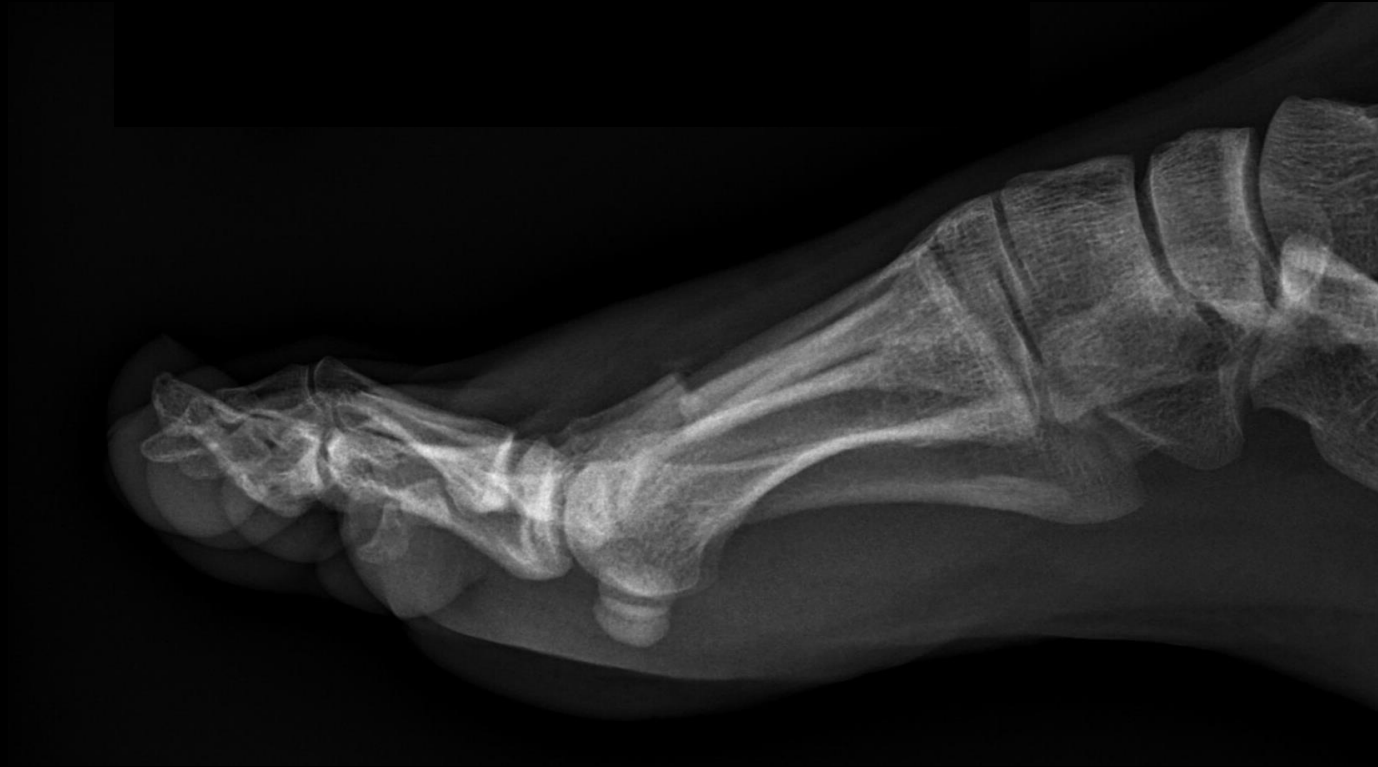

Goal: Retrograde pinning



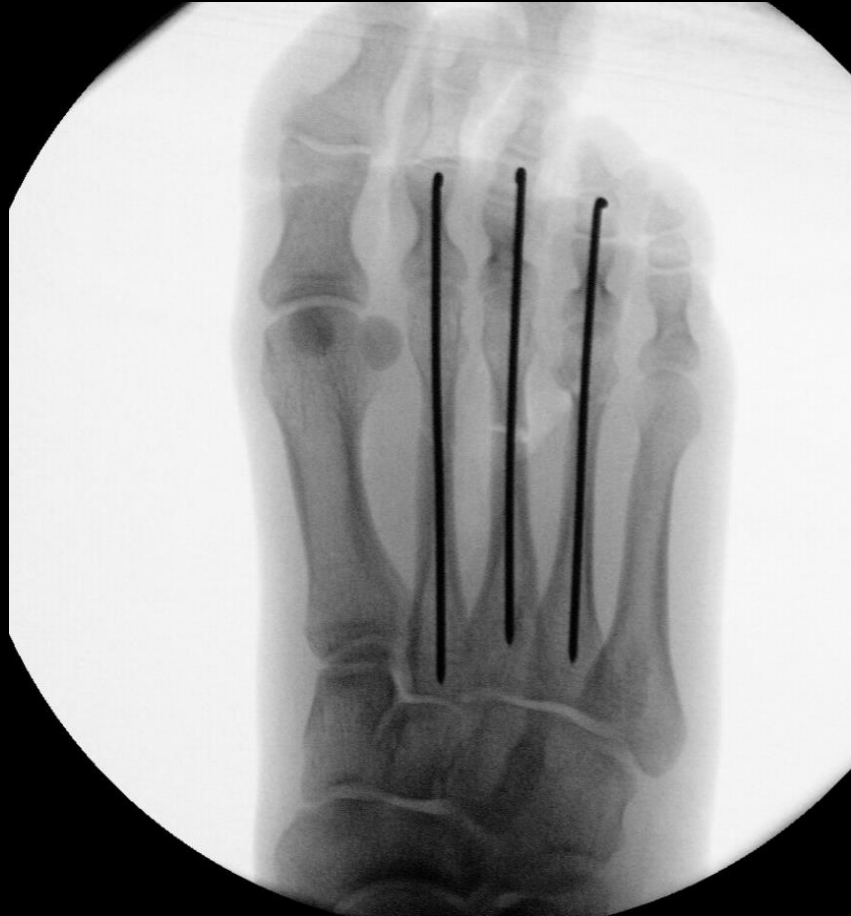

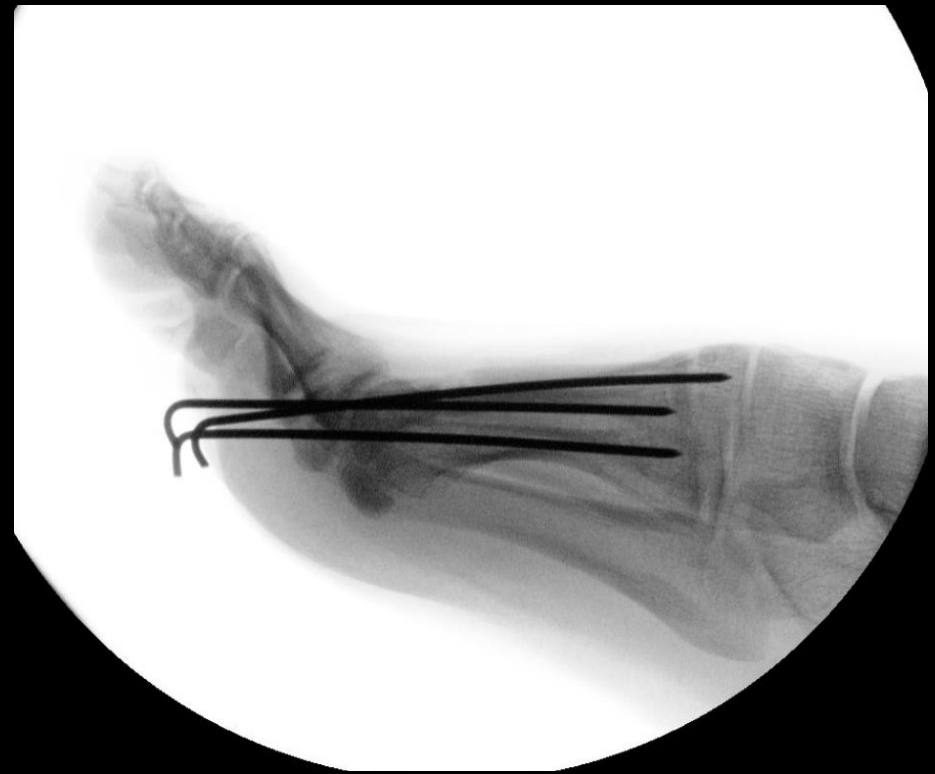

Tips for Metatarsal CRPP

1. Positioning
2. C-arm
3. Reduction
4. Approach

1. Positioning



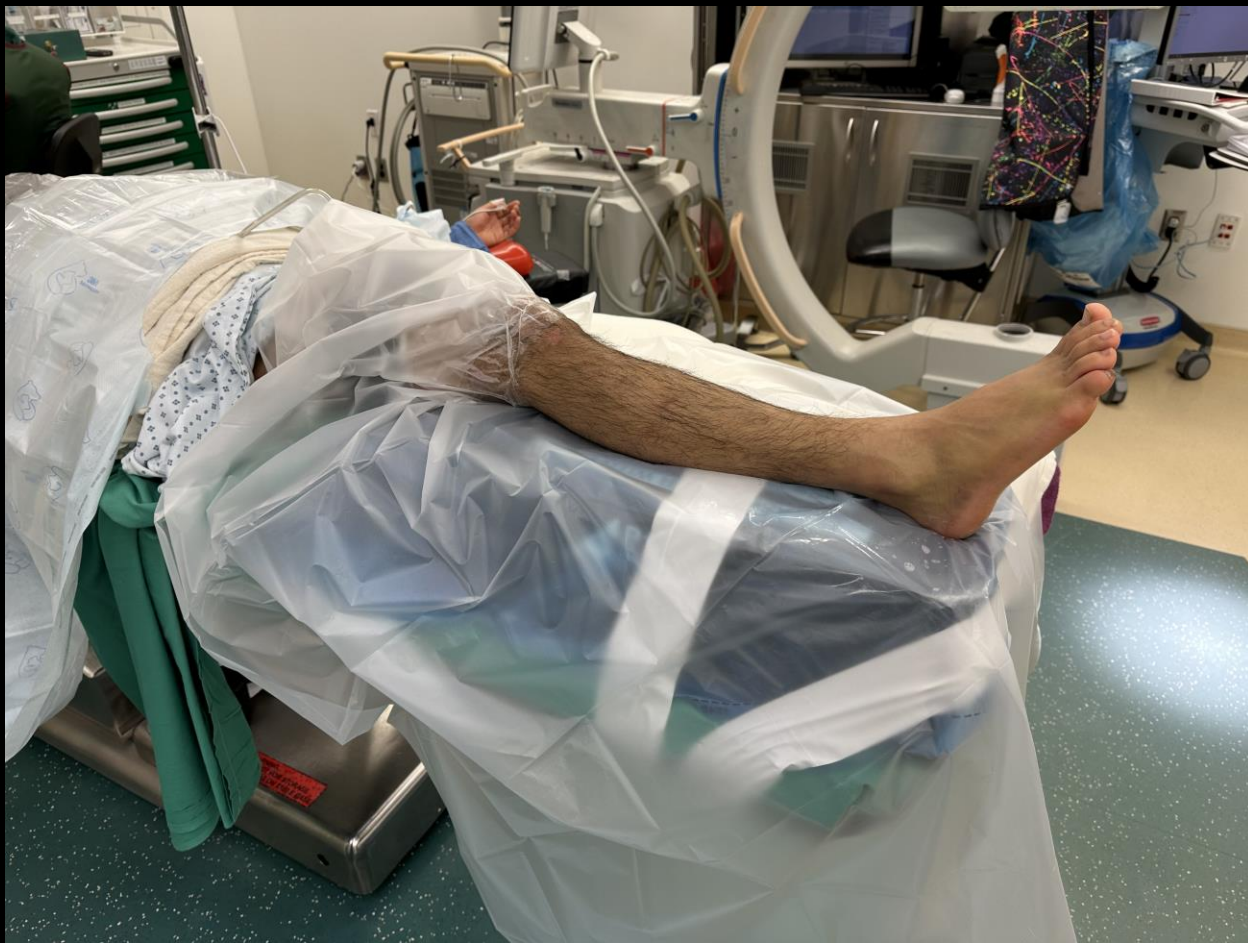

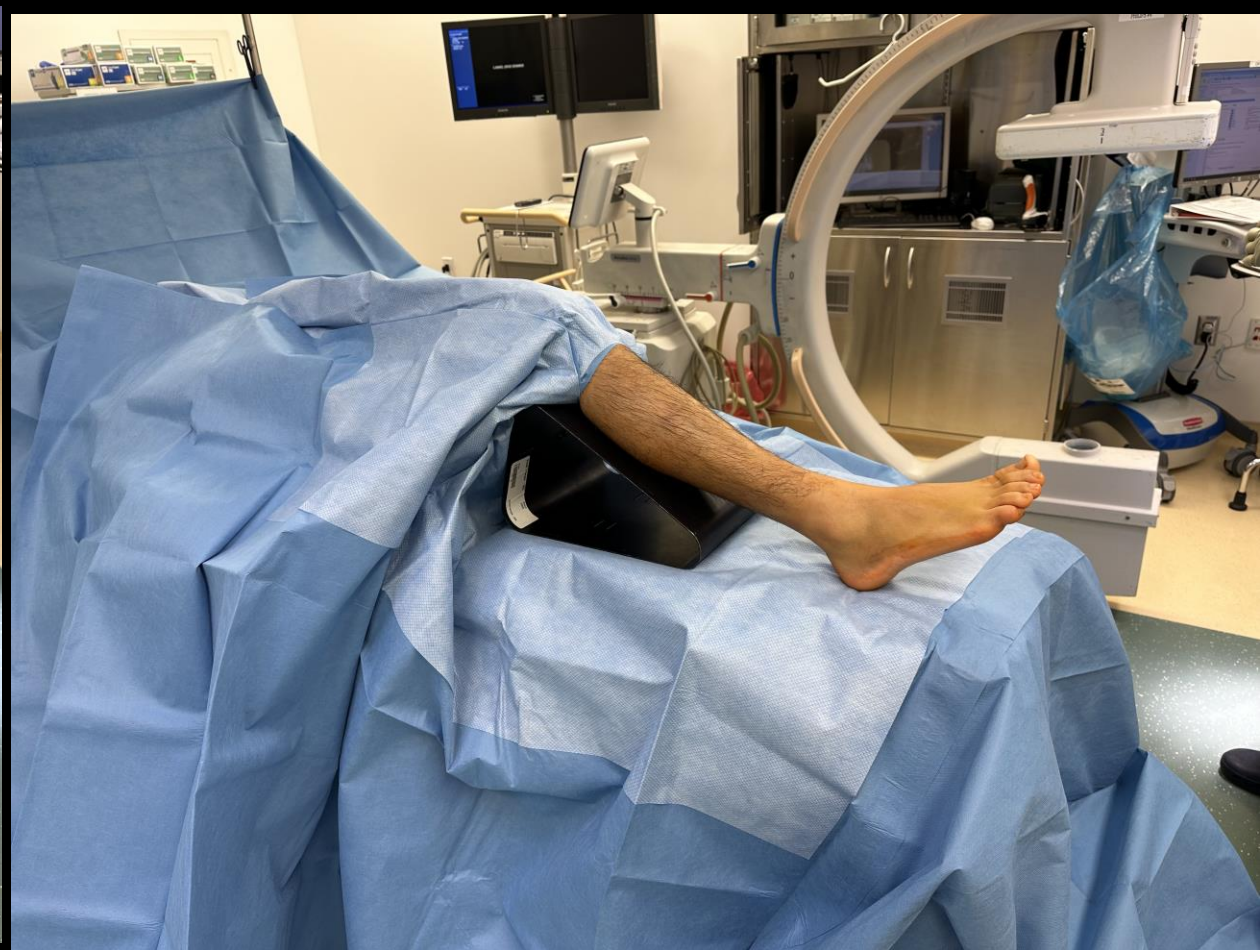

1. Positioning



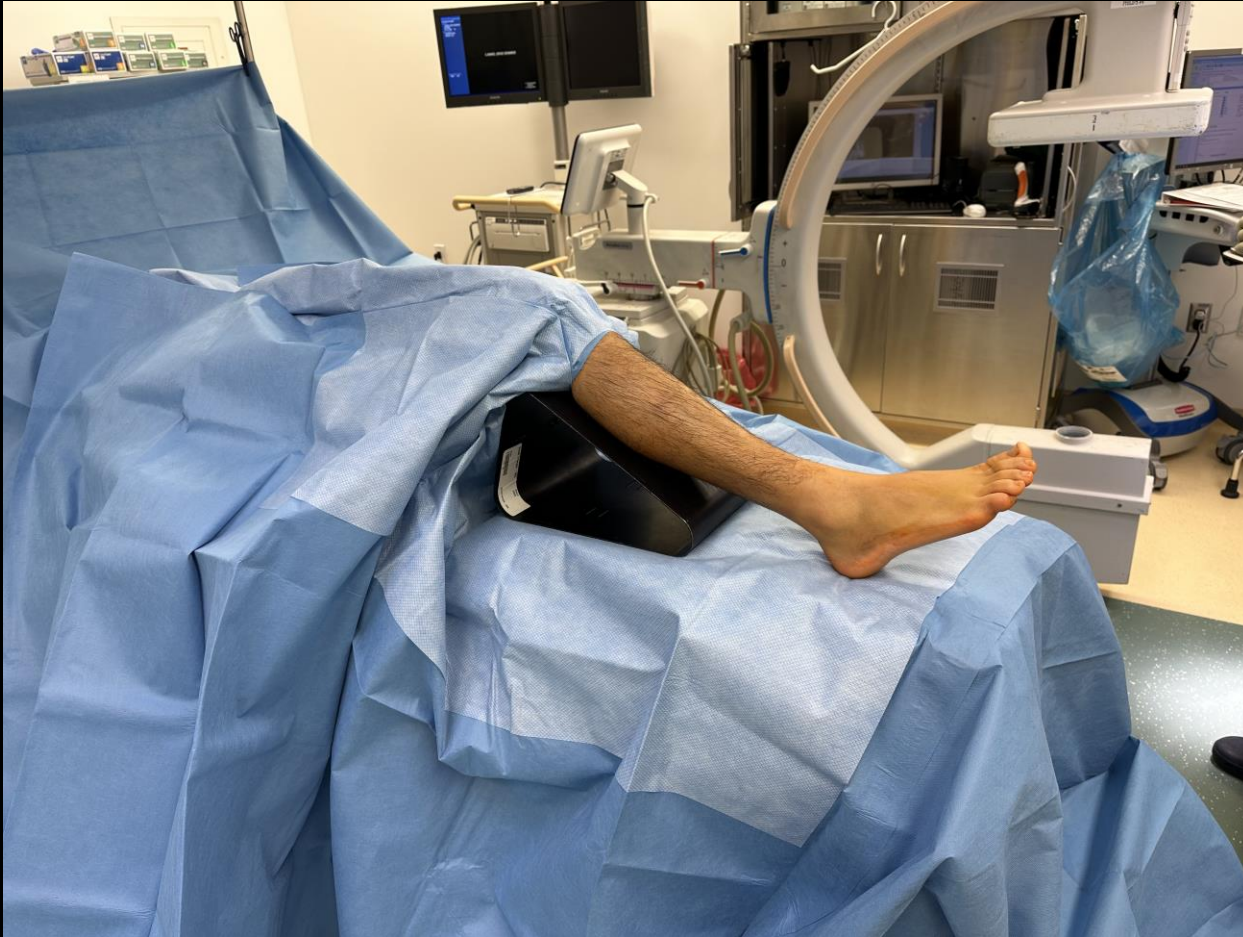

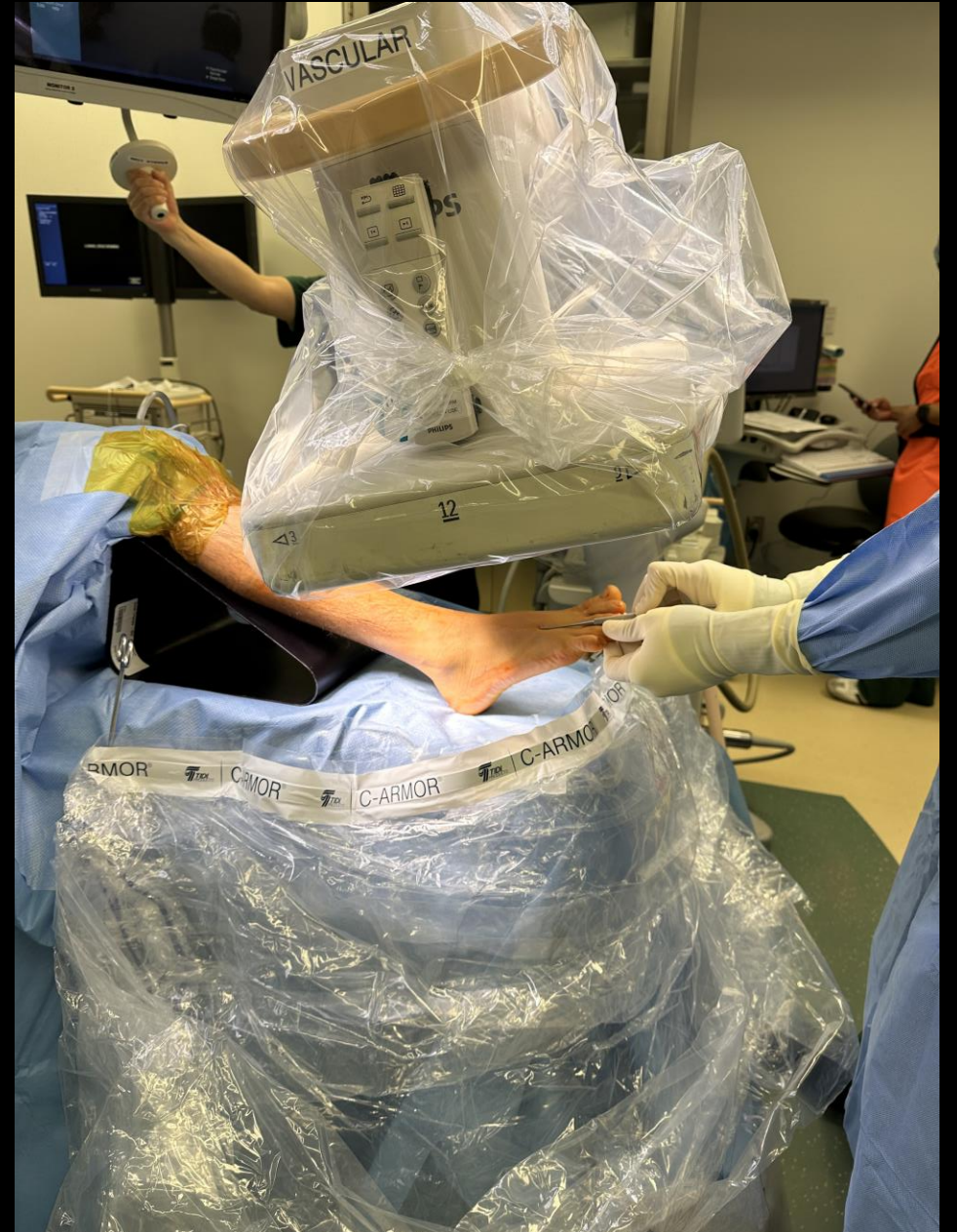

2. C-arm



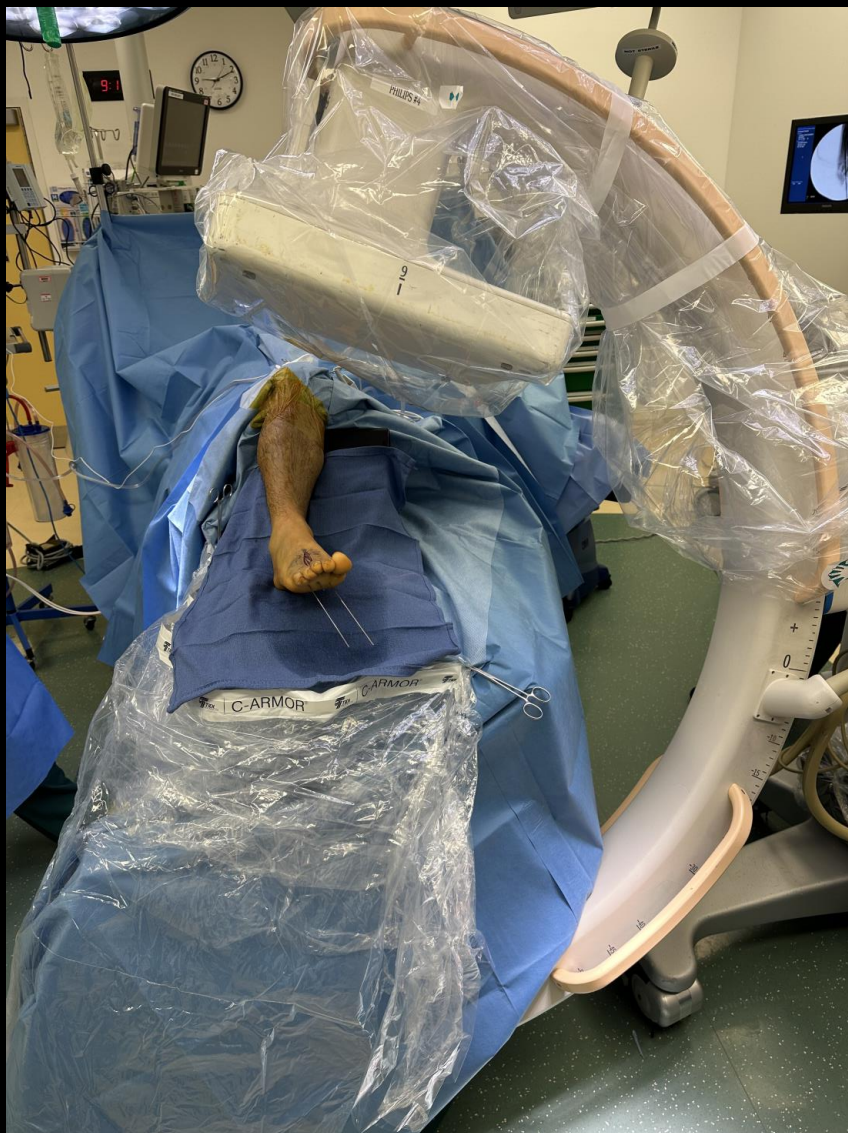

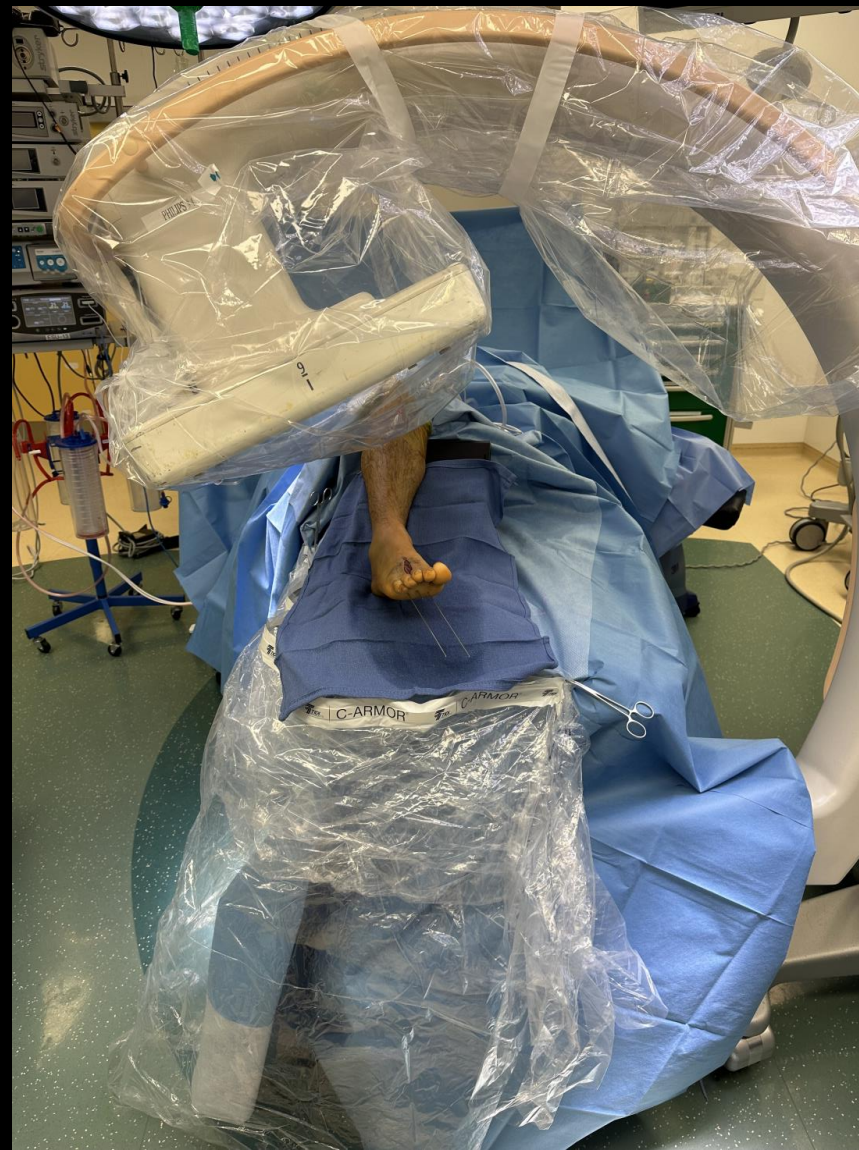

True Lateral



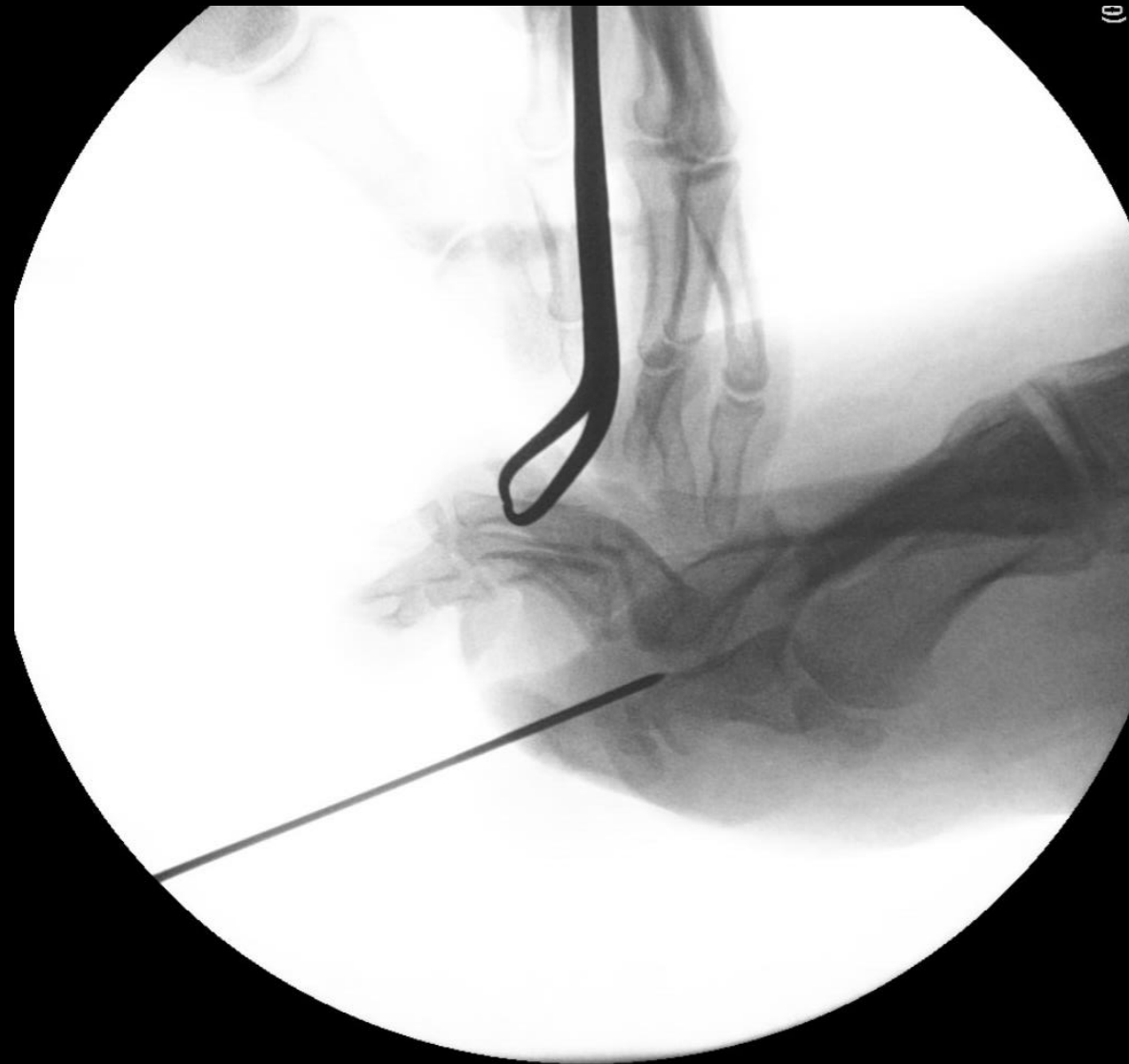

2. C-arm











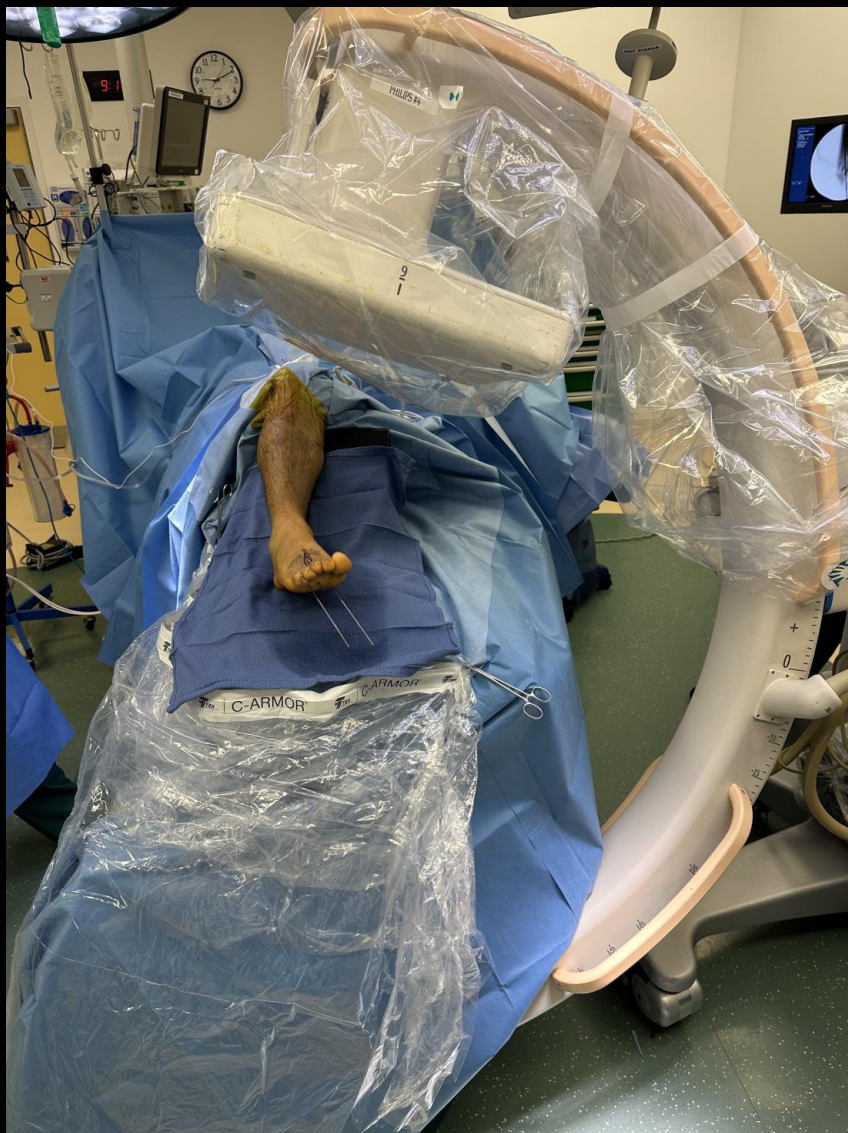

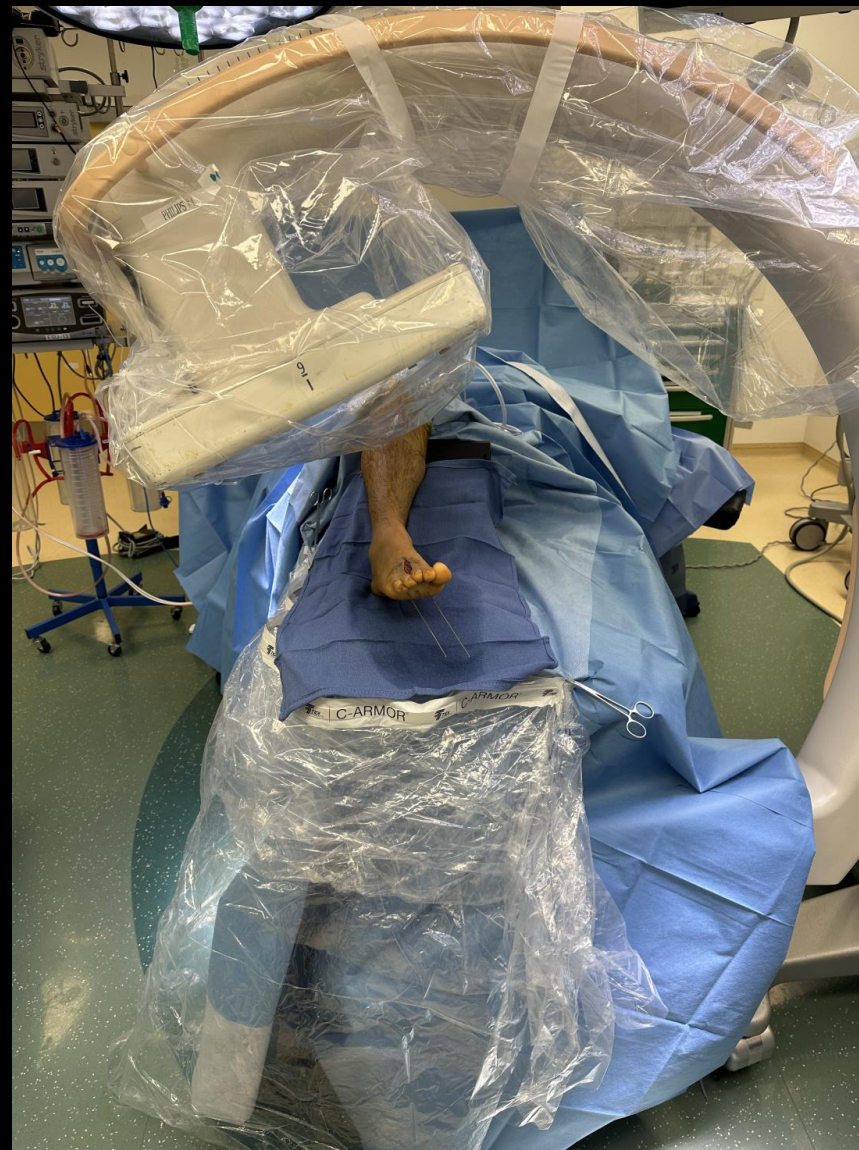

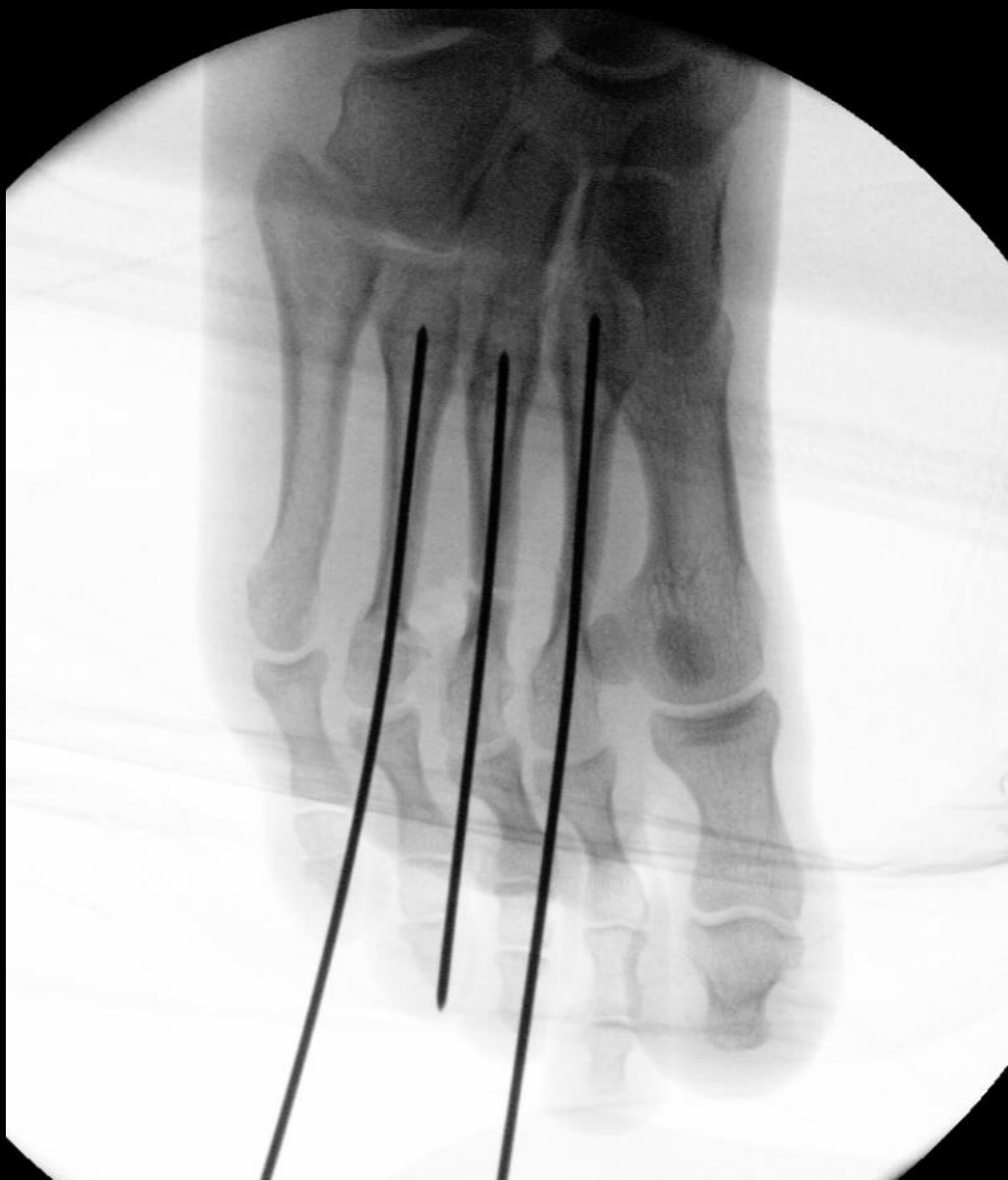

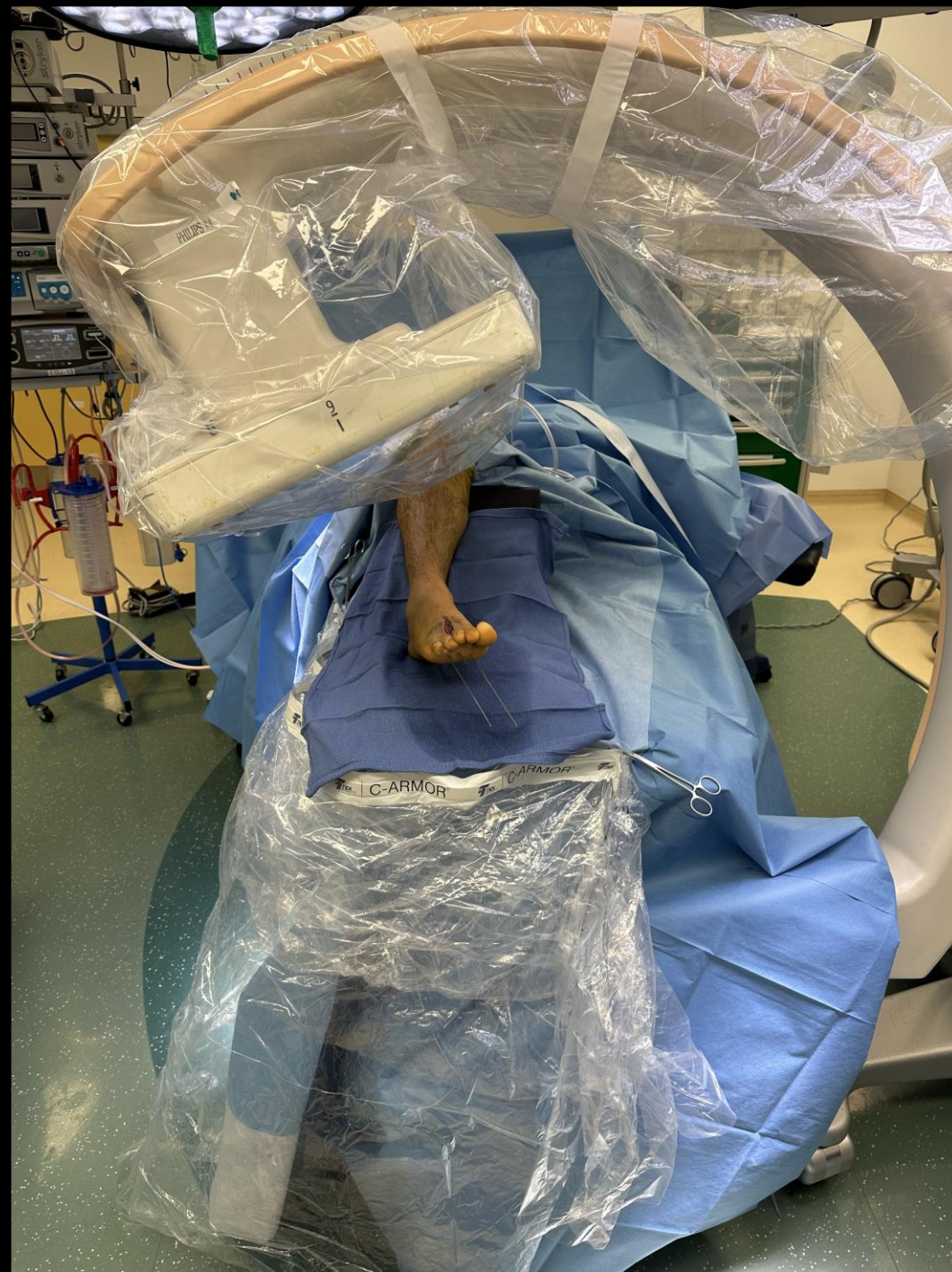



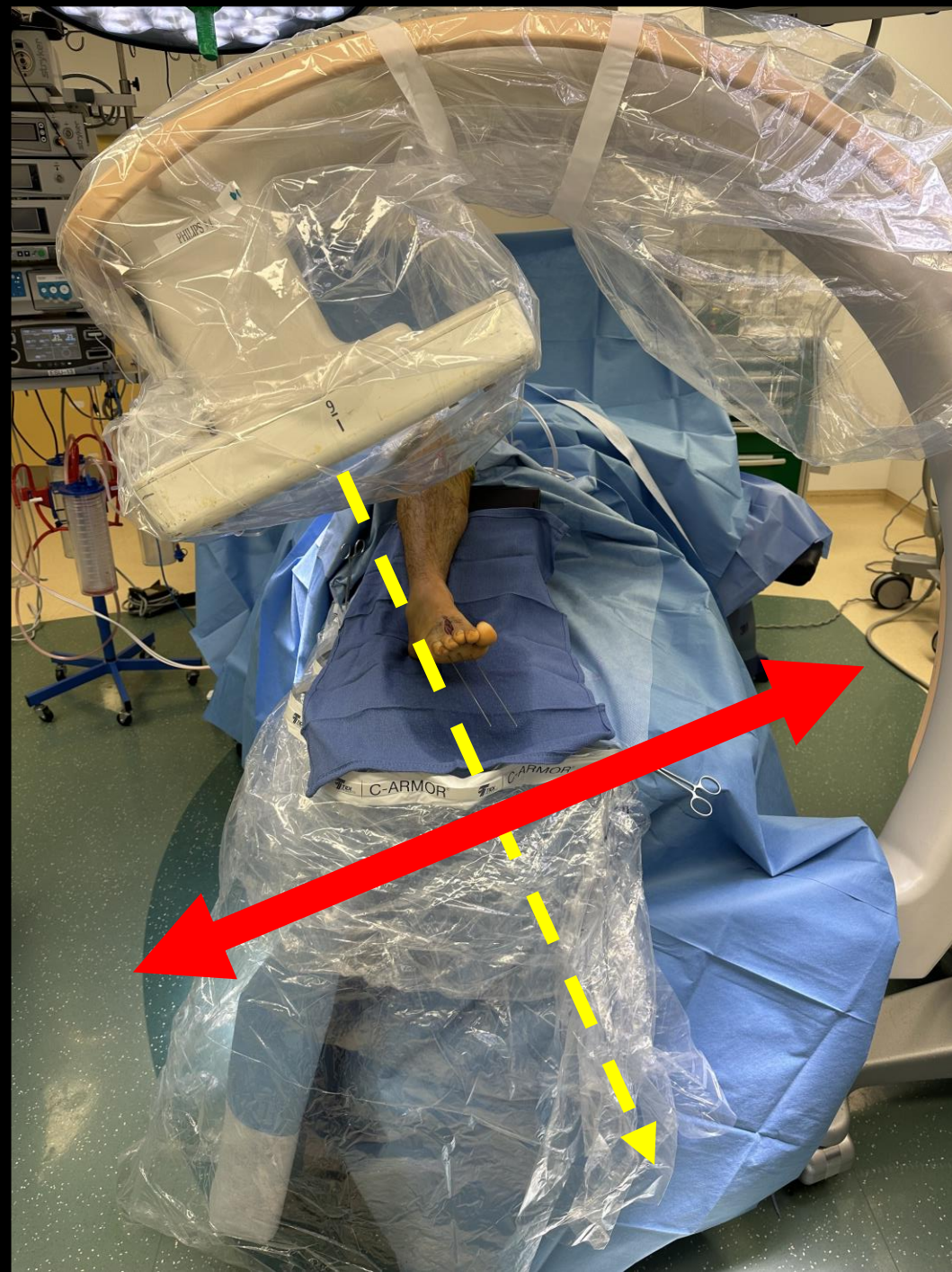

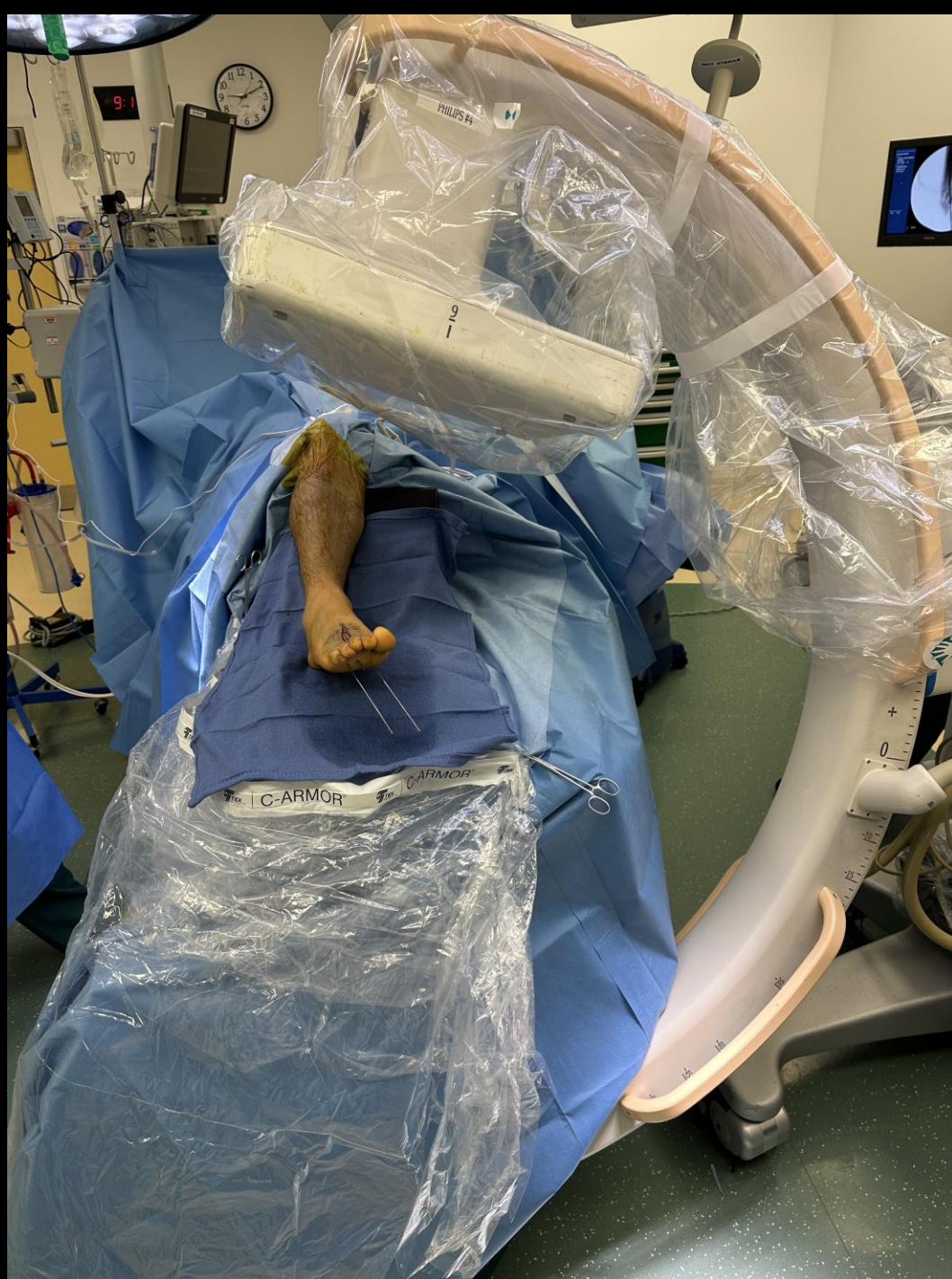

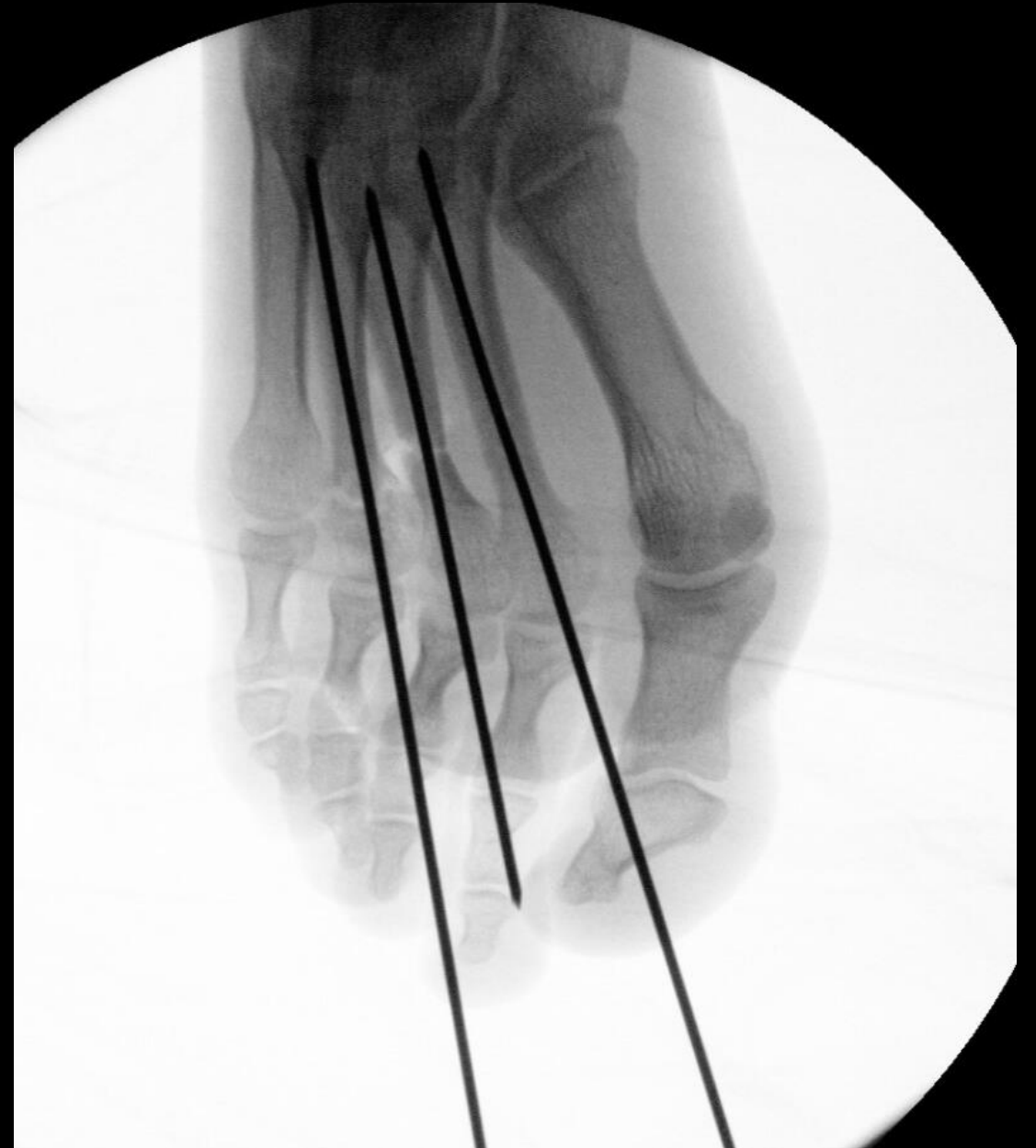

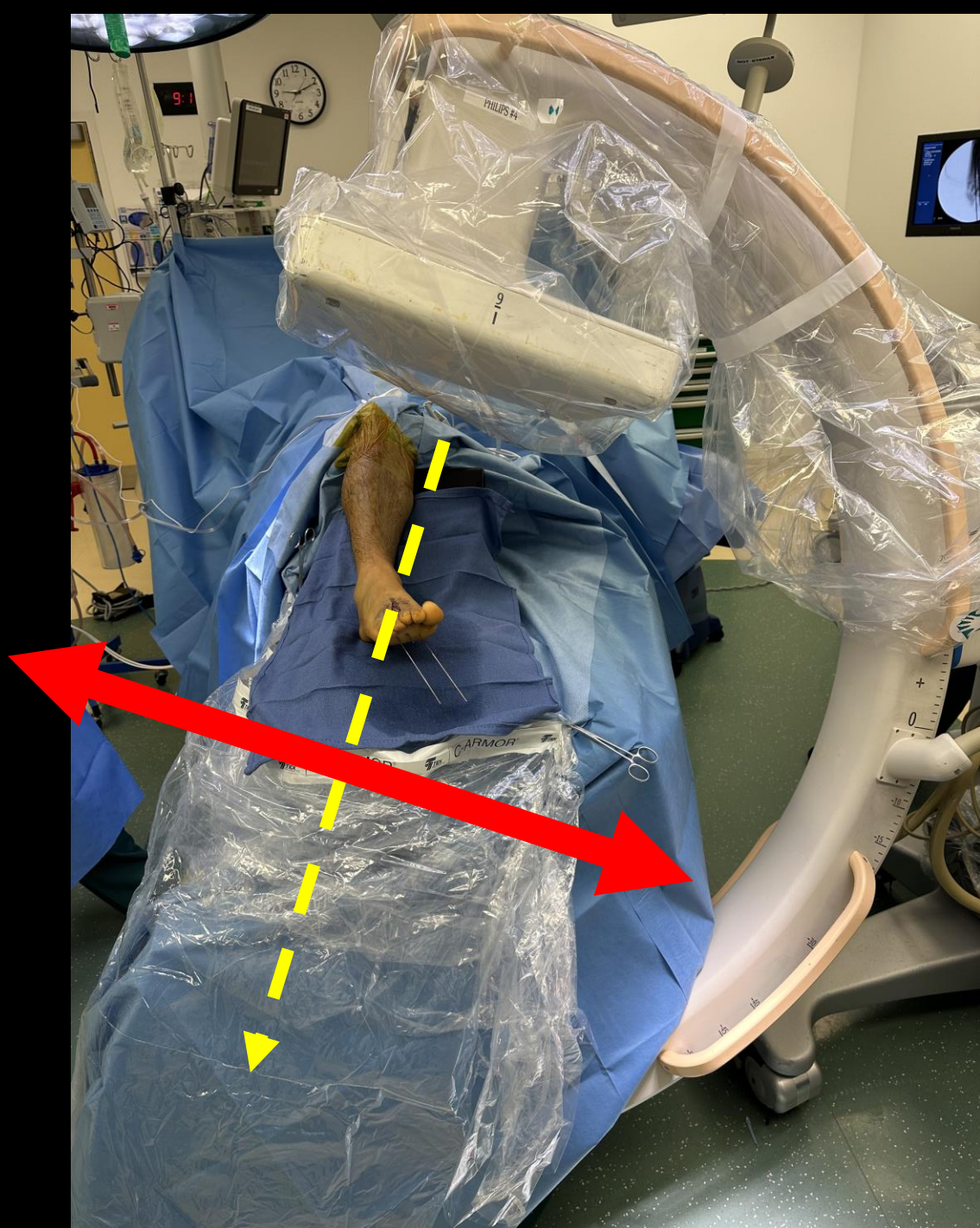

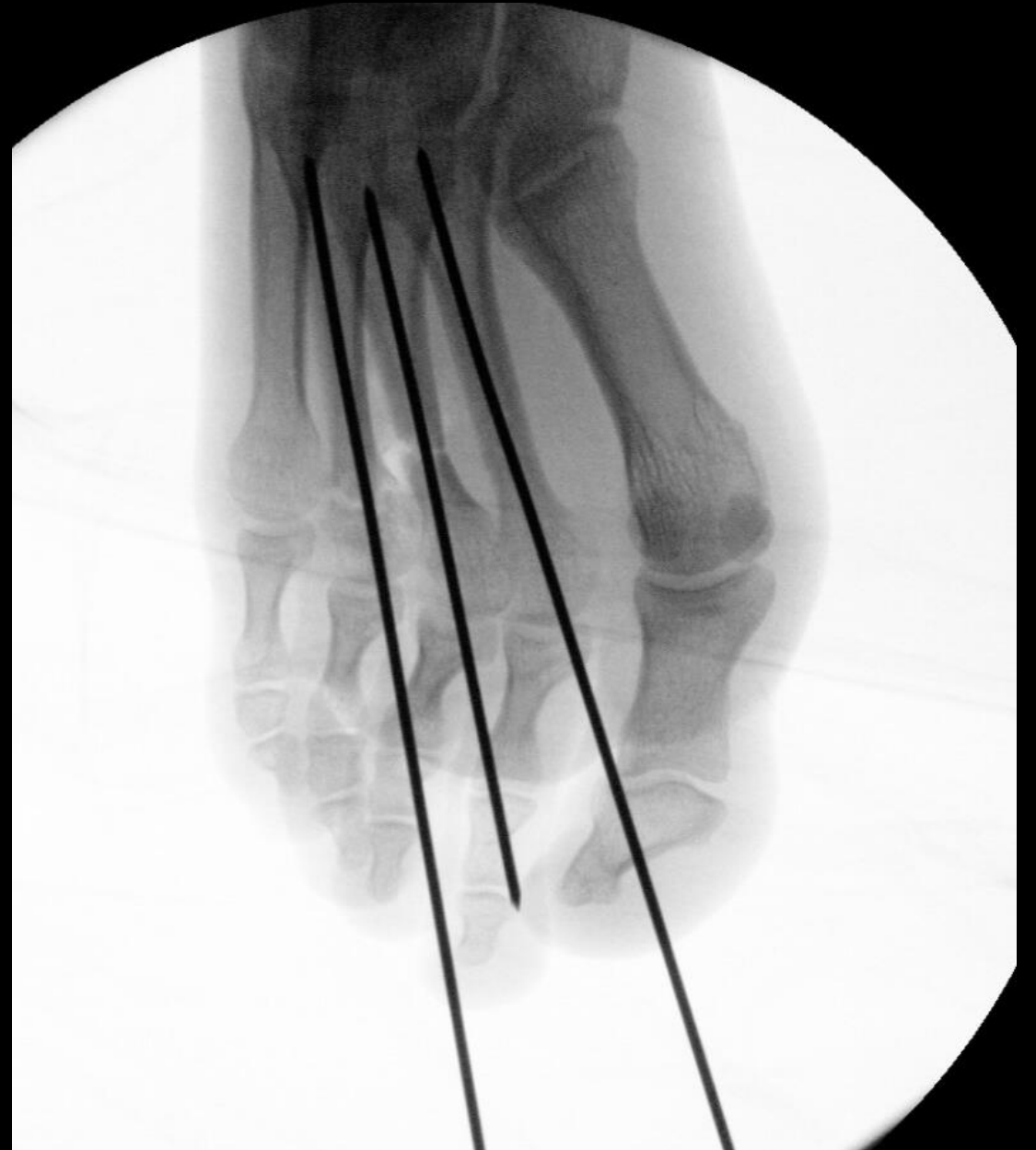

3. Reduction



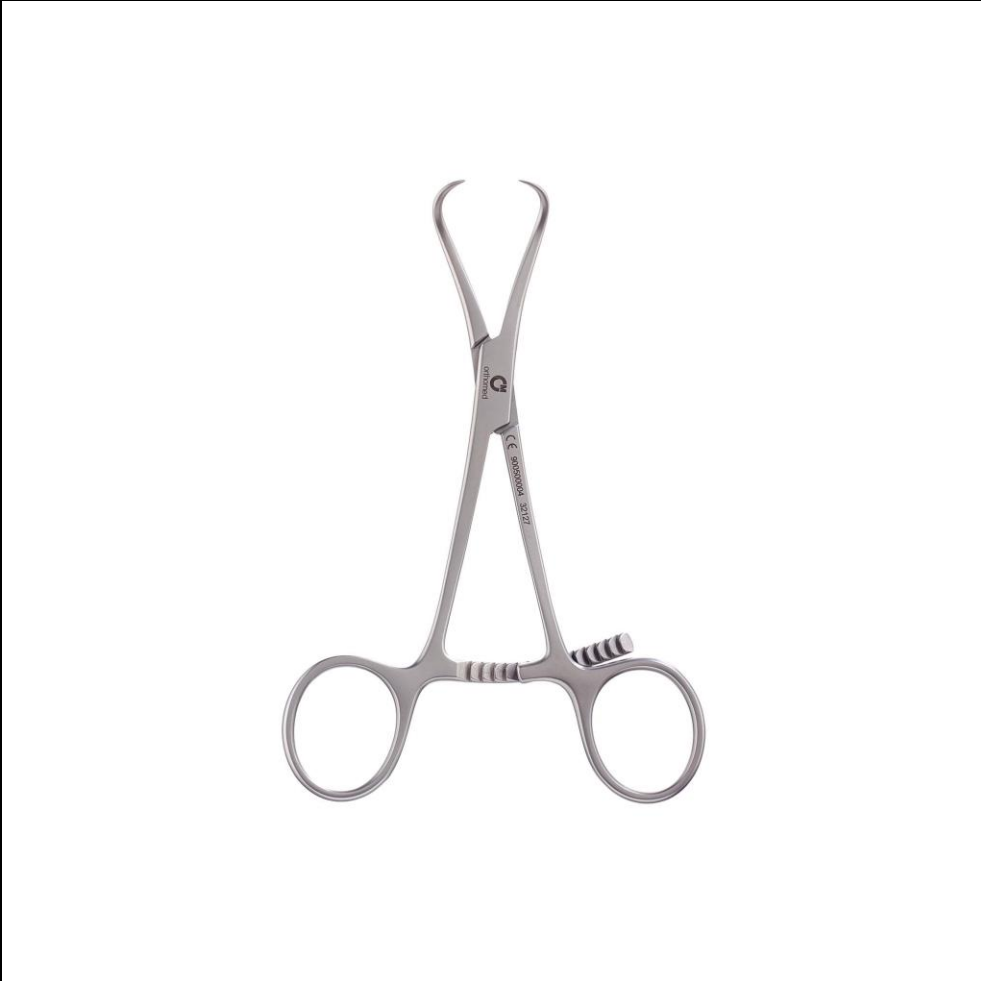

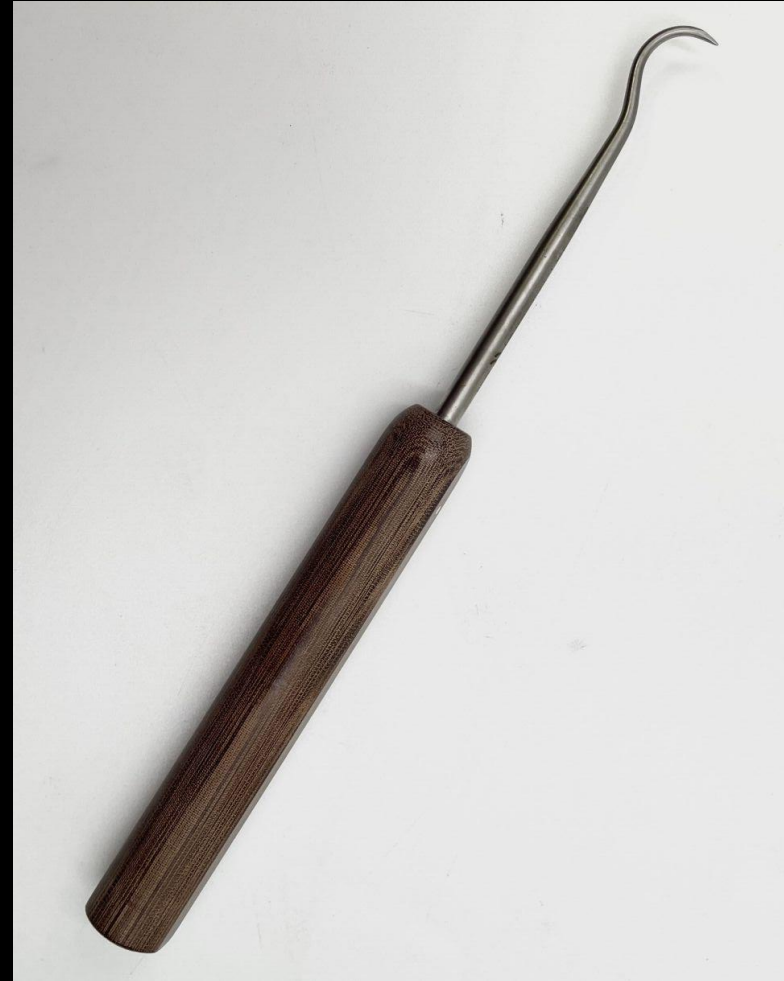

3. Reduction: Percutaneous



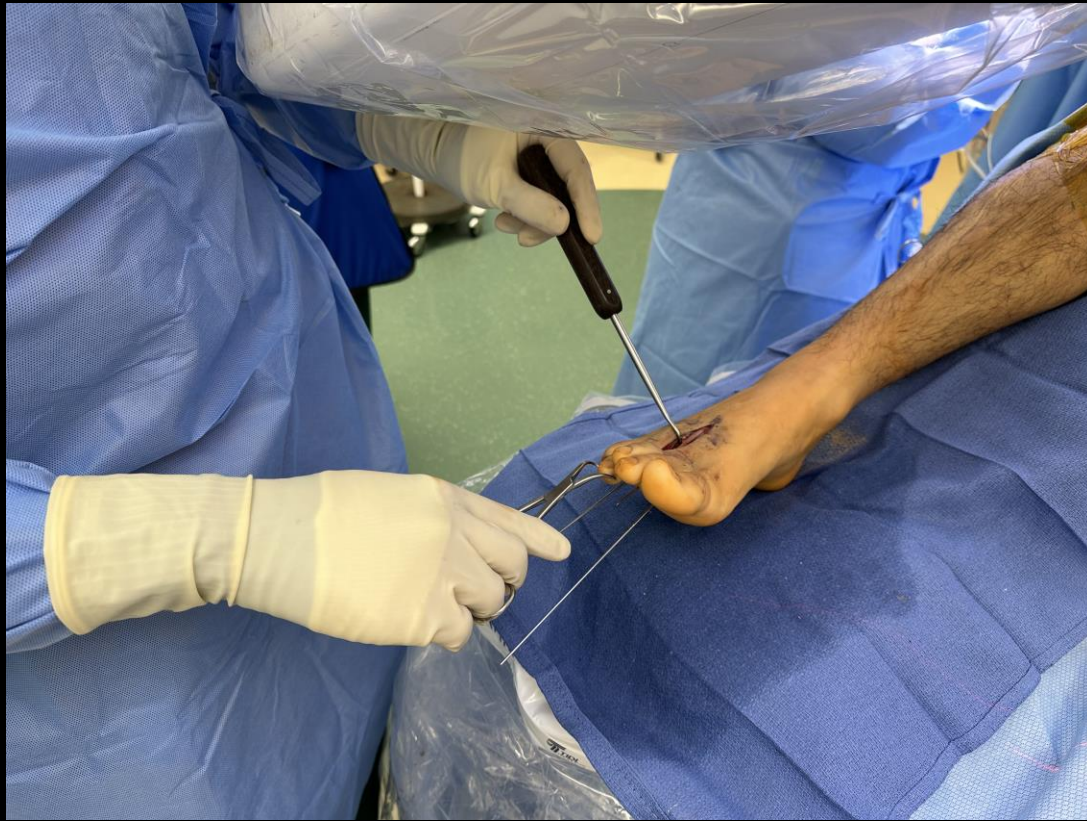

a)



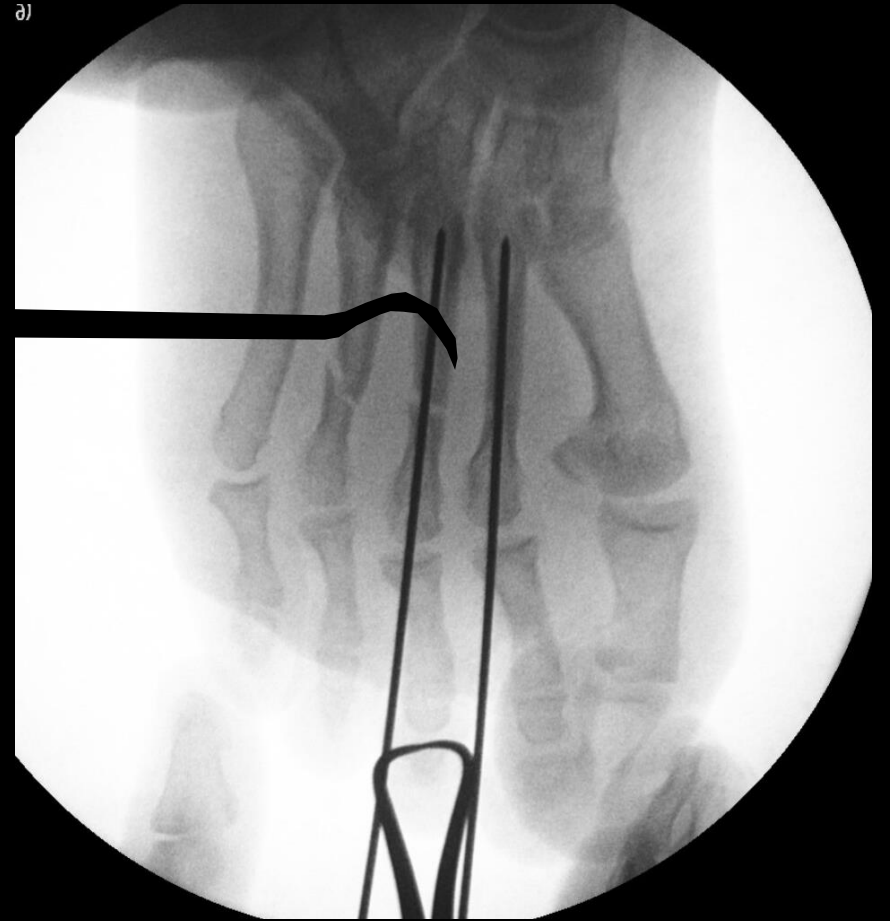

3. Reduction: Percutaneous



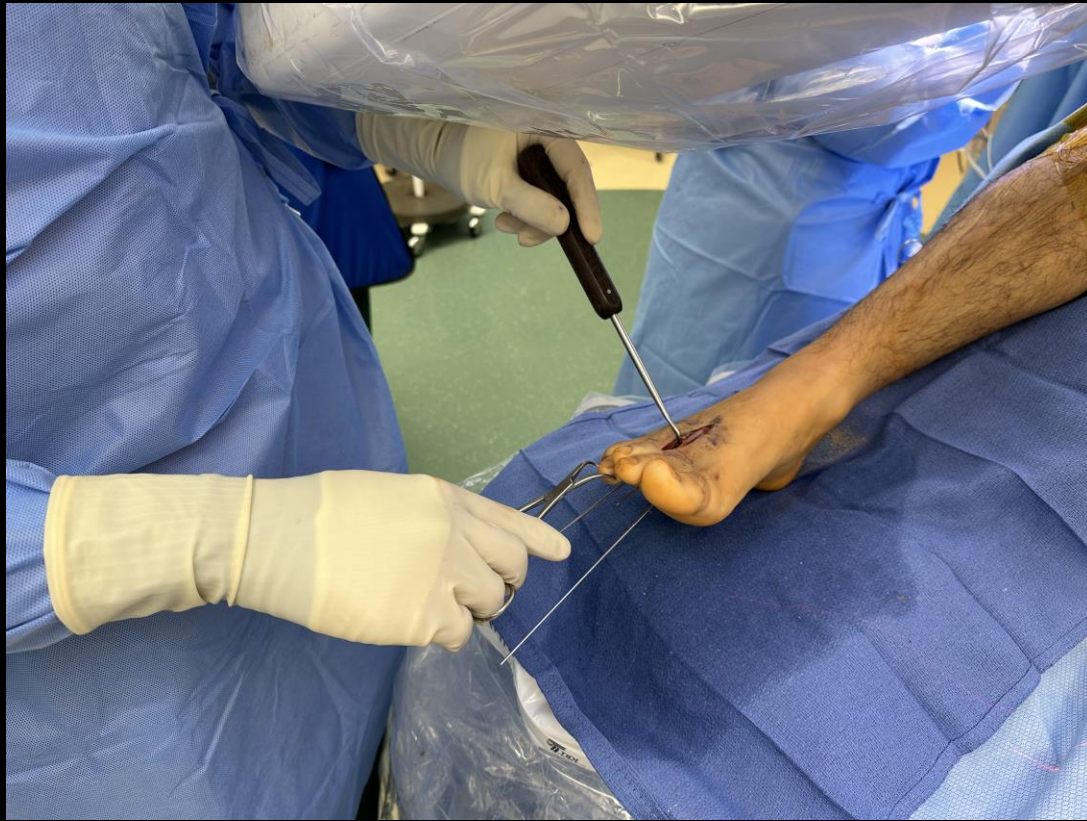

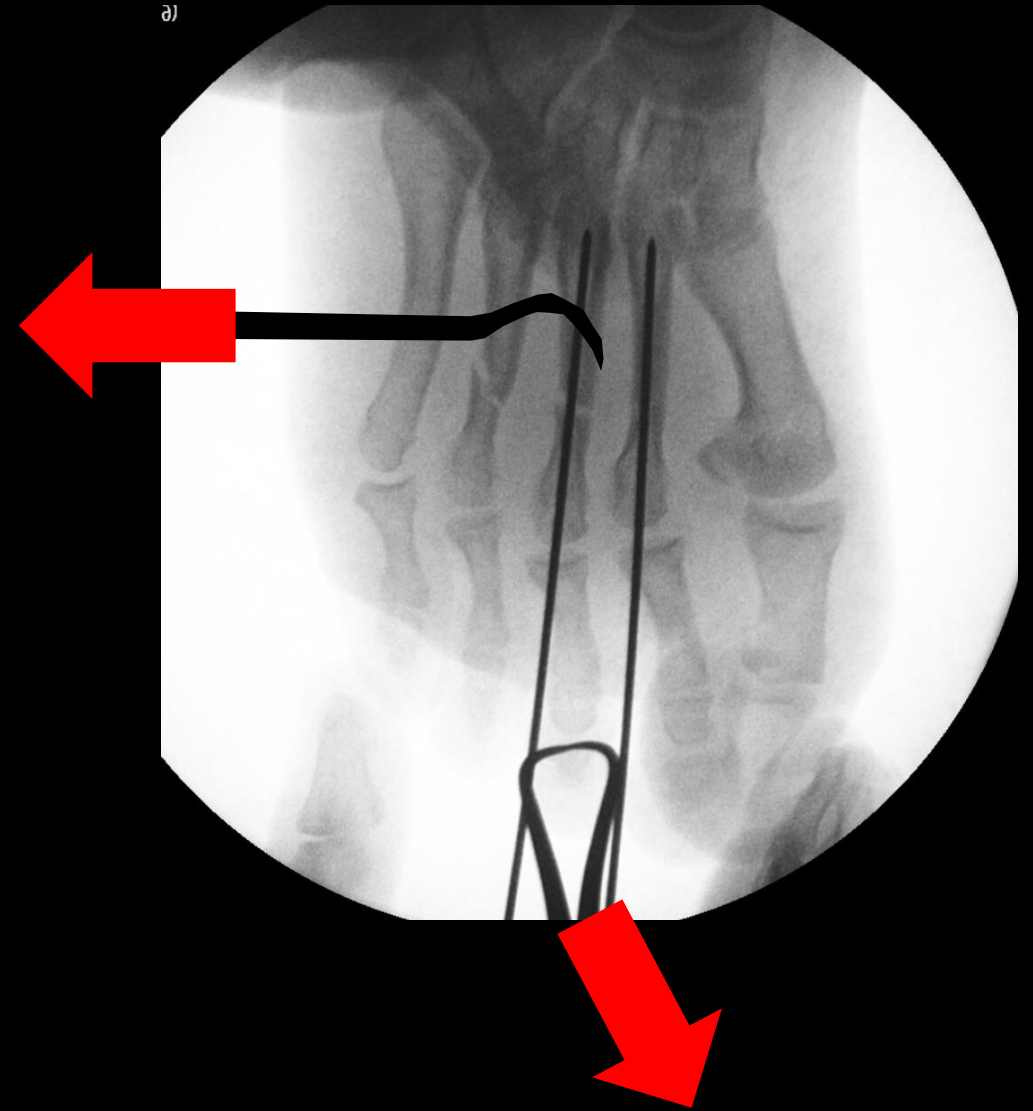

4. Reduction: Open



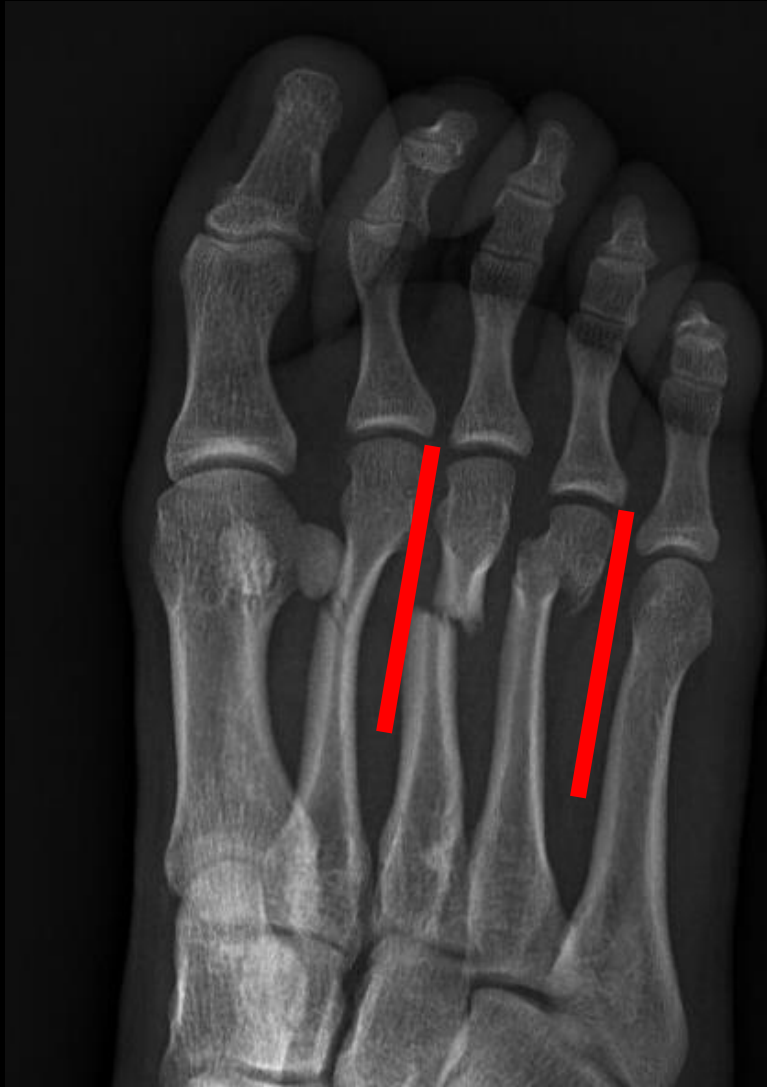

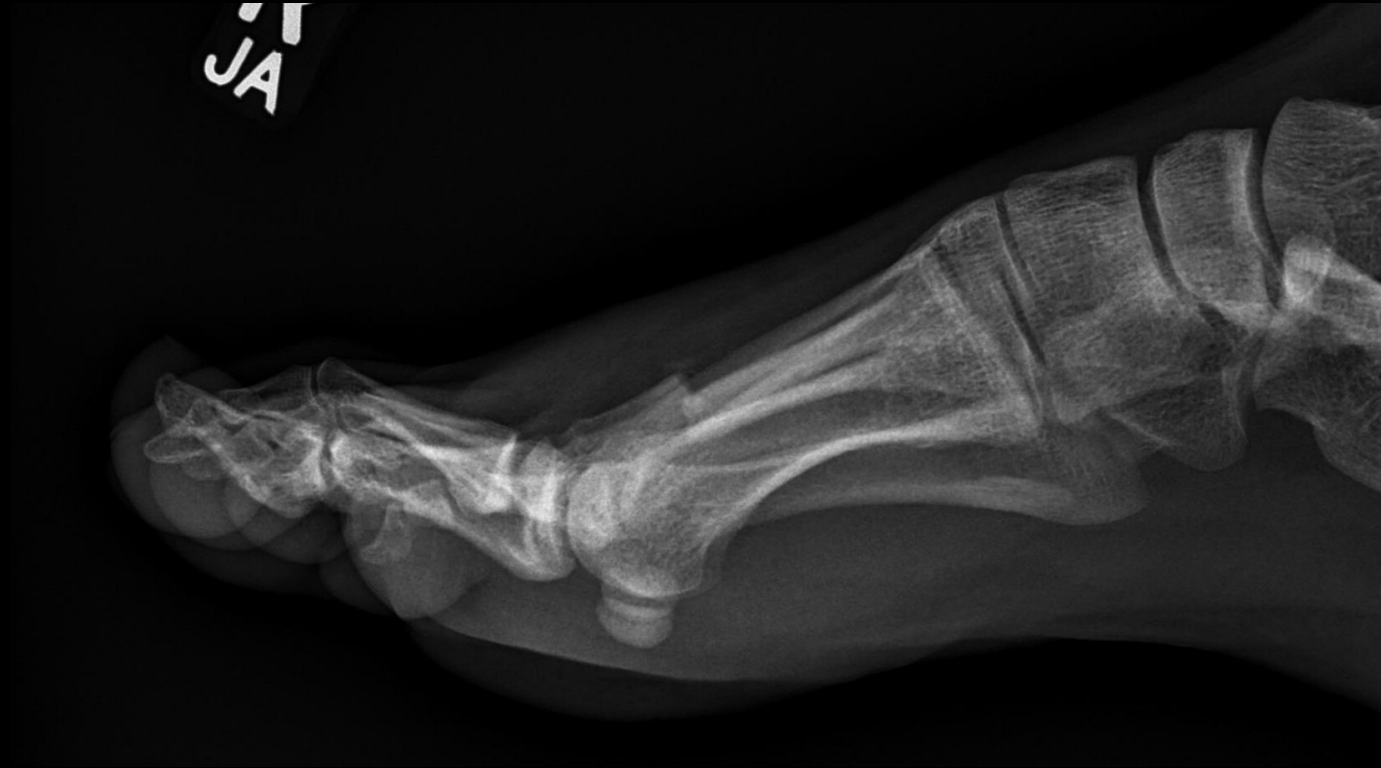

4. Reduction: Open





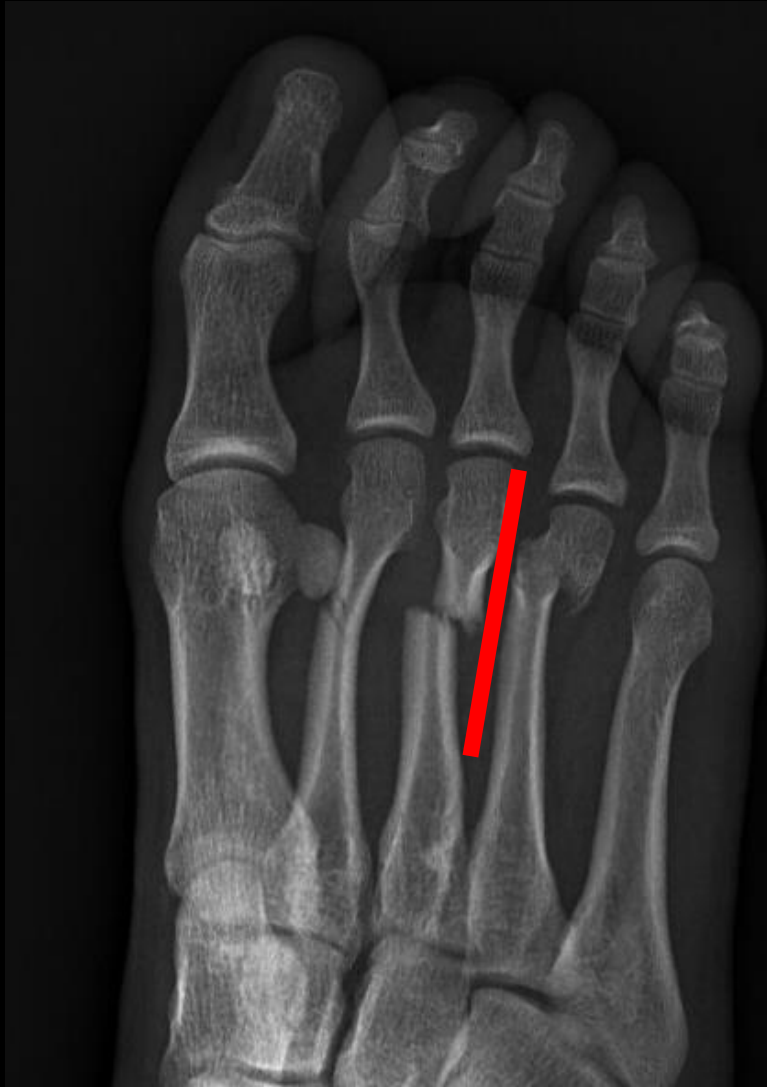

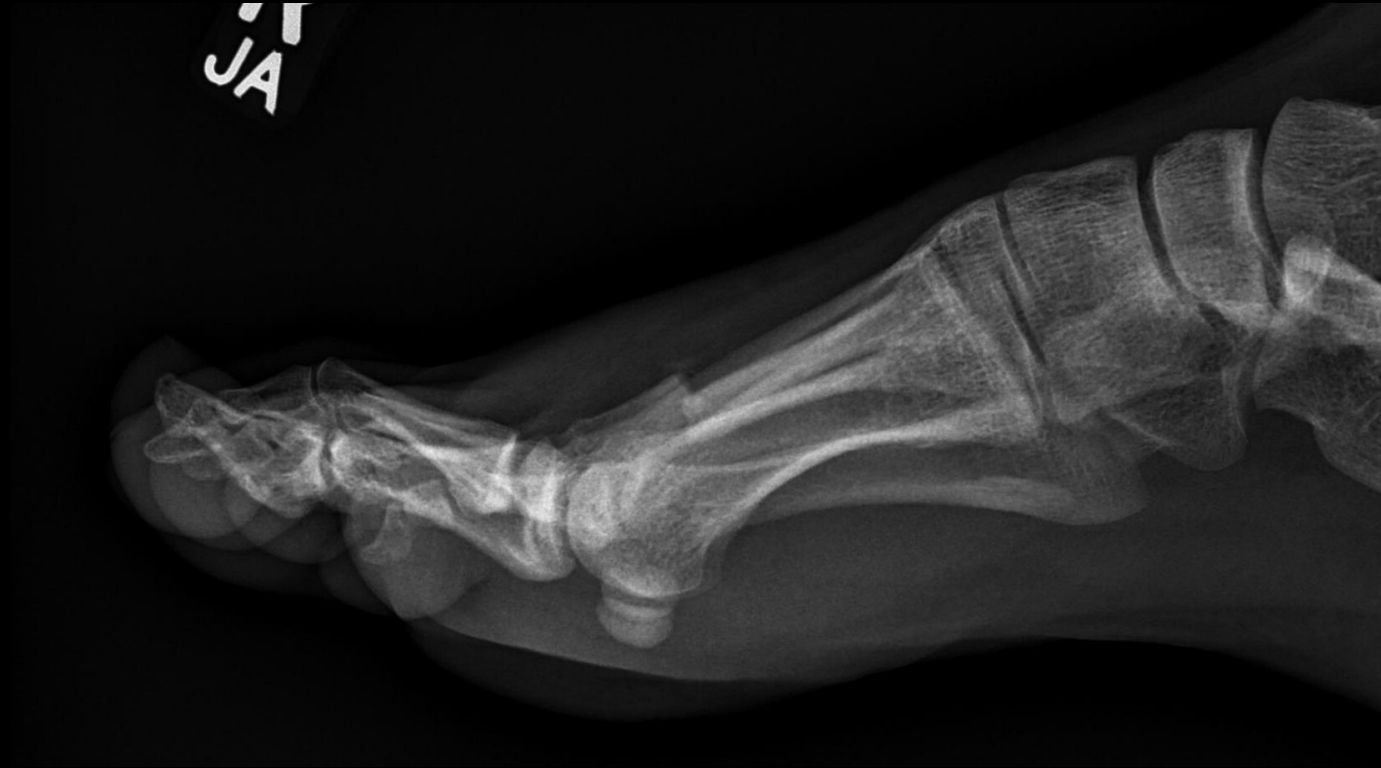

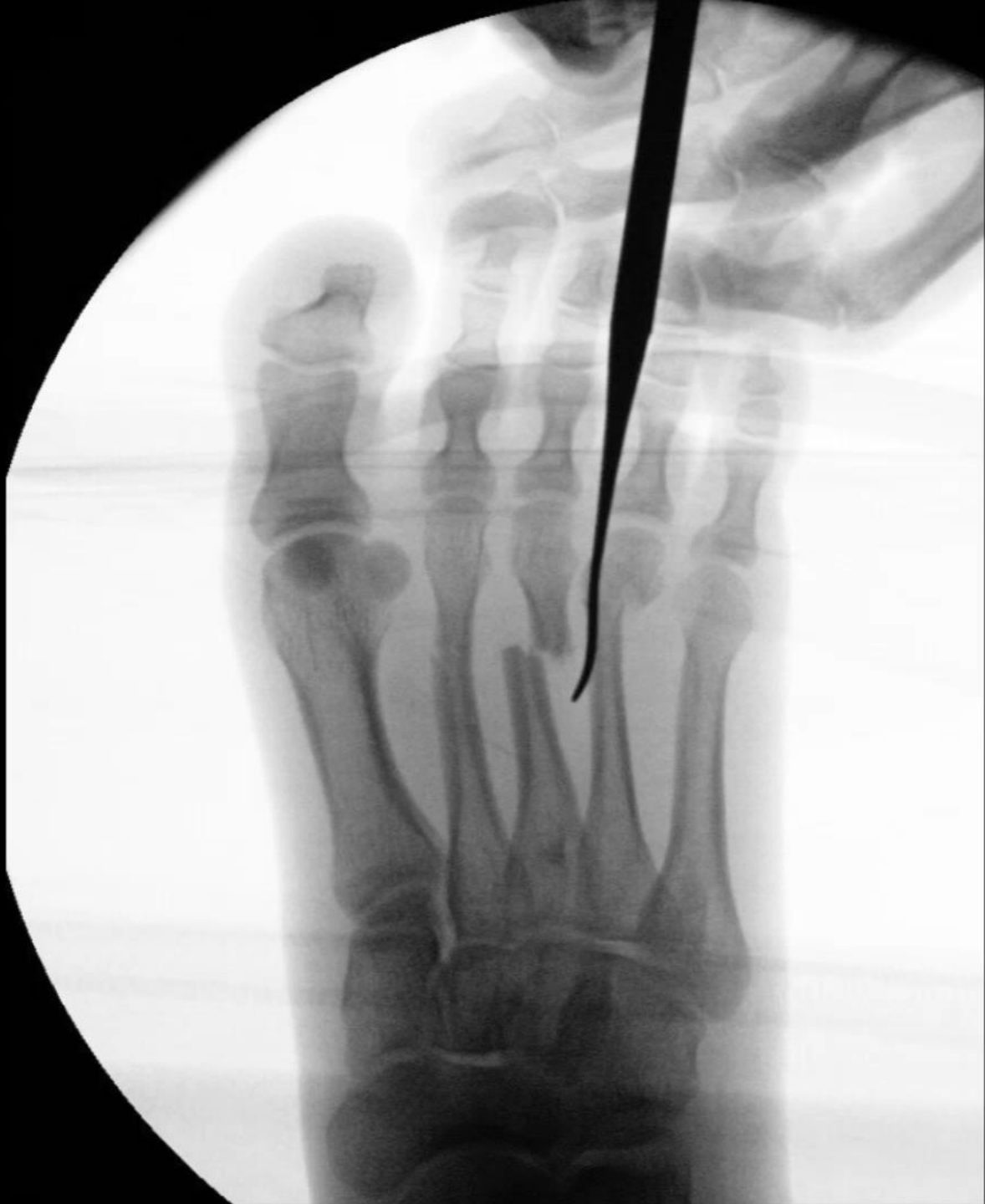

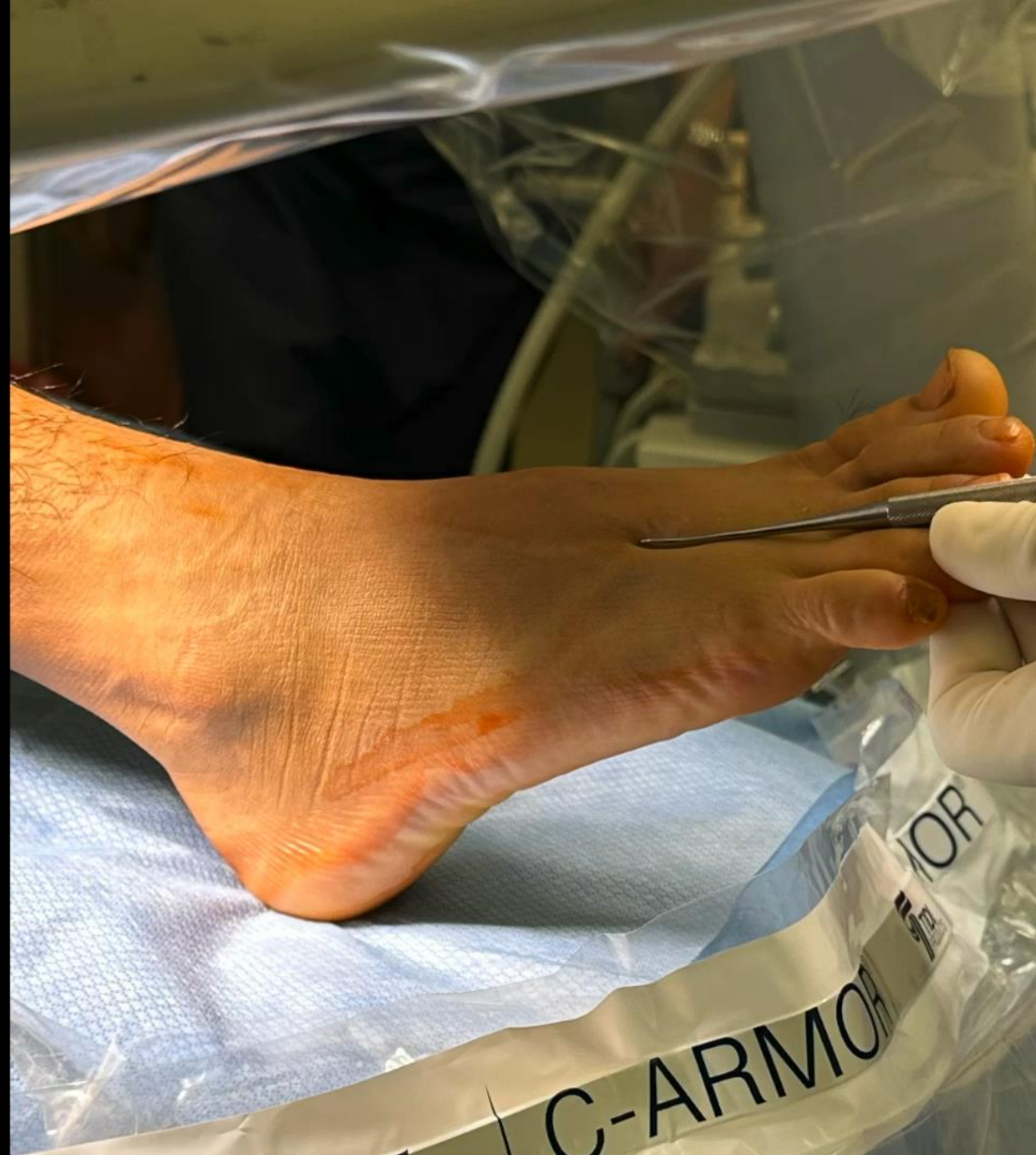

Thank you!

- Abhinav Janghala
- Edgar Garcia-Lopez
- Angel Xiao