

Anterior and Posterior Approaches Pelvis

Amir Matityahu, MD
Director of Pelvic and Acetabular
Trauma and Reconstruction

Orthopaedic Trauma Institute
UCSF + SAN FRANCISCO GENERAL HOSPITAL

- 38 y/o MCA
- Lacerated liver and spleen
- Expl. lap.

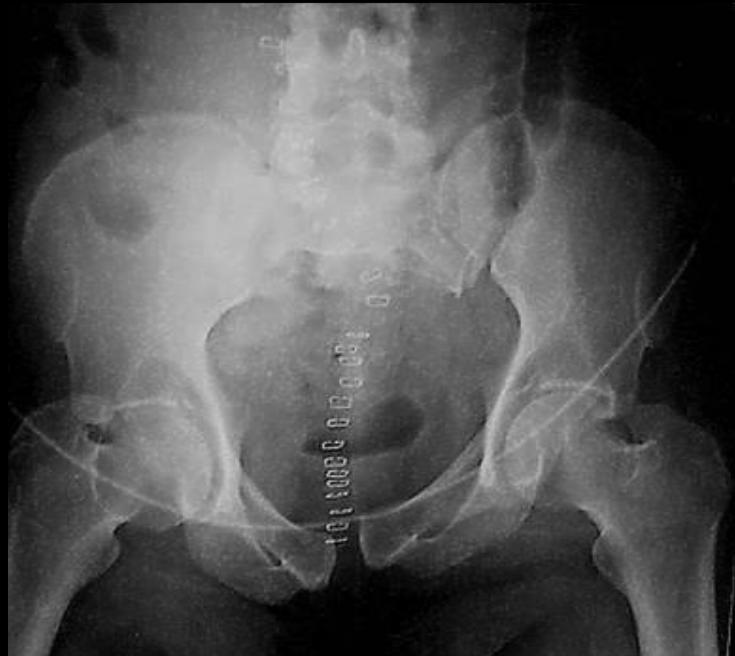

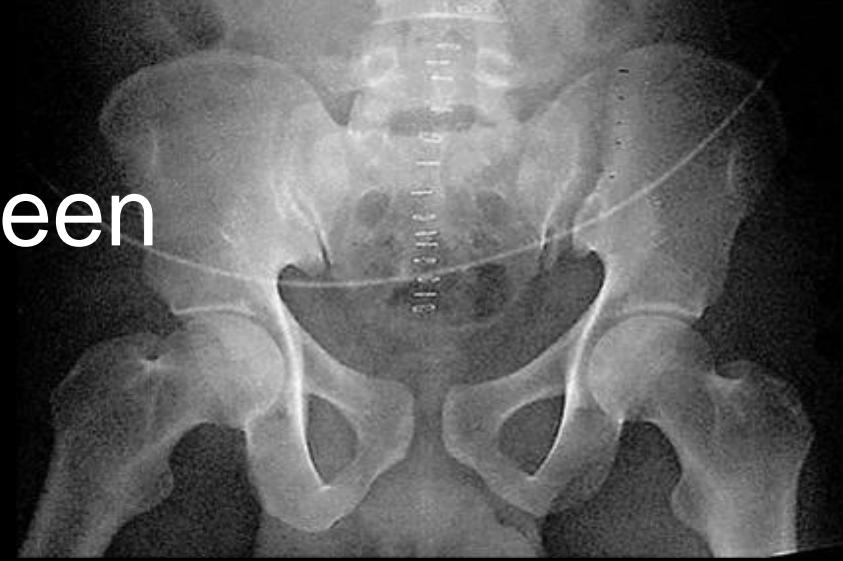

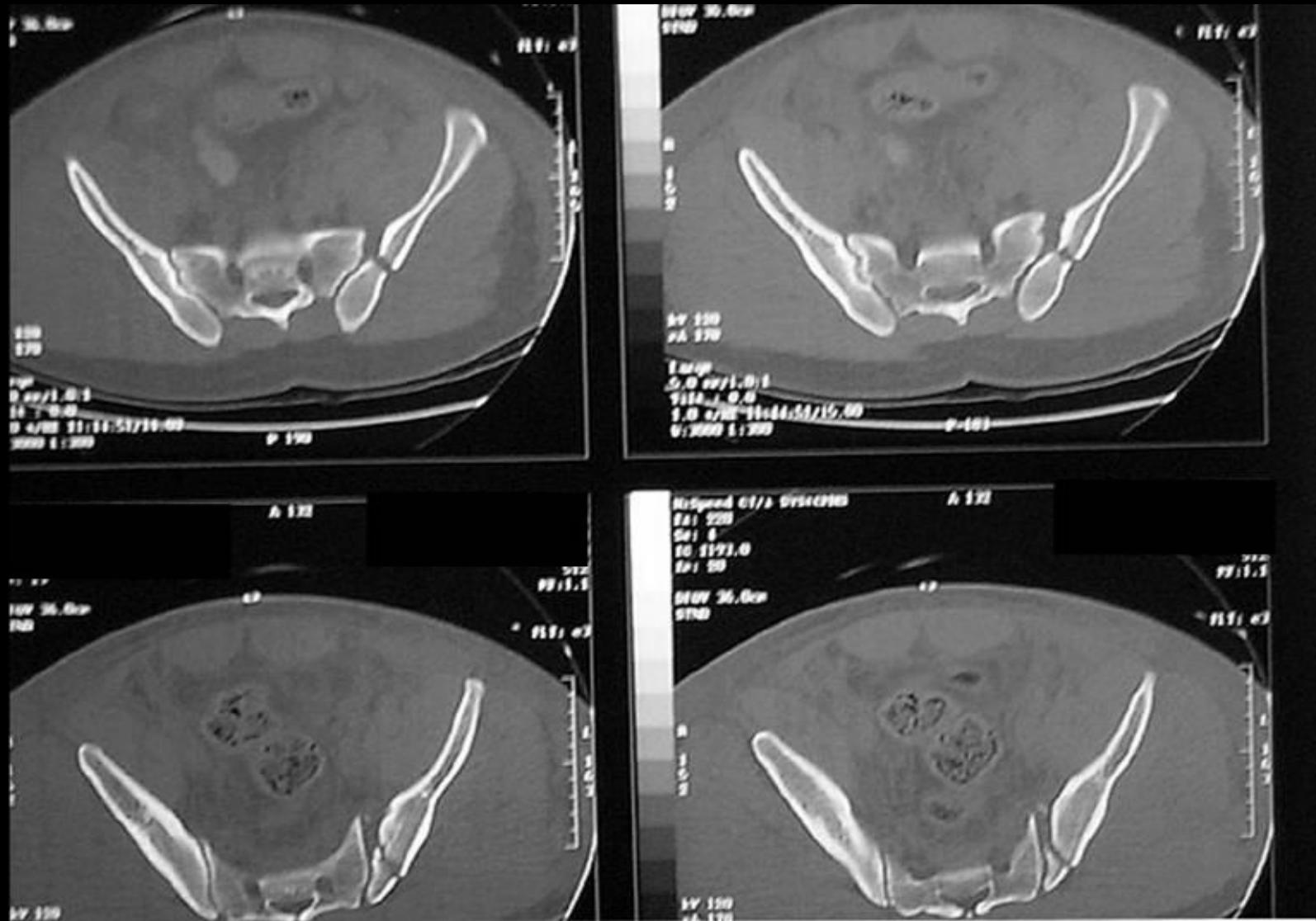

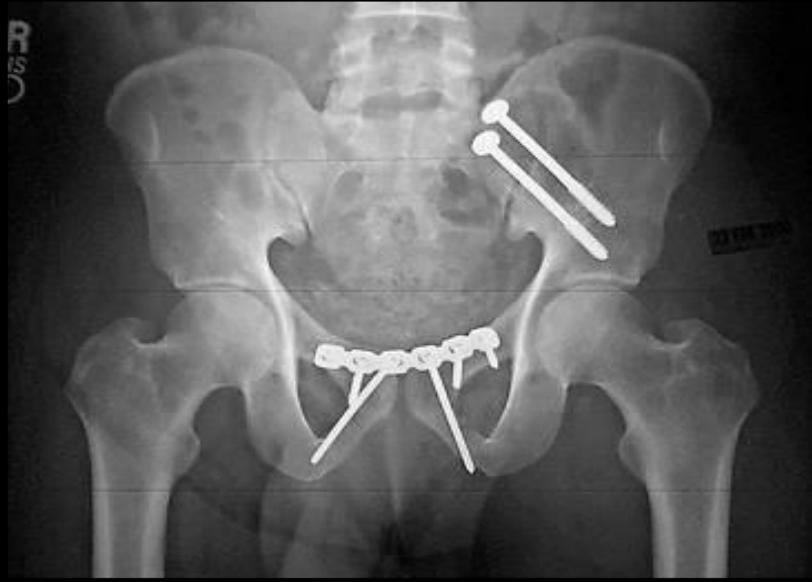

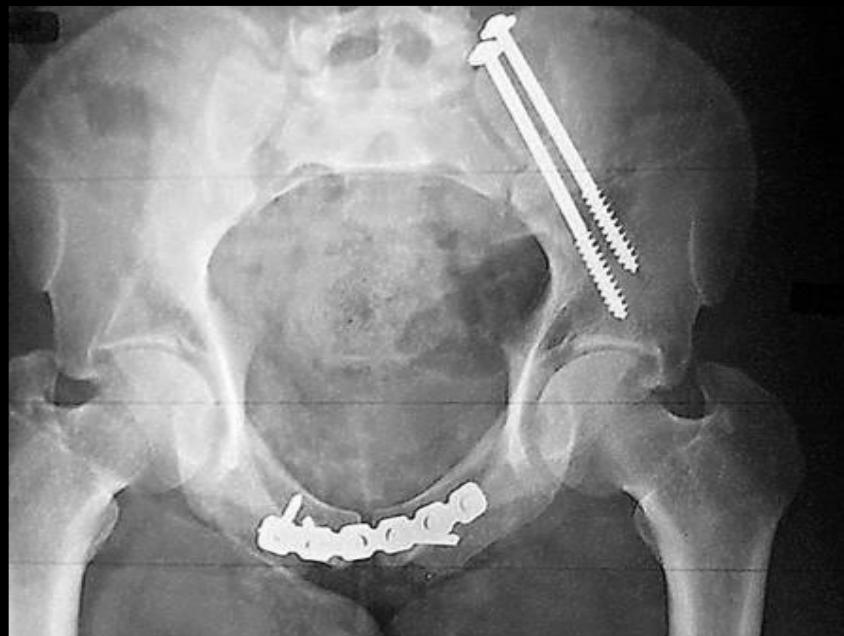

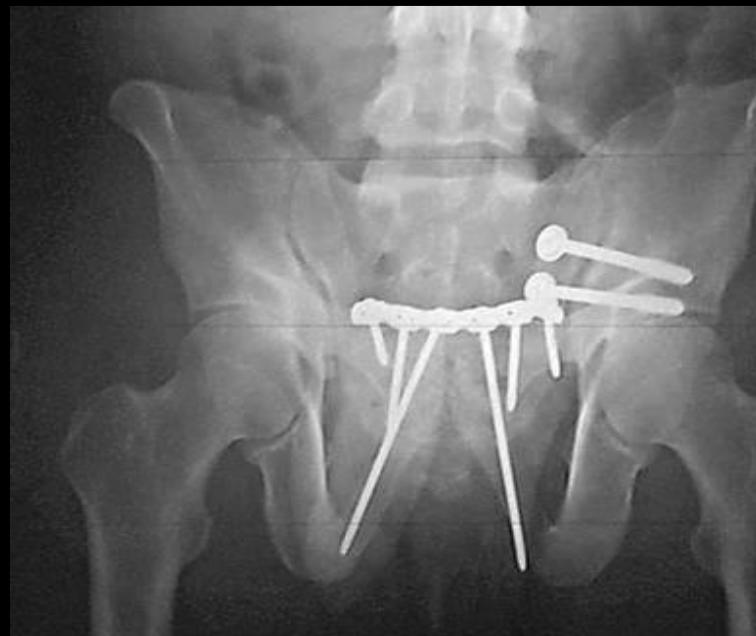

Relationships

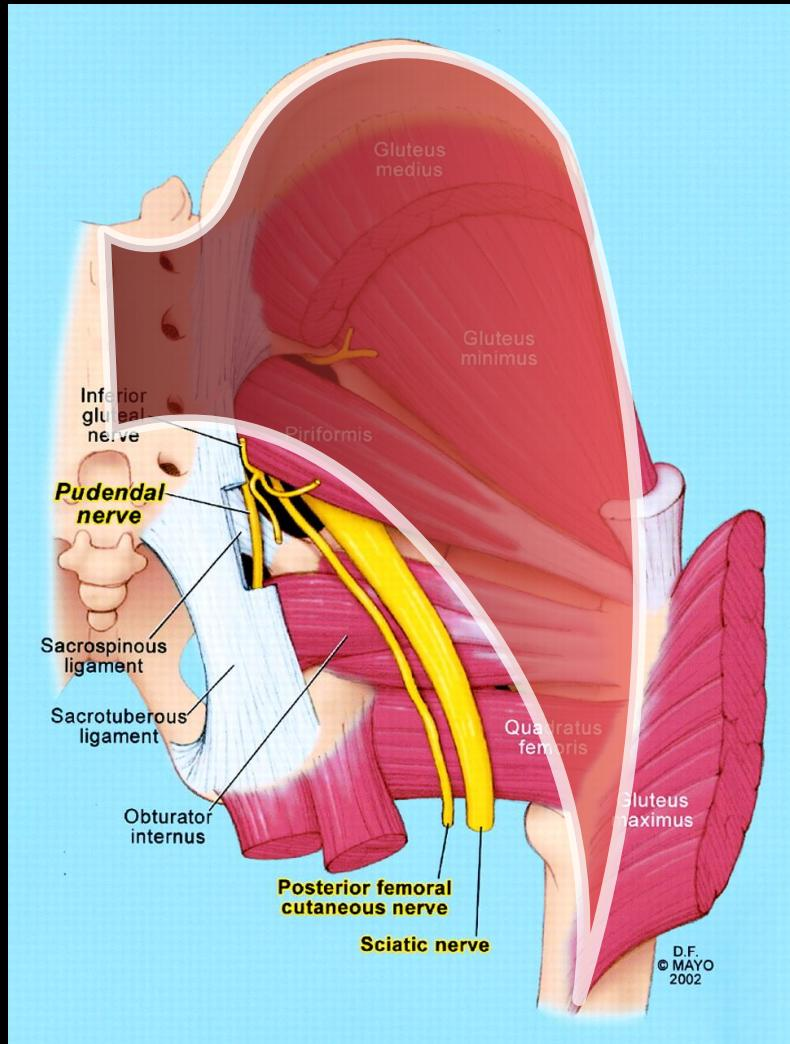

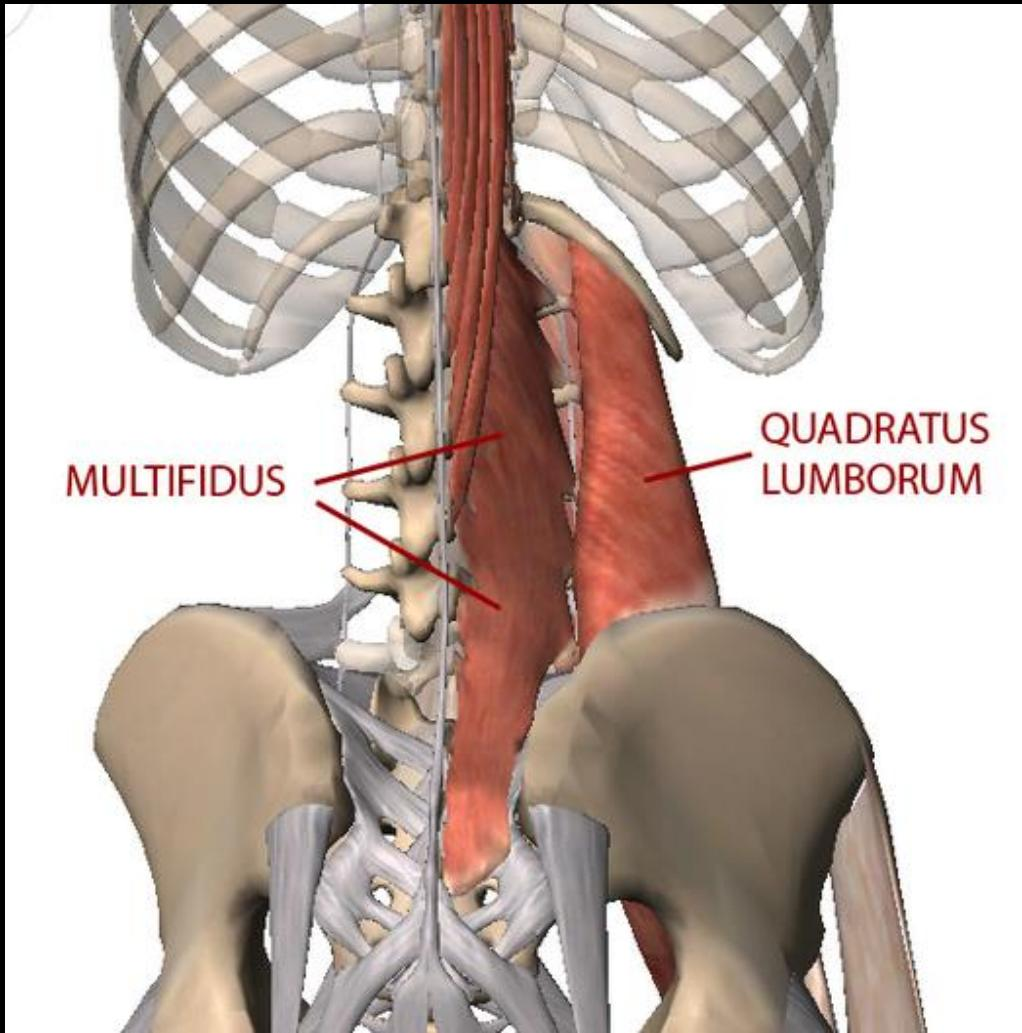

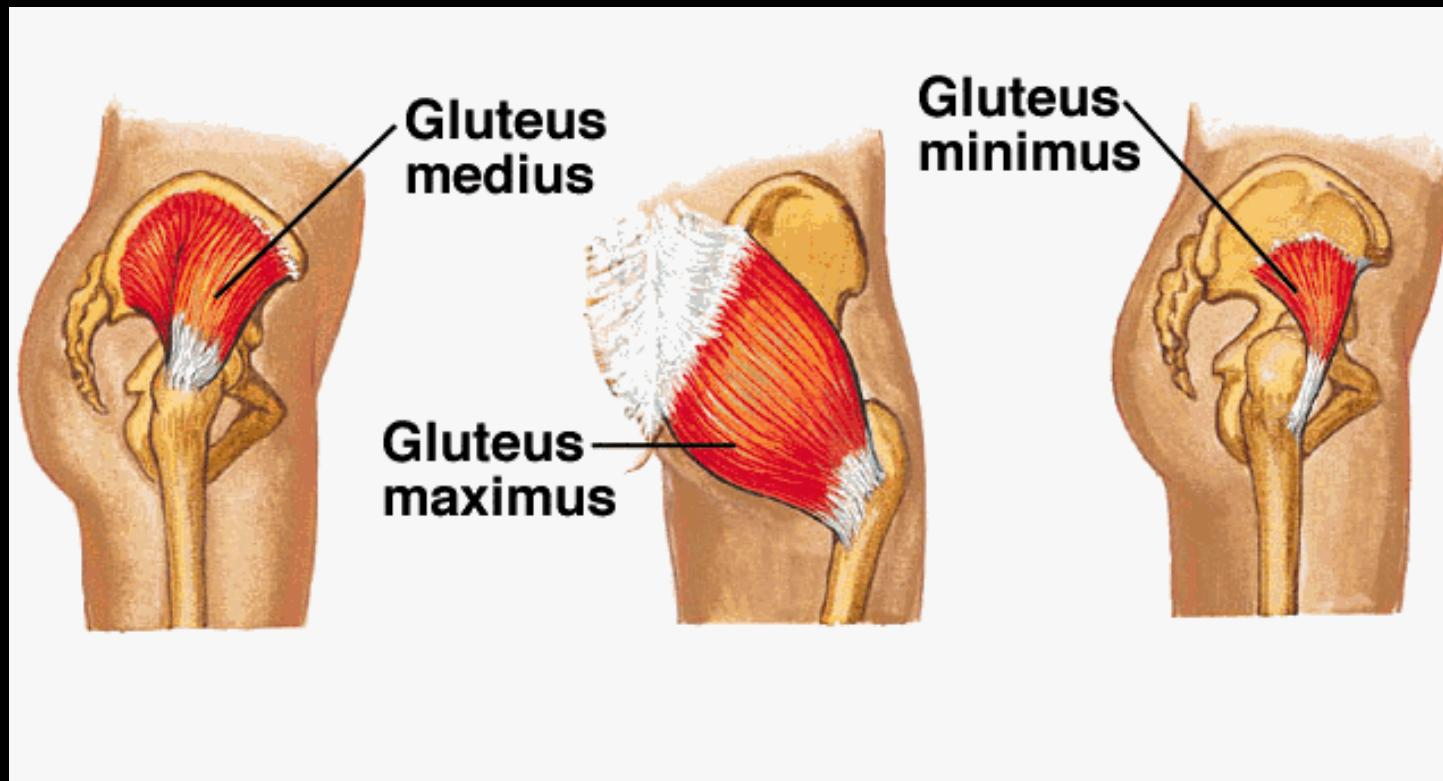

Posterior Neurologic Anatomy



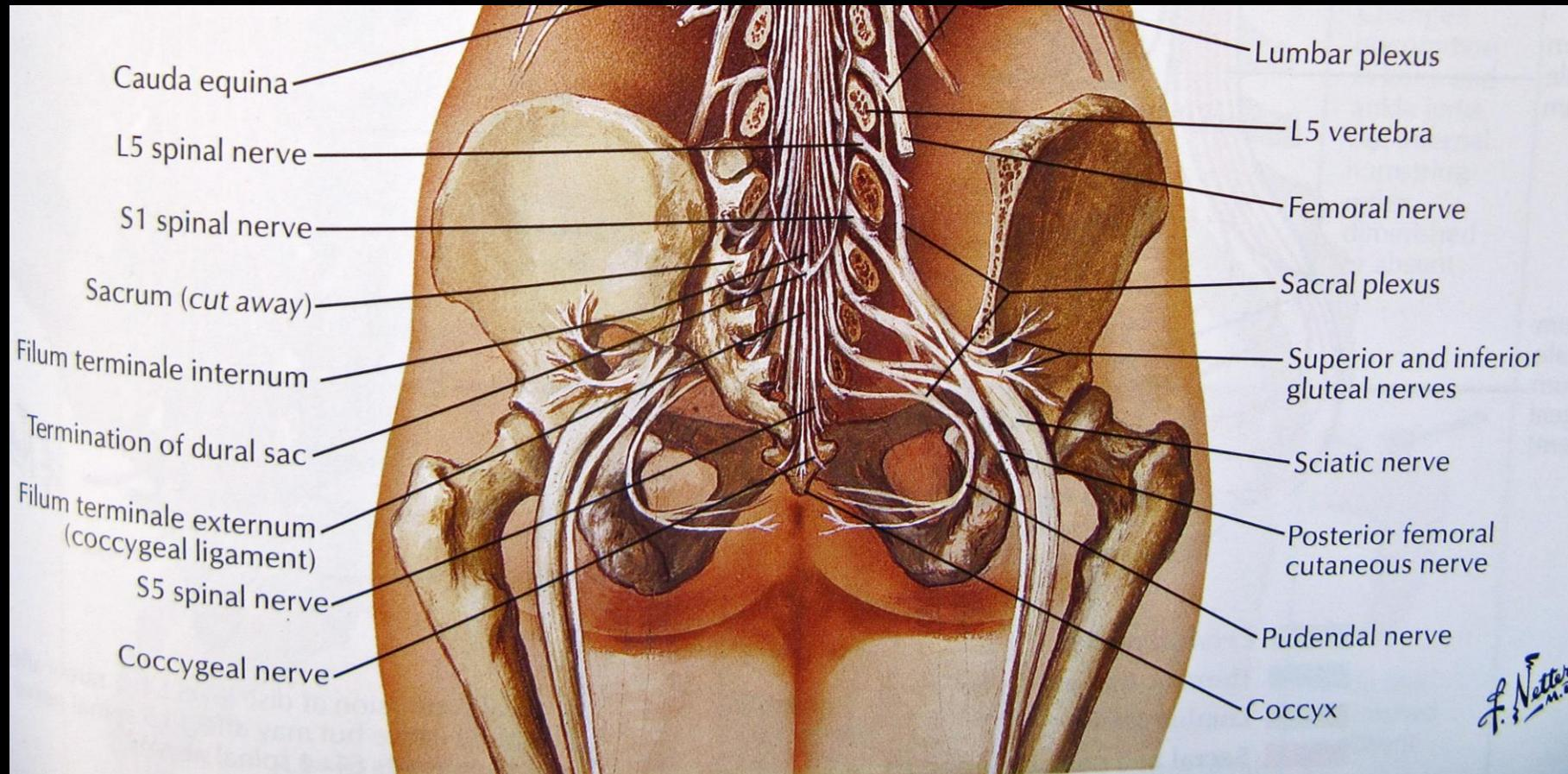

Posterior Ligamentous Complex





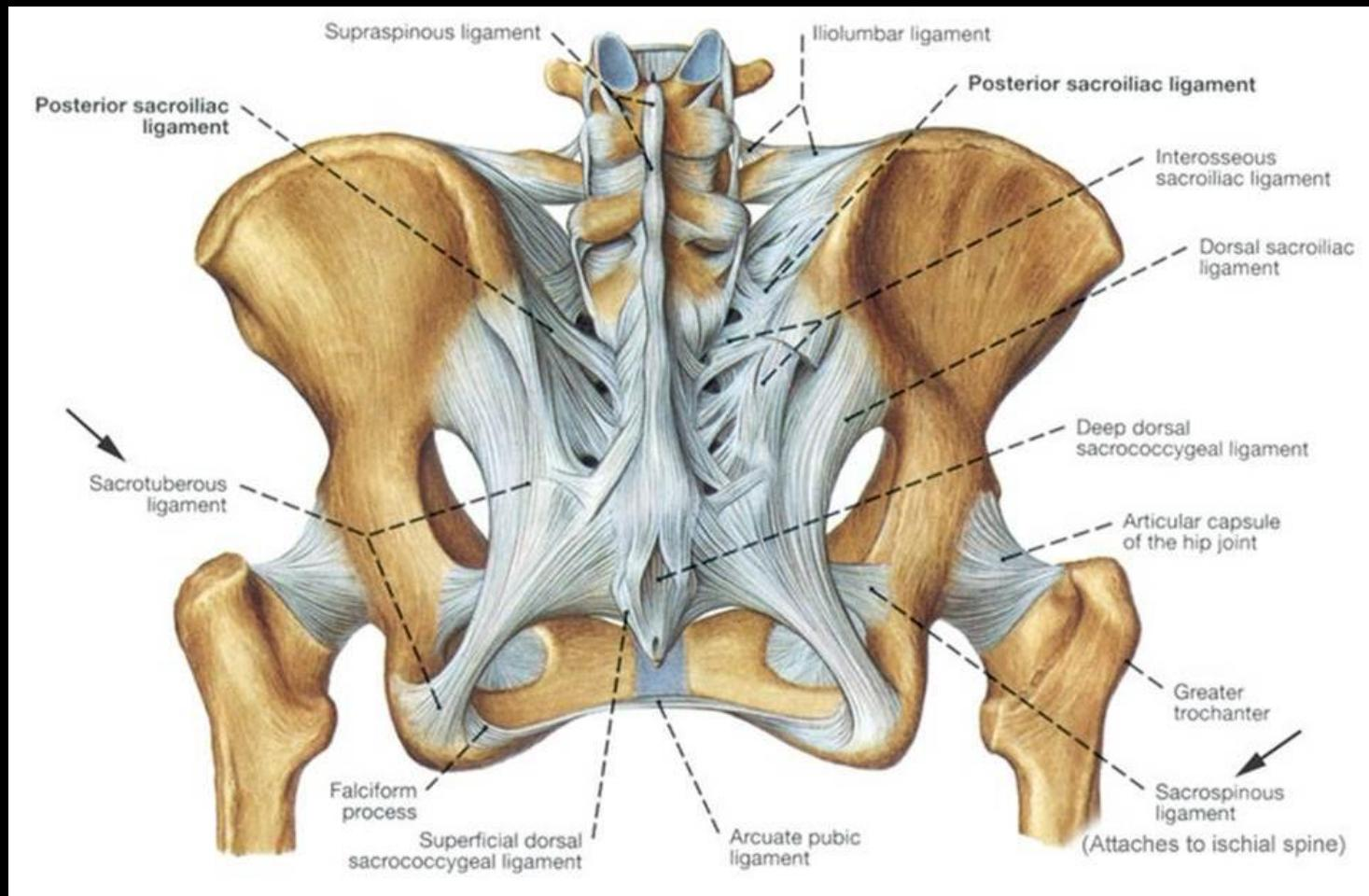

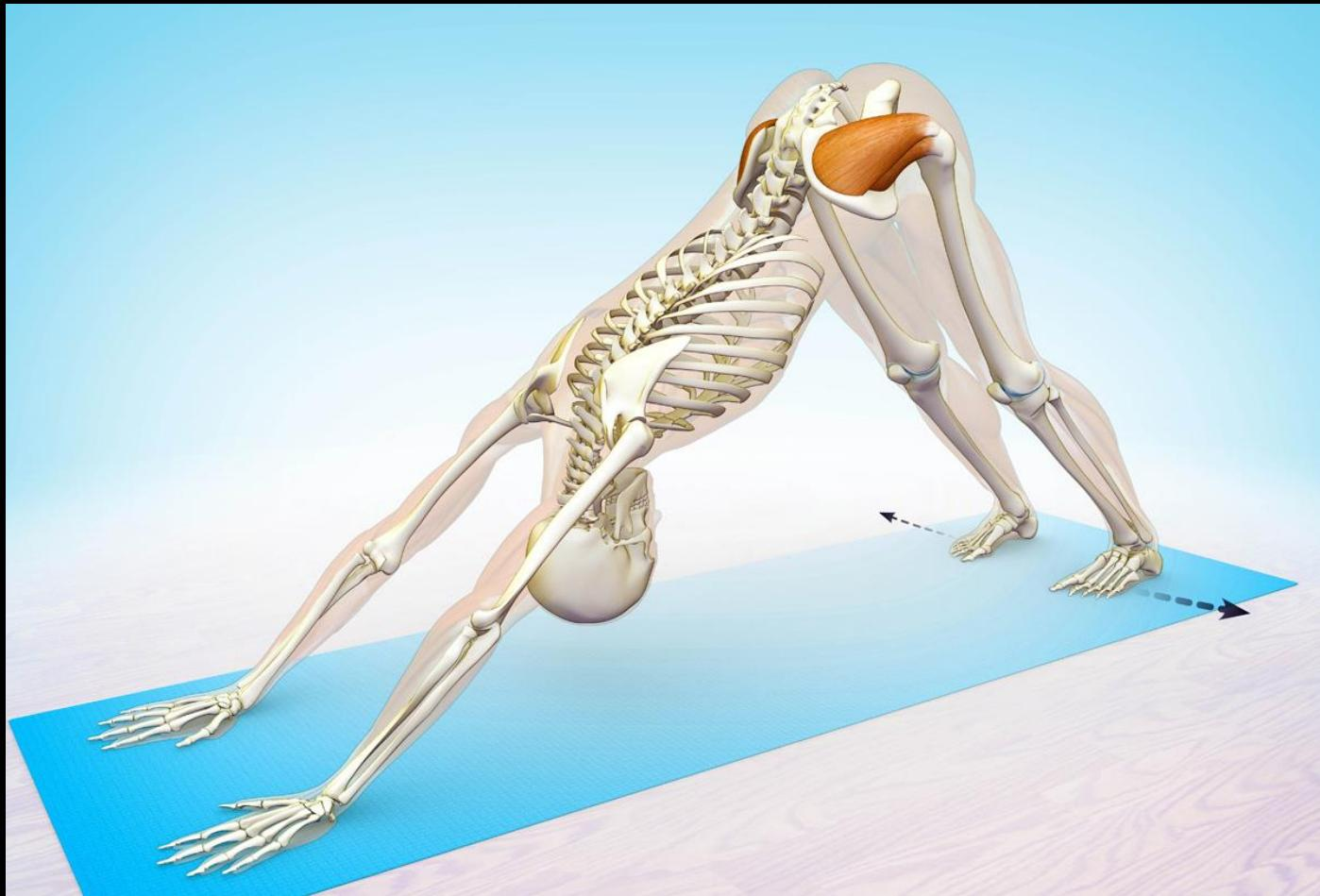

Posterior approach



Trying to avoid posterior incisional problems



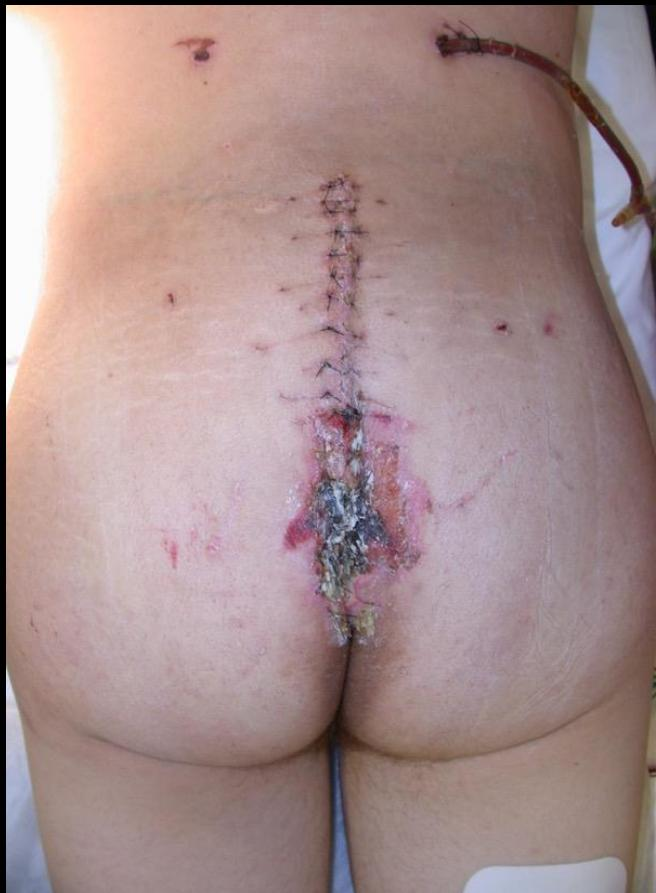

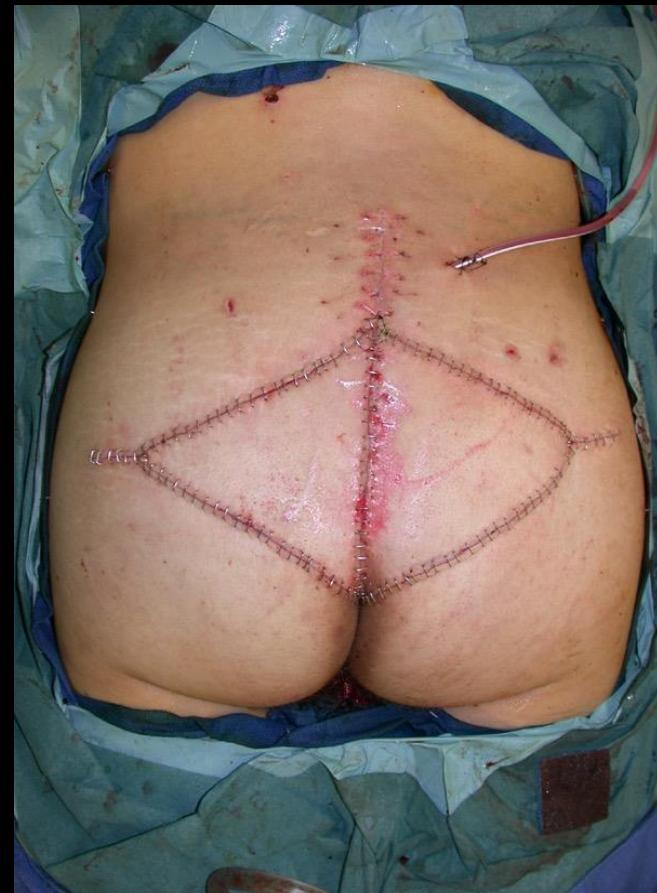

Posterior Approach to SI Joint and Iliac Wing

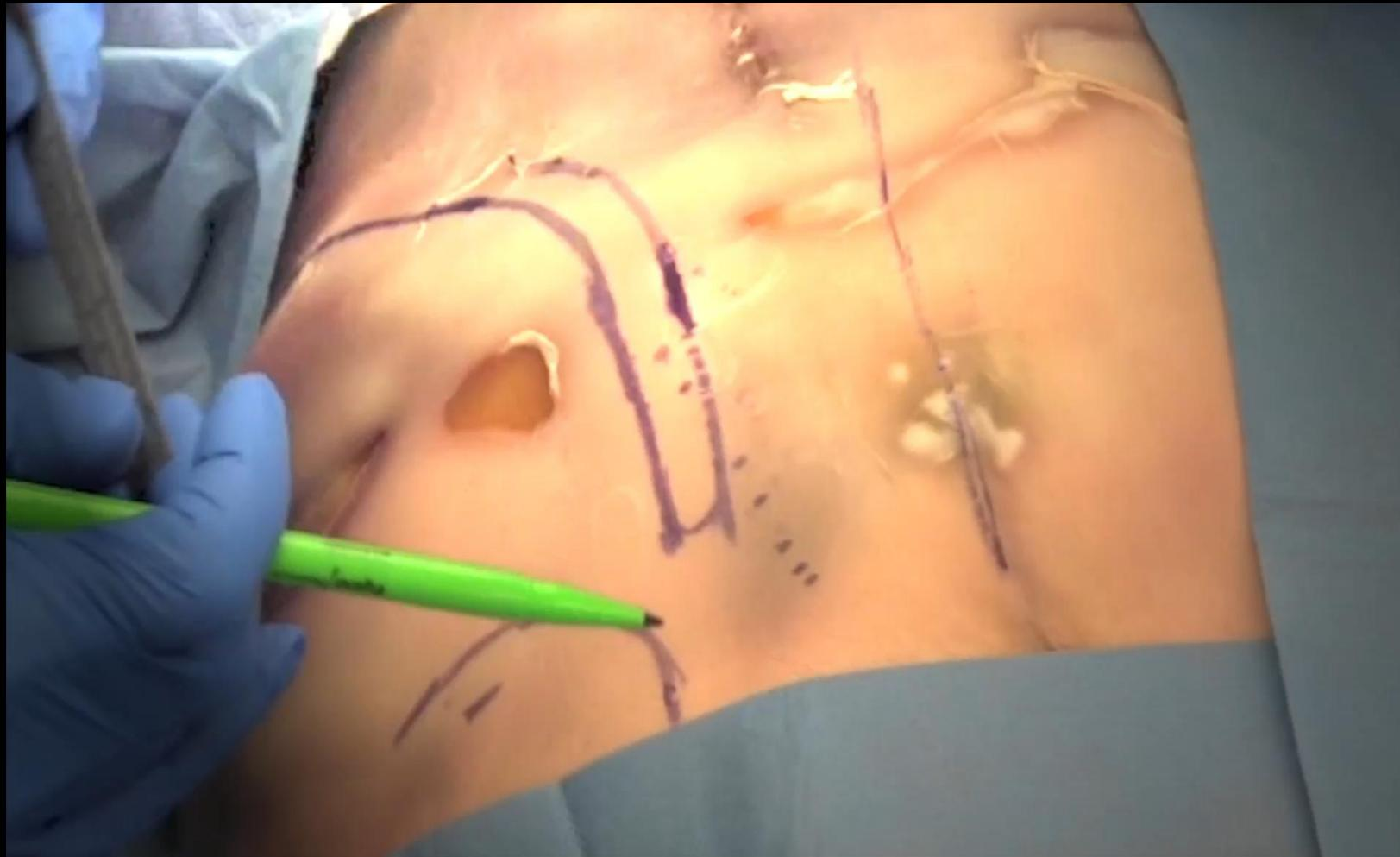

Anterior Anatomy

L4

L5

Obturator N



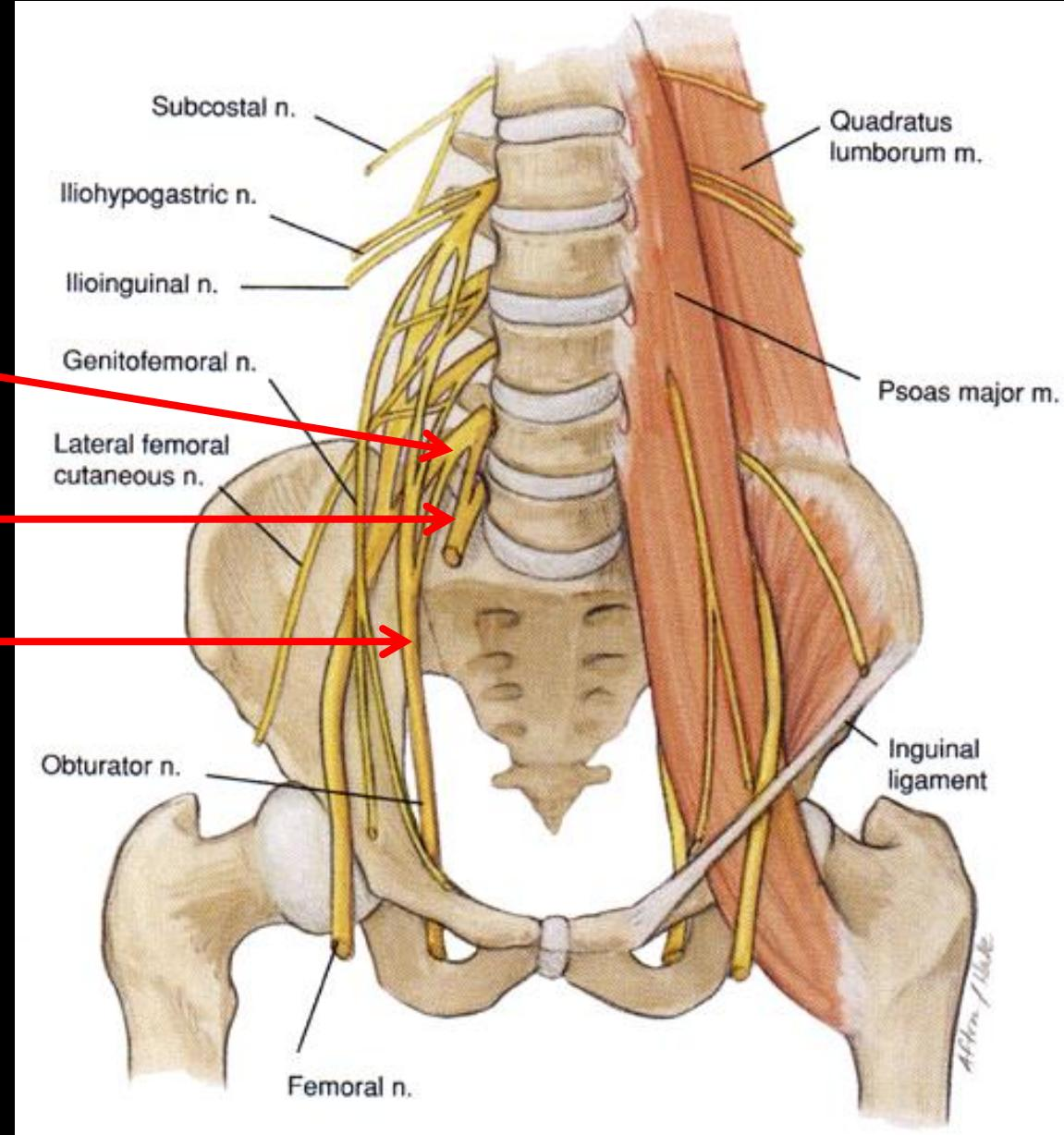

Anterior Ligamentous Complex

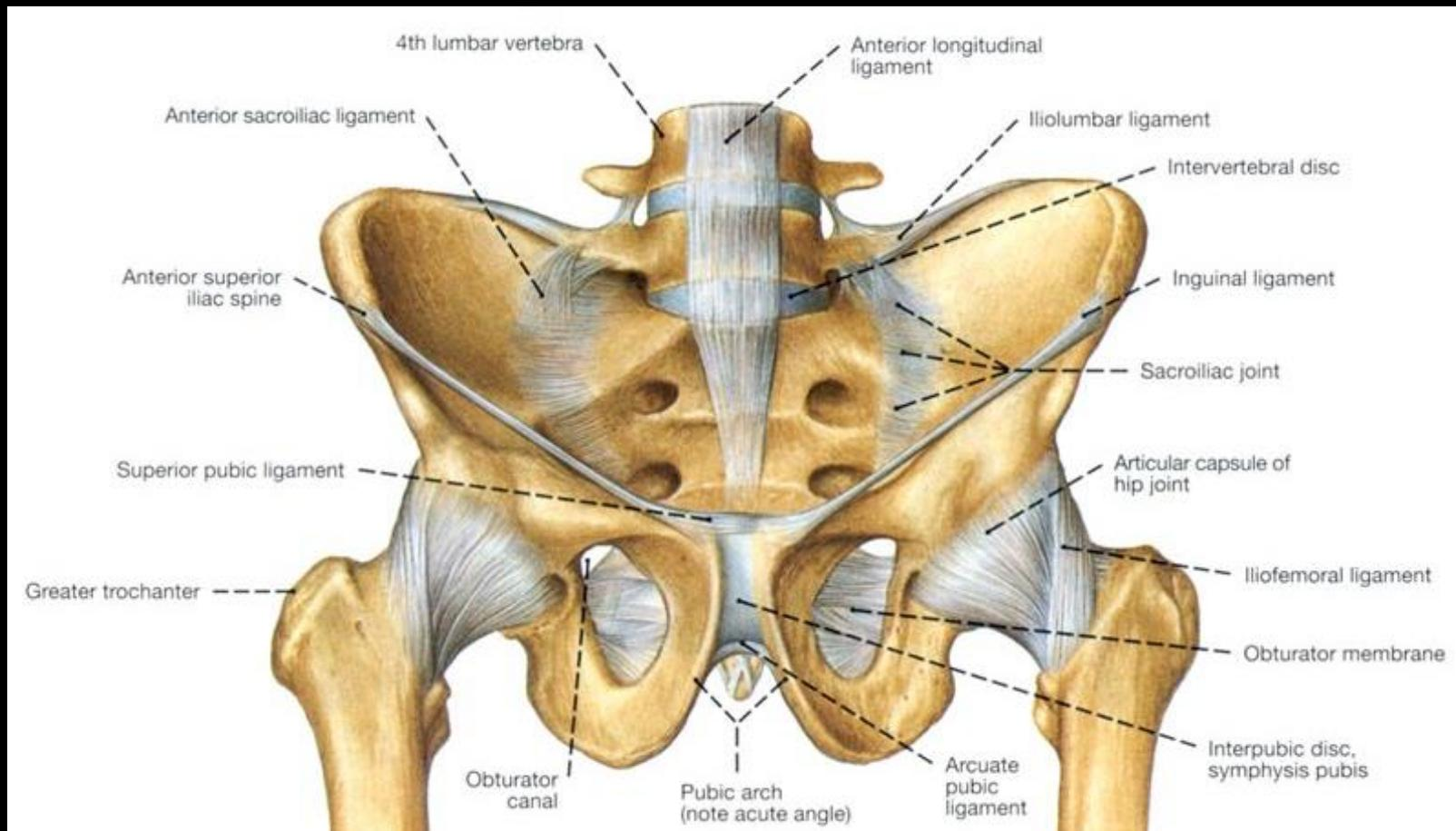

Case

- 21 year old female
- Motorcycle ejection against pole







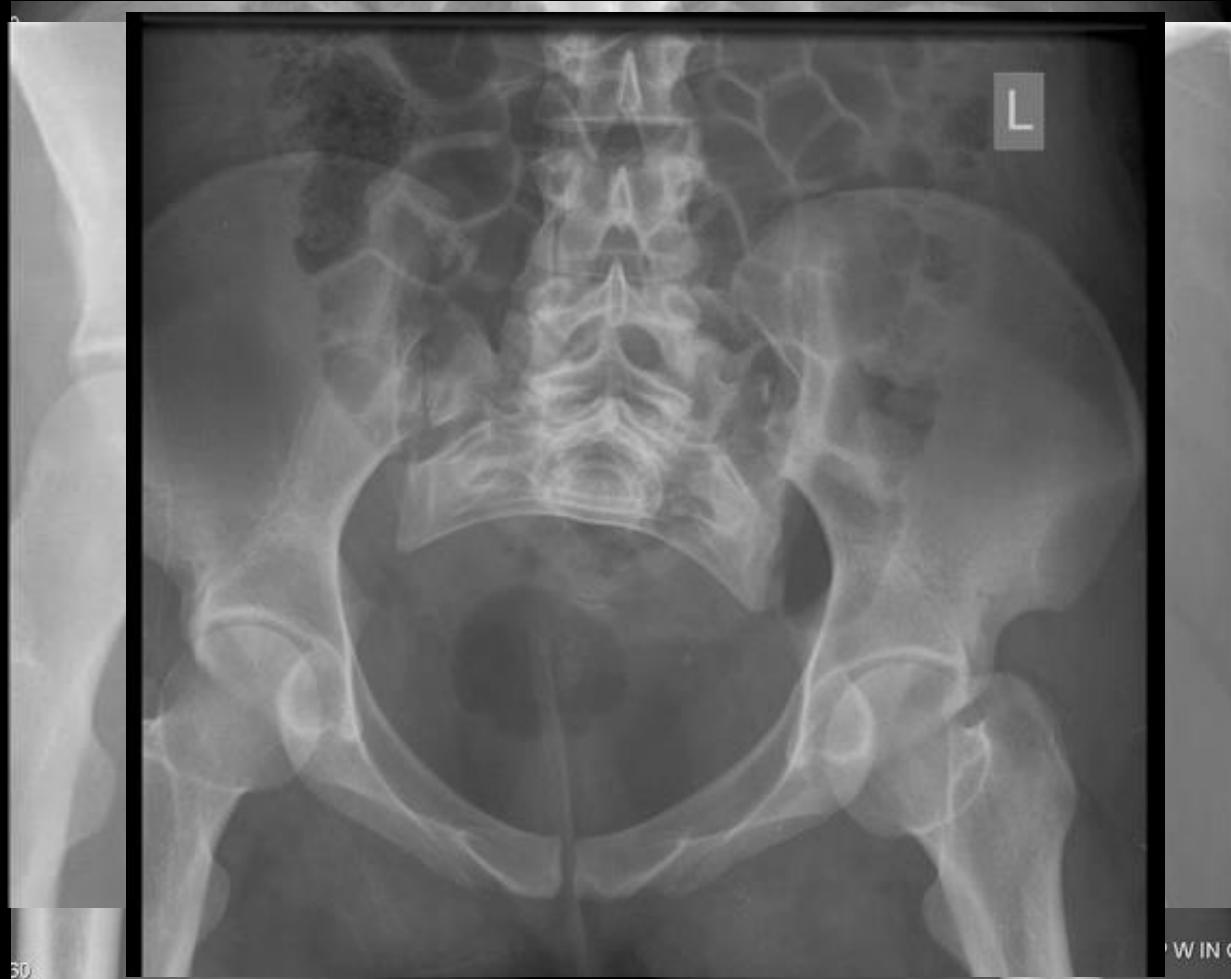

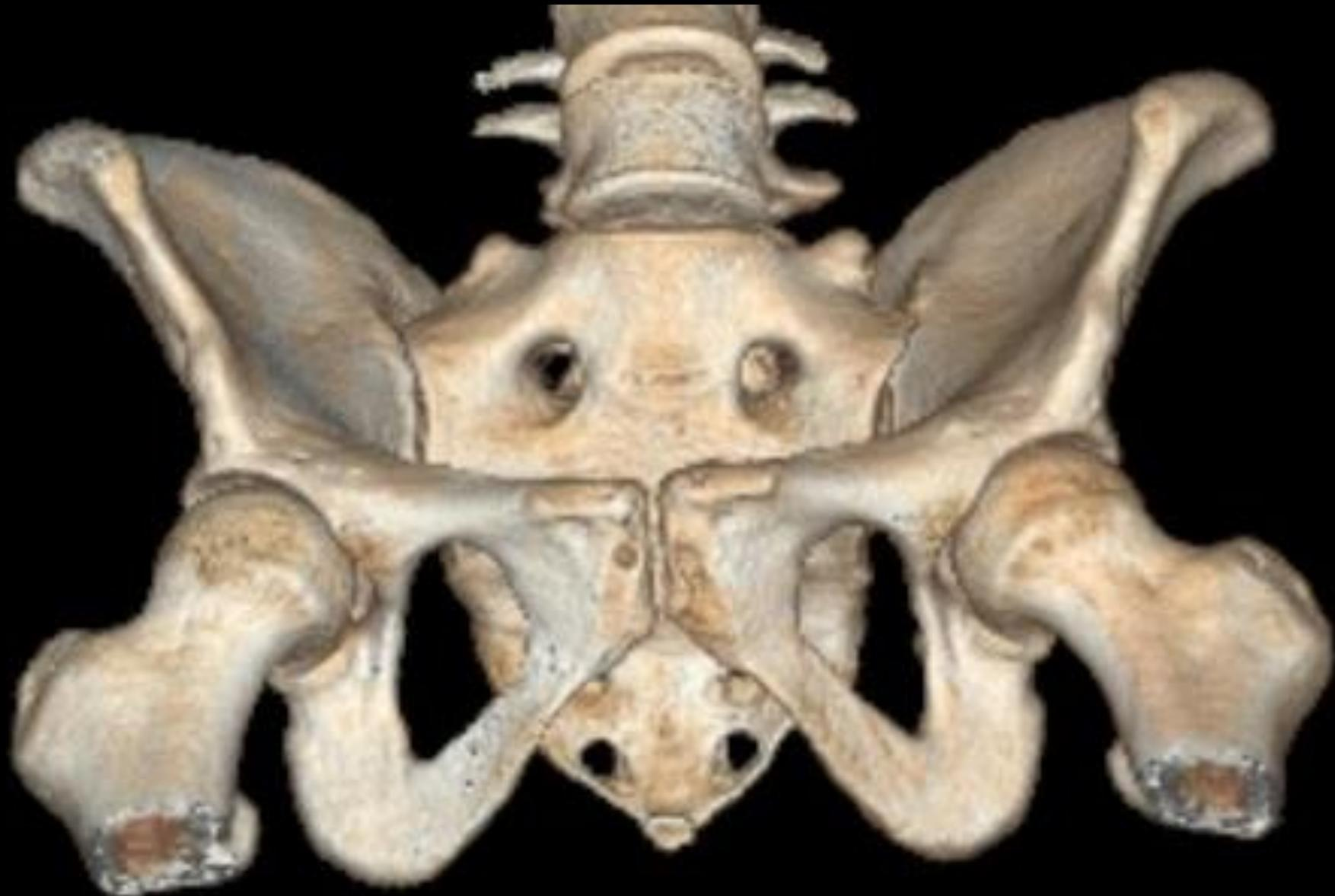

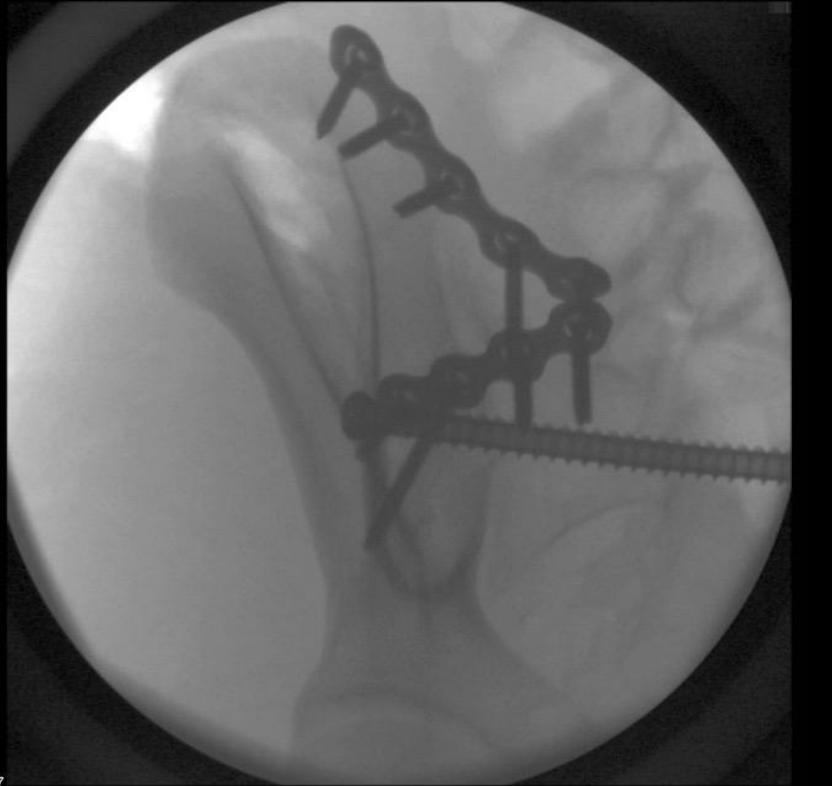

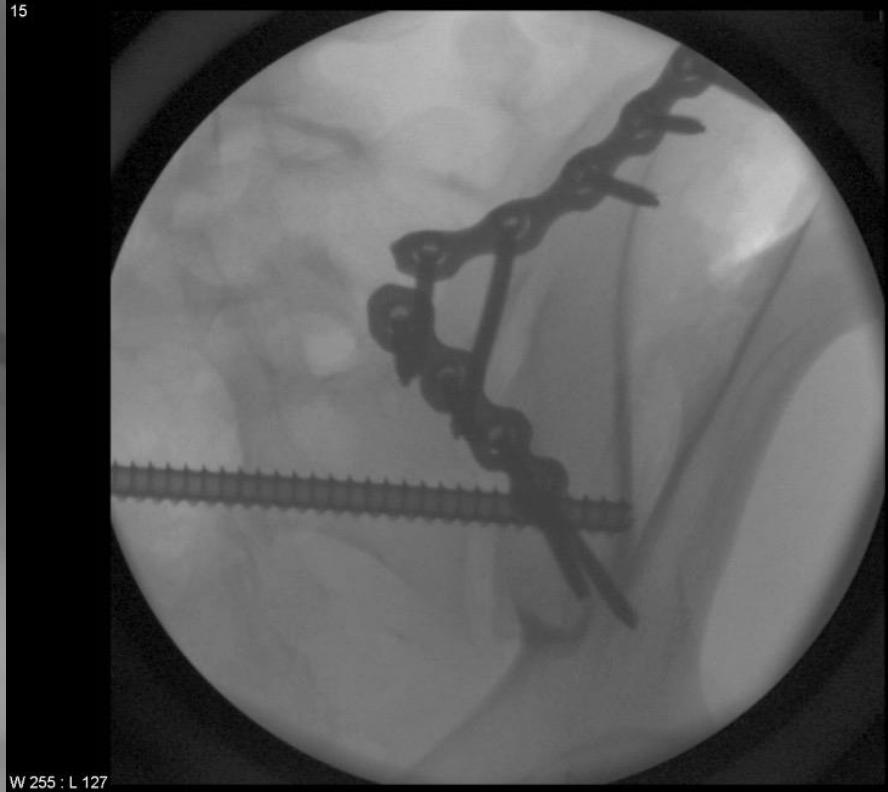

W 255 : L 127

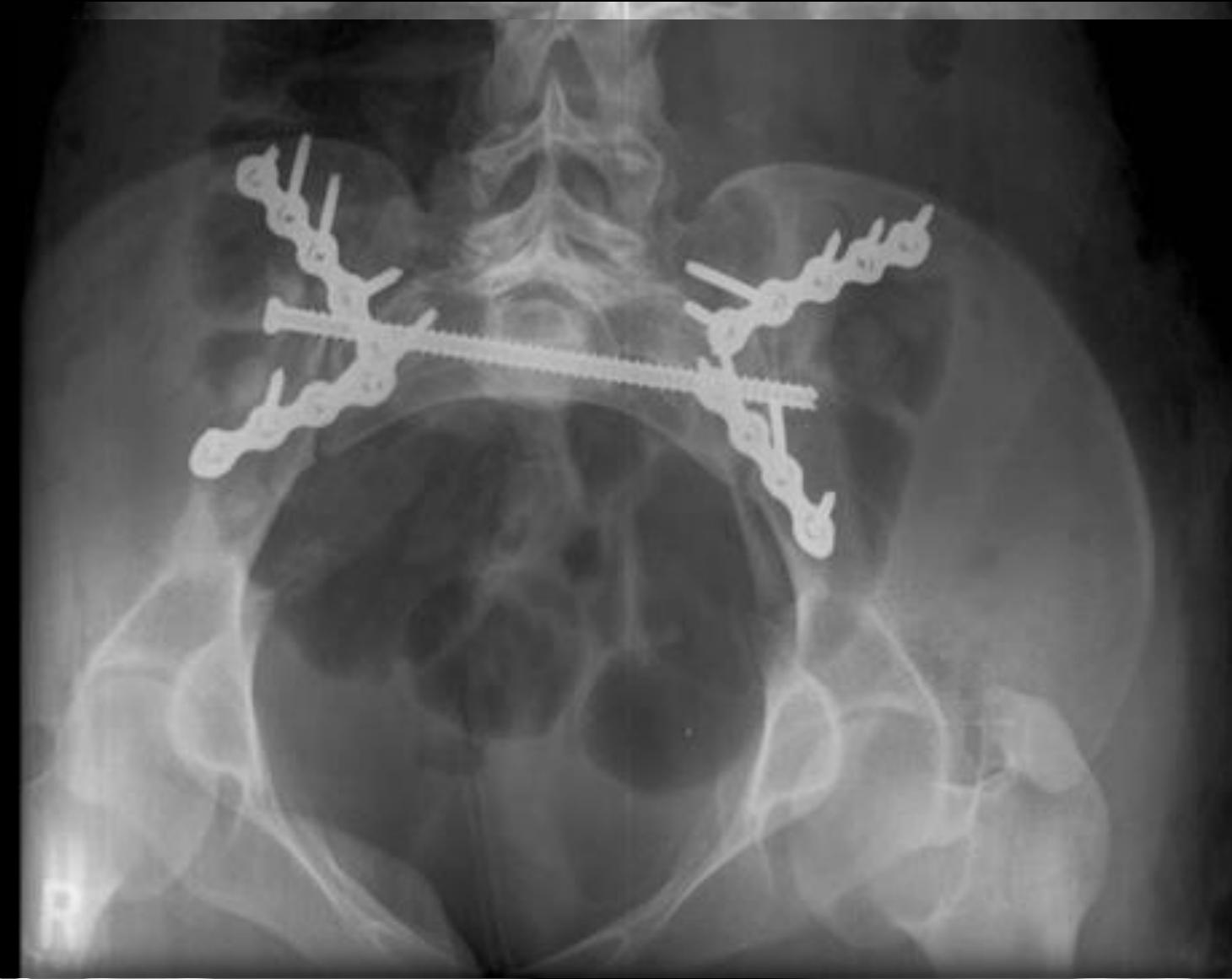

PE

SR

04/19/2010
13:02:23

GE:00
IM:10
04/19/2010
13:02:23



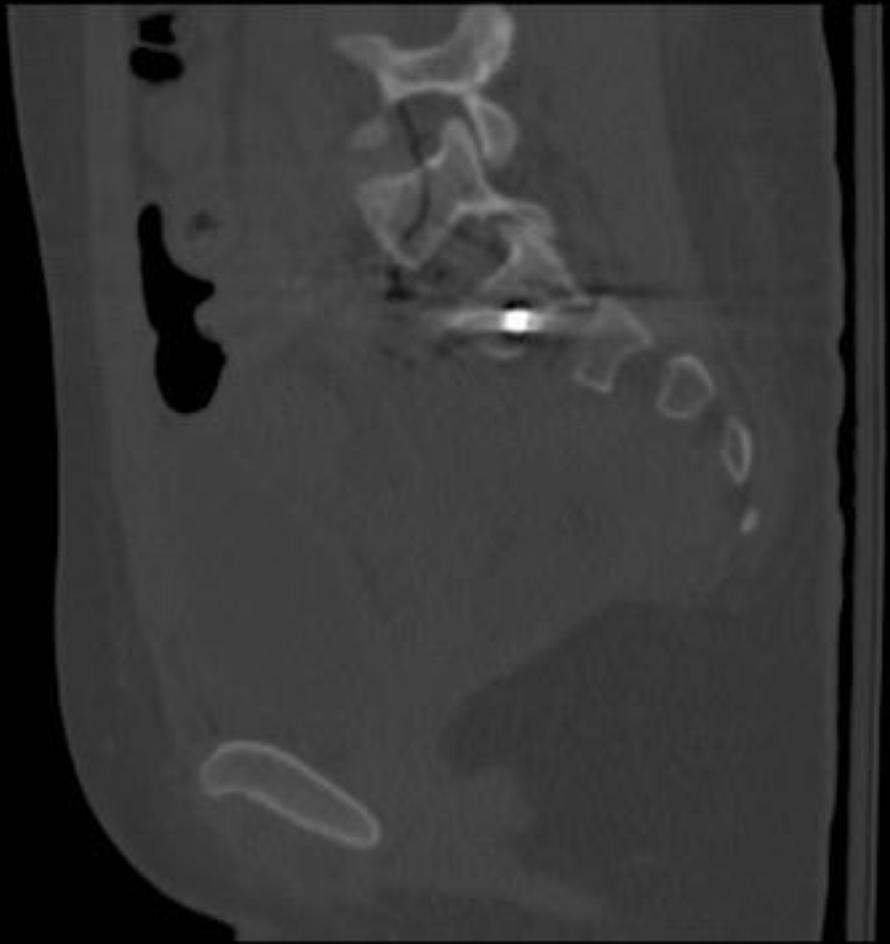

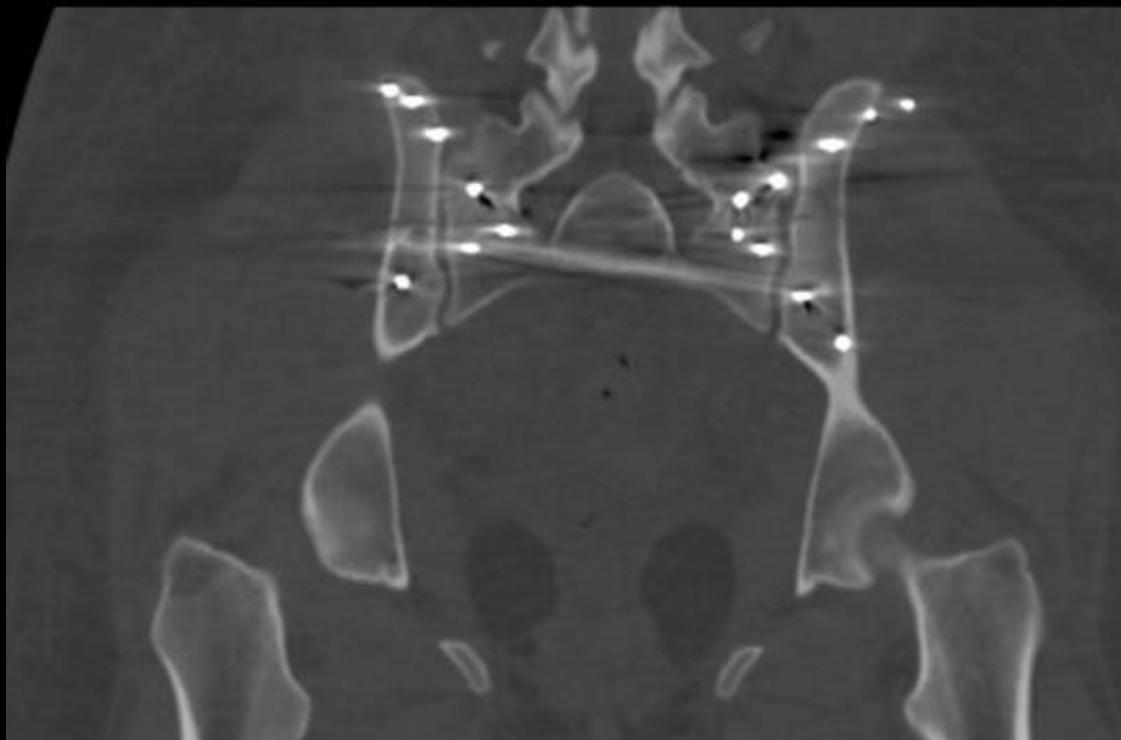

DFOV410

Anterior Approach



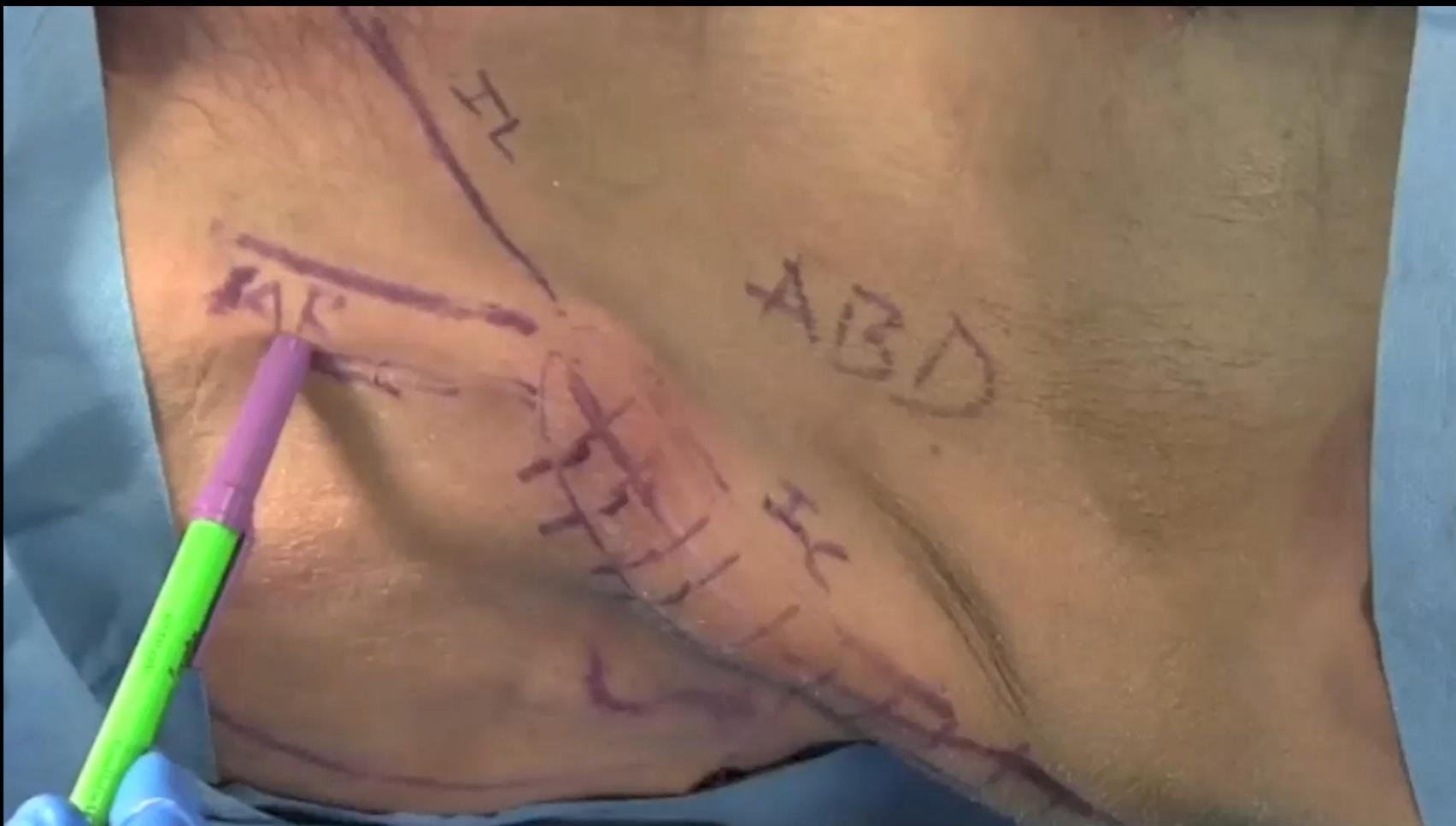

Thank You

