Tibial Plateau Fractures: Strategies for Successful Fixation

David Shearer, MD, MPH
Associate Professor
Dept. of Orthopaedic Surgery
University of California, San Francisco



General strategy

• Identify major fragments and articular depressions

Exposure directed to fracture apices

Reduce and apply buttress, work distal to proximal, medial to lateral

Elevate and raft articular depressions

Case

36yo F crashed motor scooter

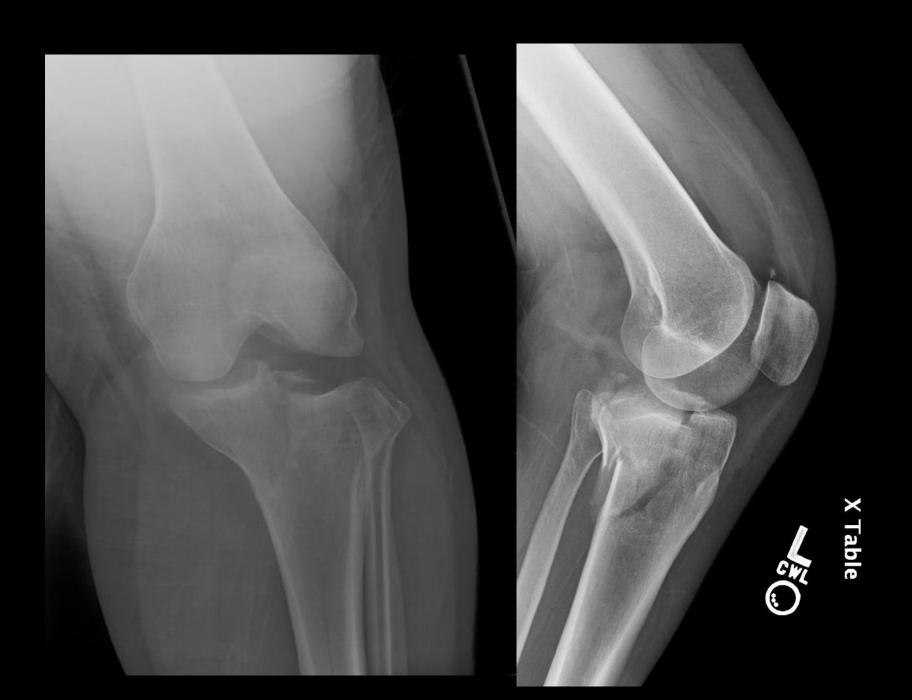

OR day after injury for external fixation

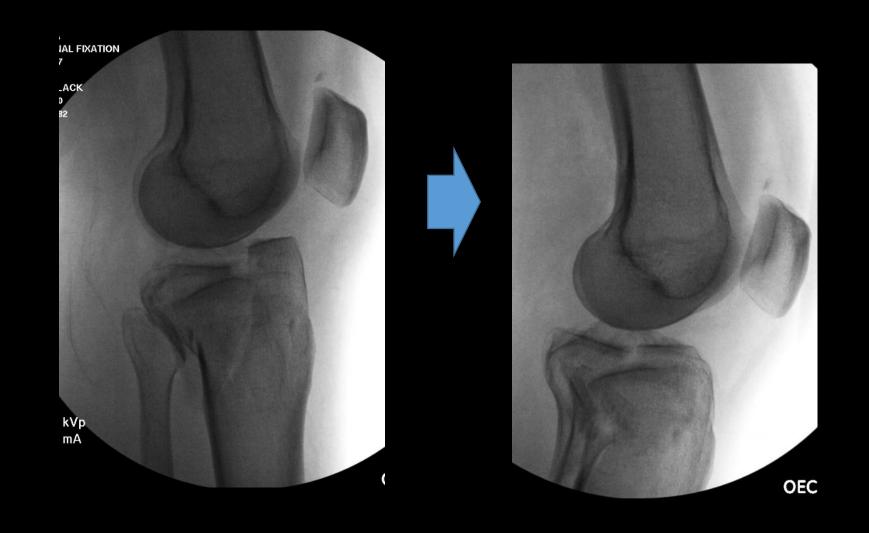

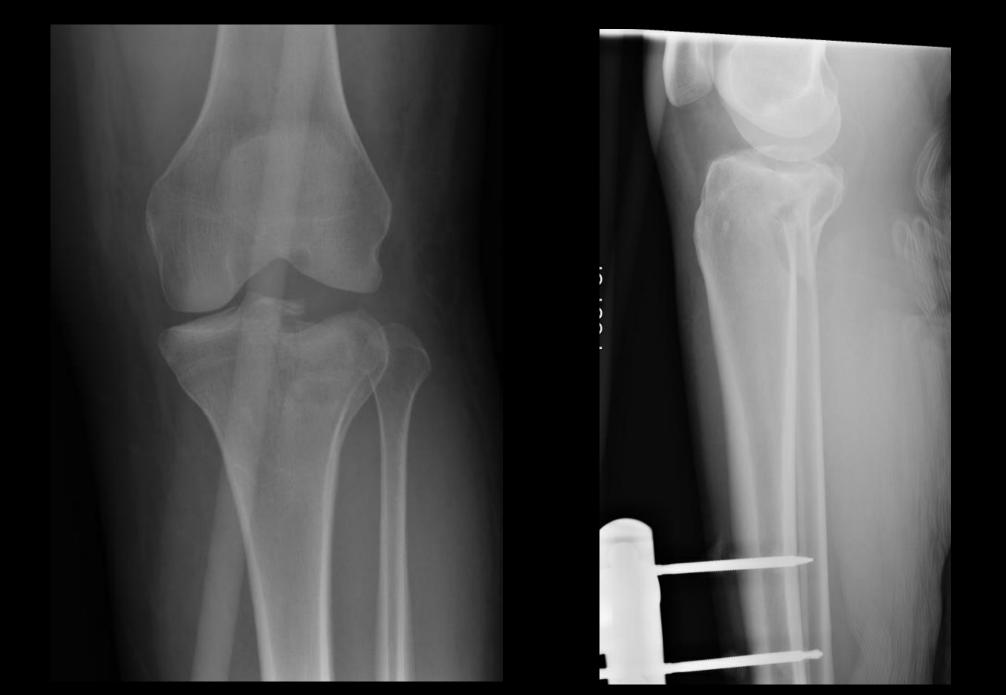

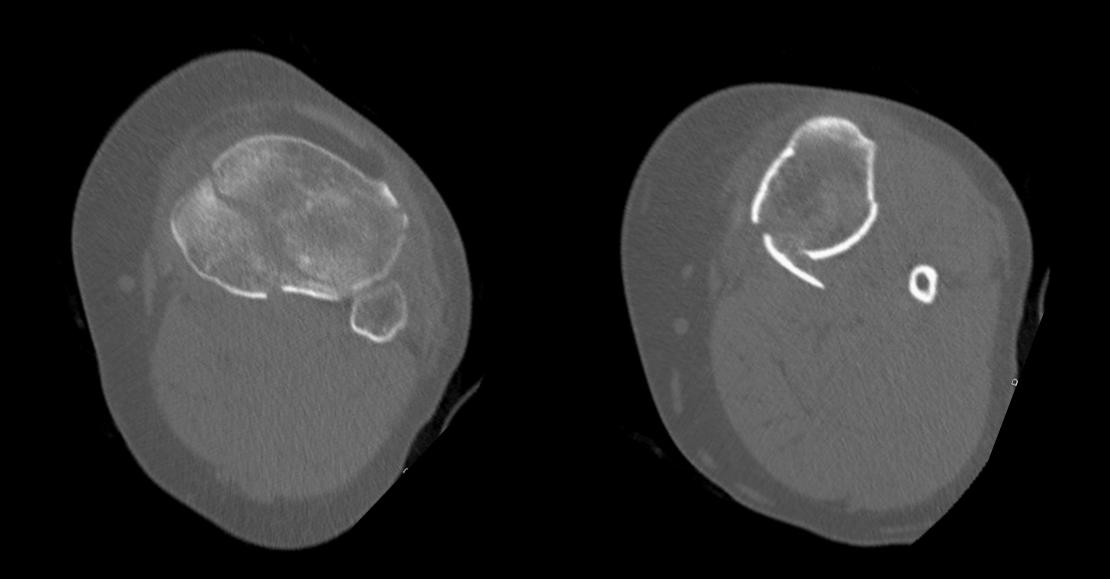

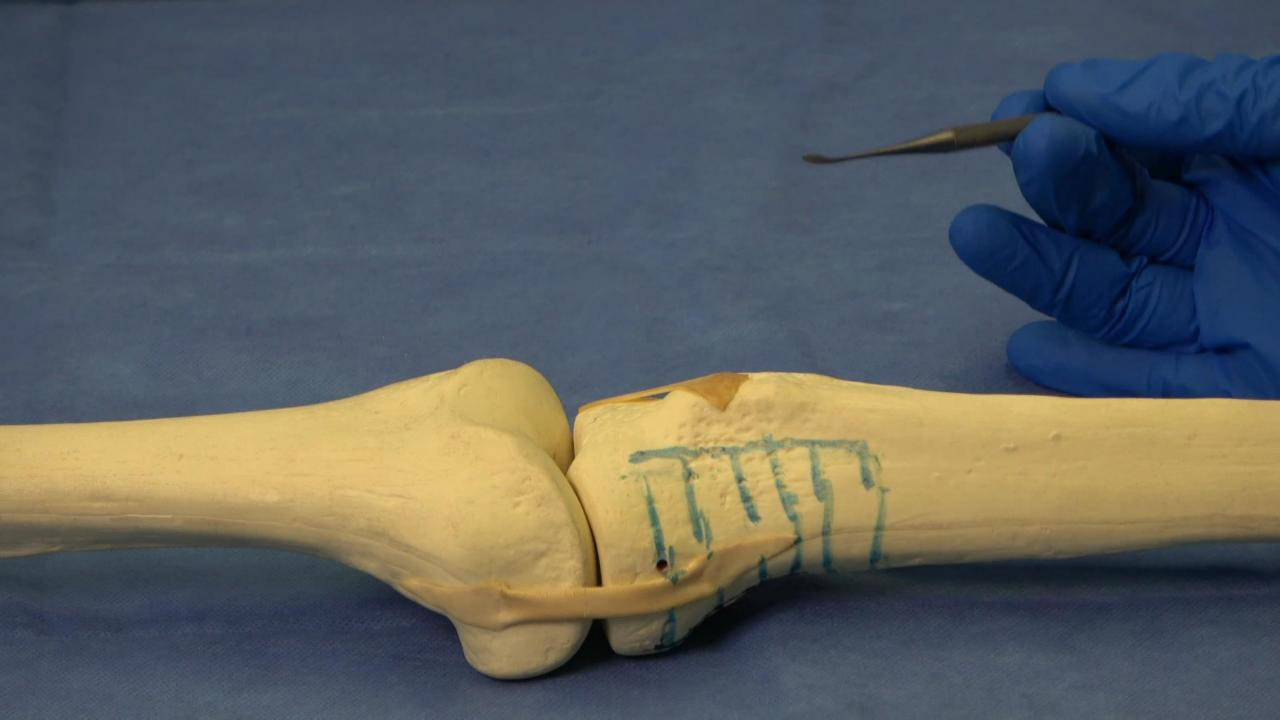

OR for definitive ORIF 10 days post-injury

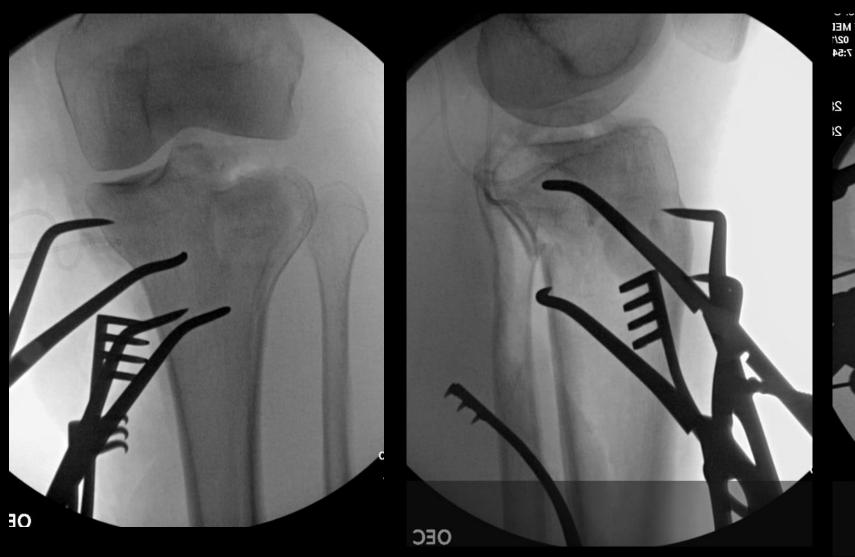

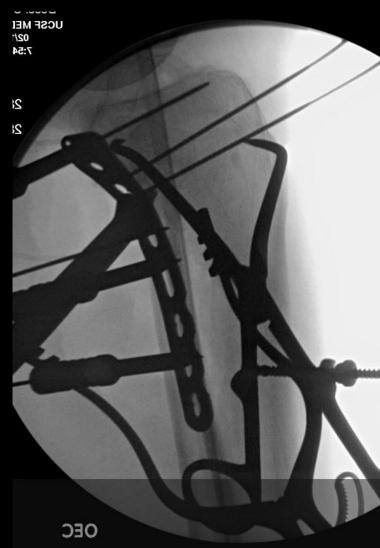

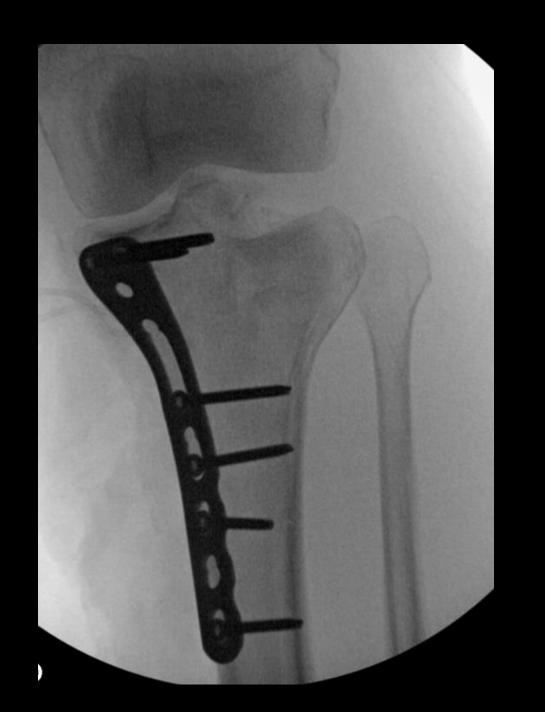

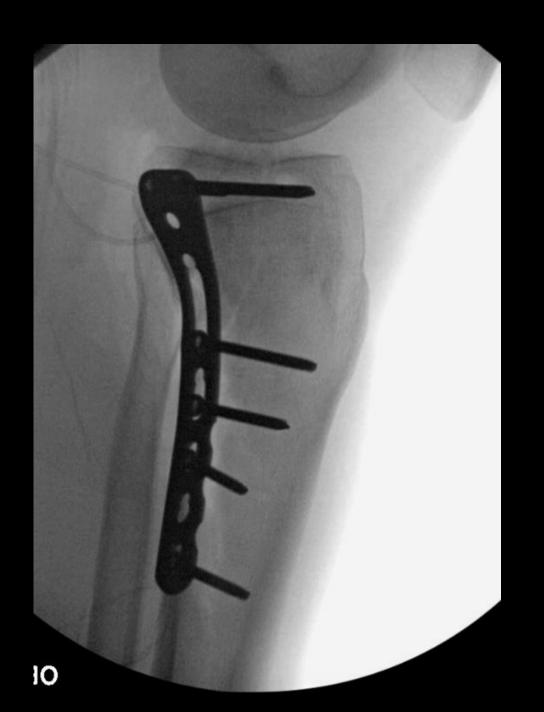

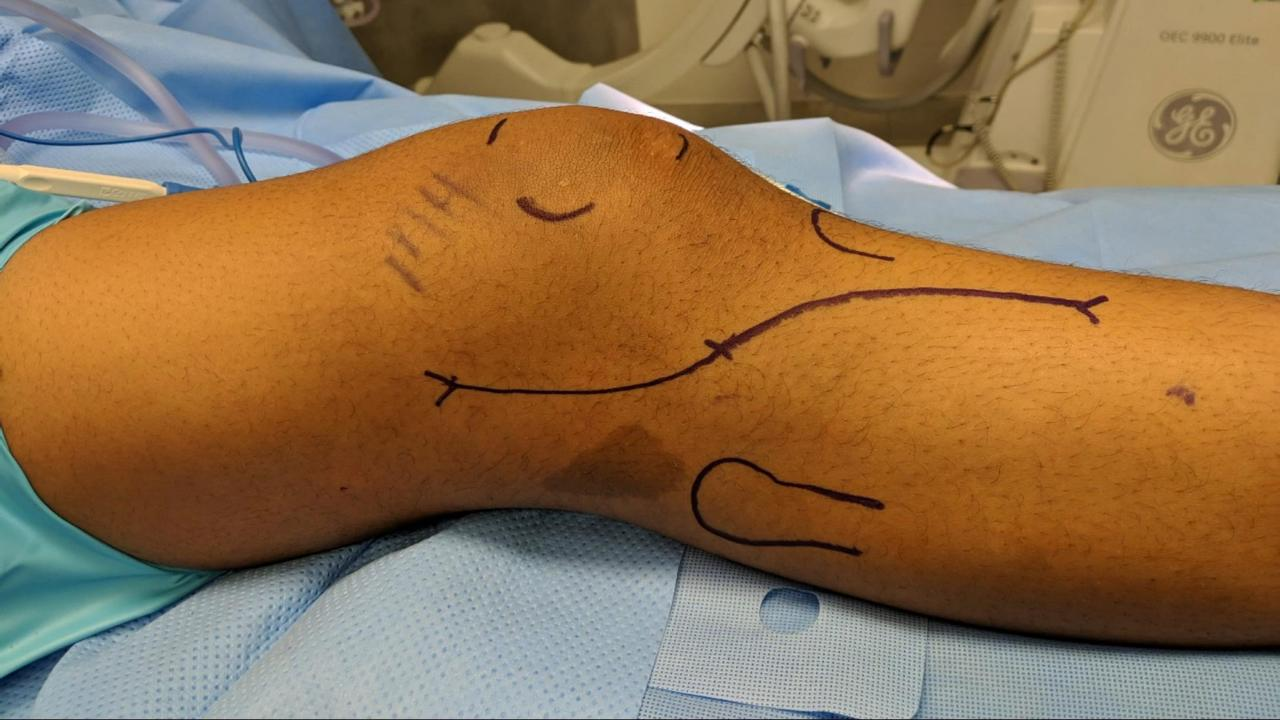

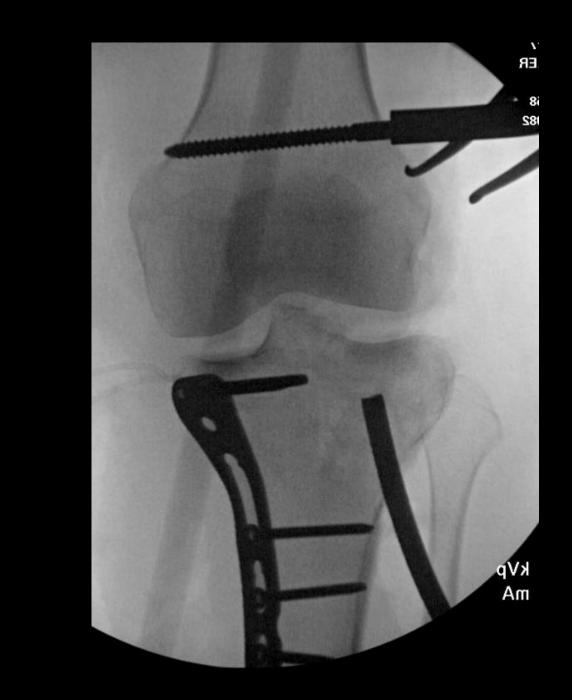

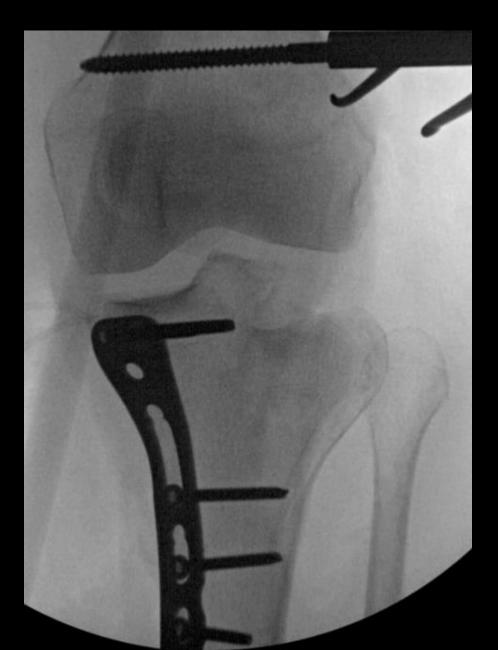

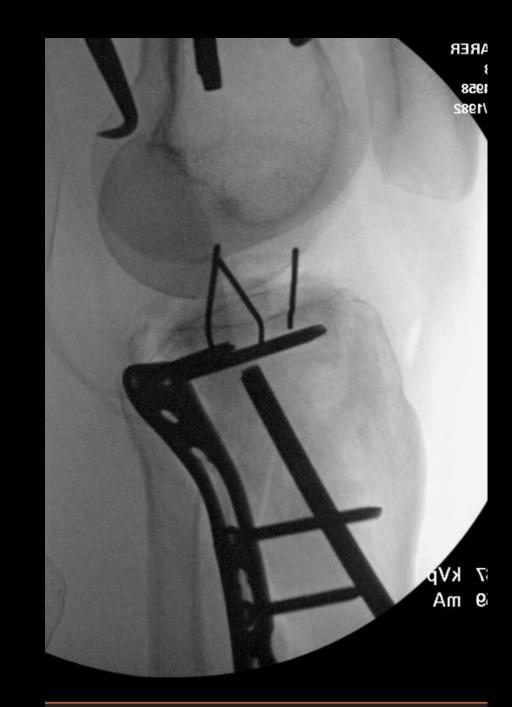

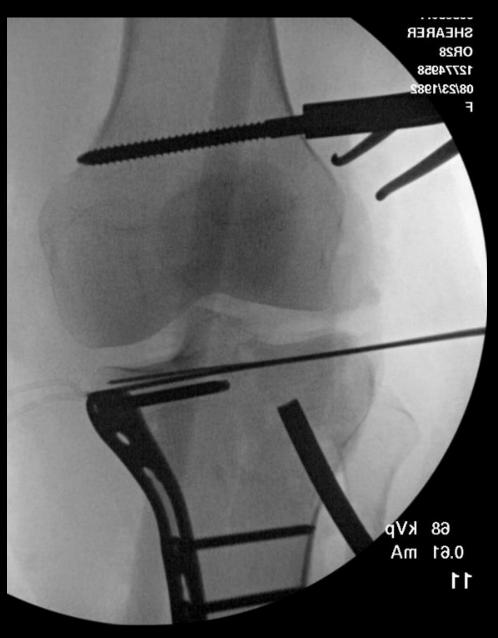

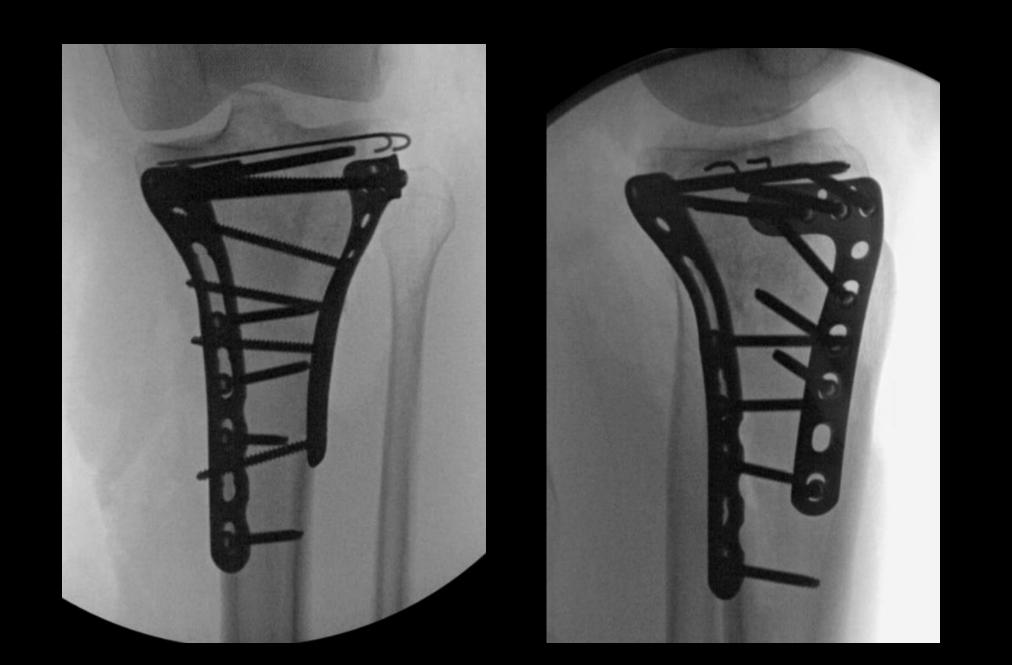

Immediate postop

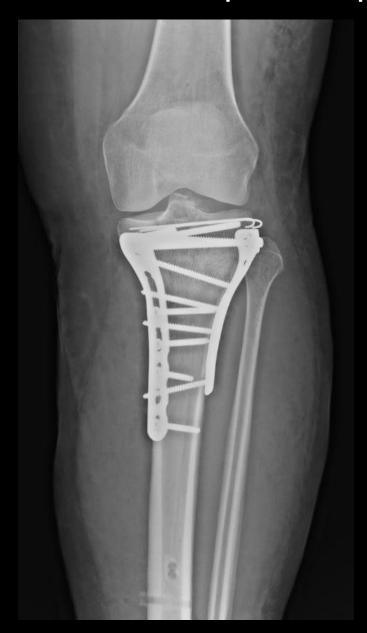

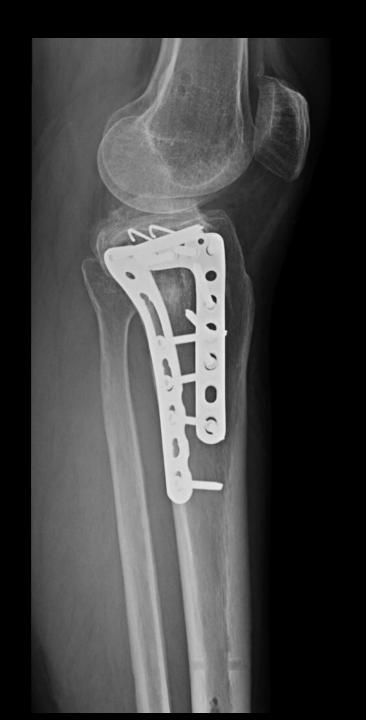

18 months postop

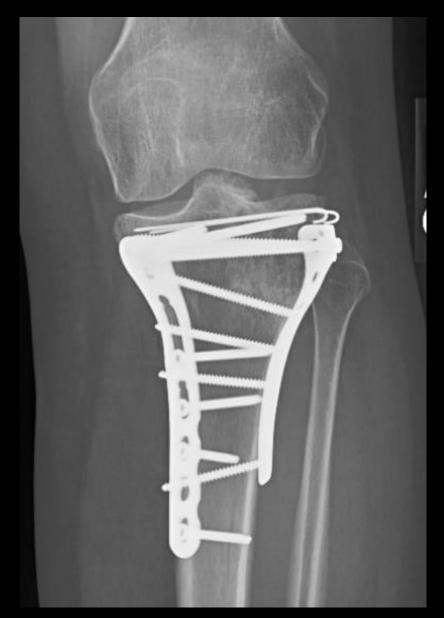

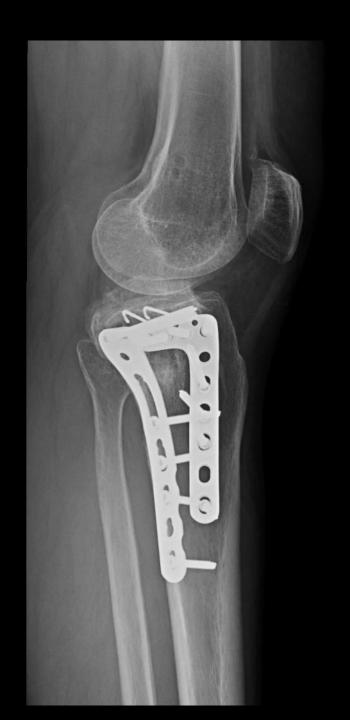

Thank you!

- Credit:
 - Saam Morshed
 - Matt Herring
 - Musa Zaid
 - Zac Lim